

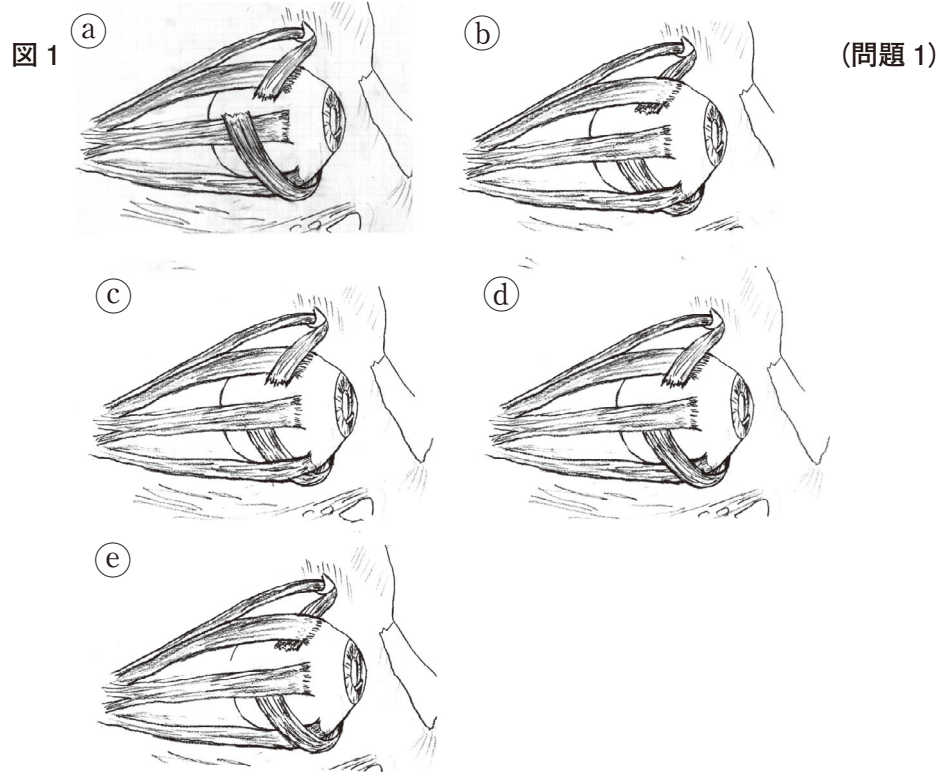
図 3A



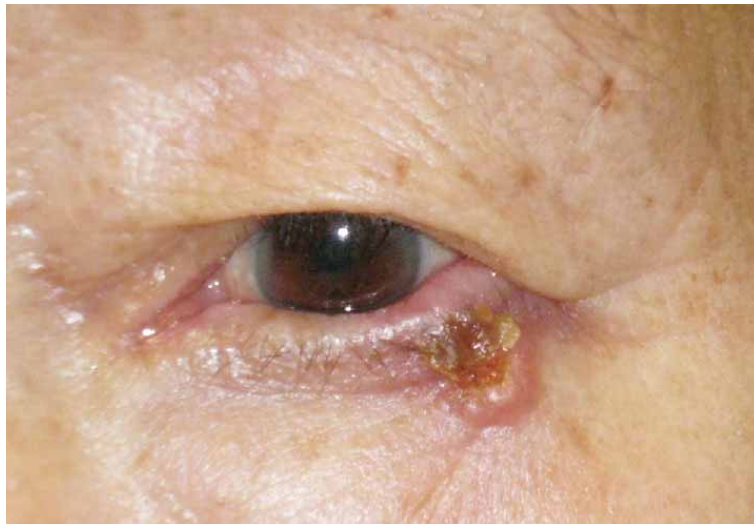

(問題 3)

図 3B
(H-E 染色)

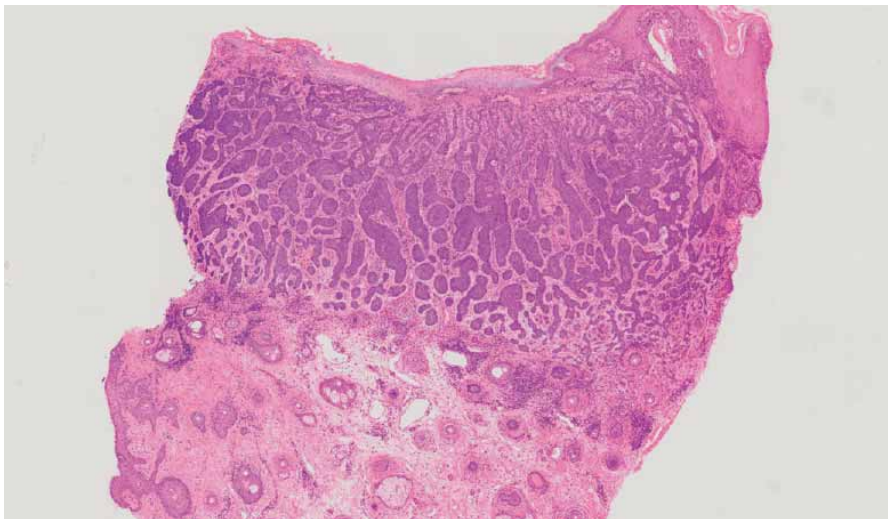

(問題 3)

図 3C
(H-E 染色)

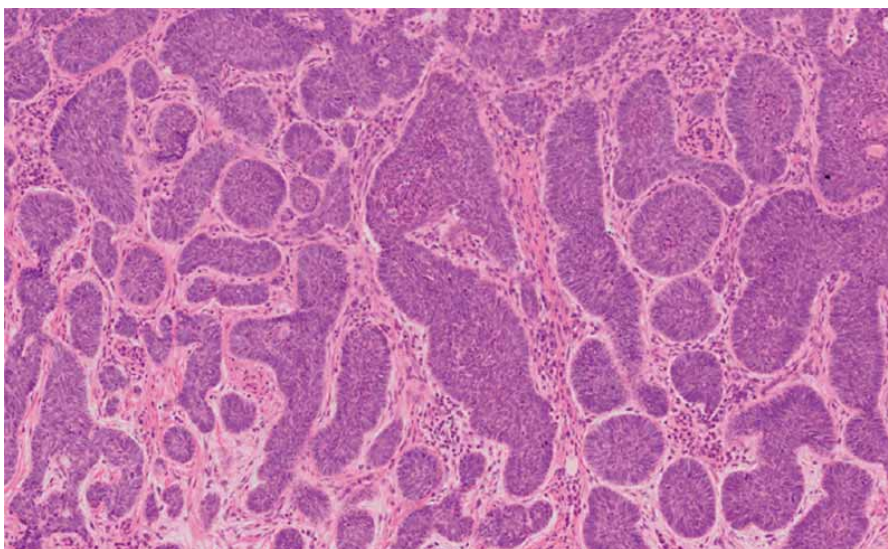

(問題 3)

図 4A



(問題 4)

図 4B



(問題 4)

図 5A



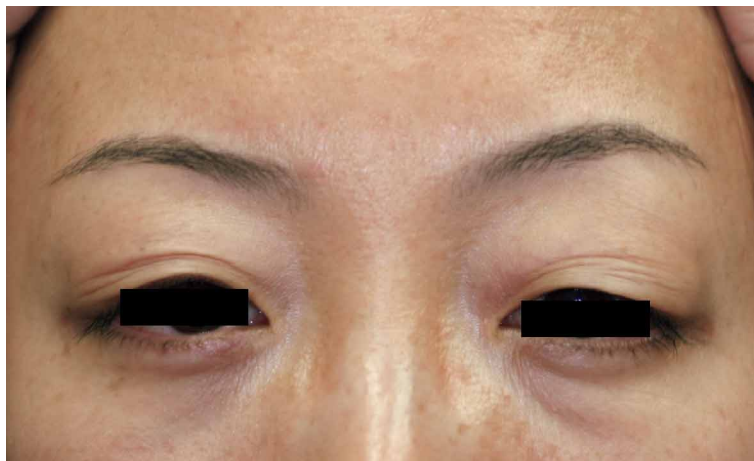

(問題 5)

図 5B



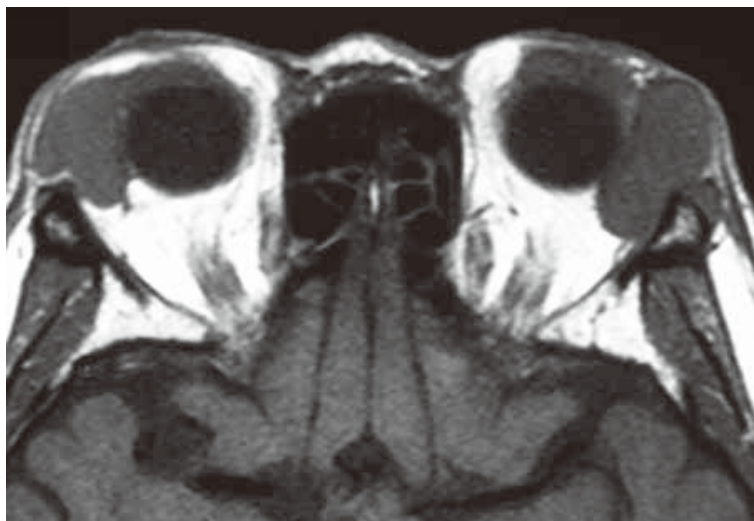

(問題 5)

図 6



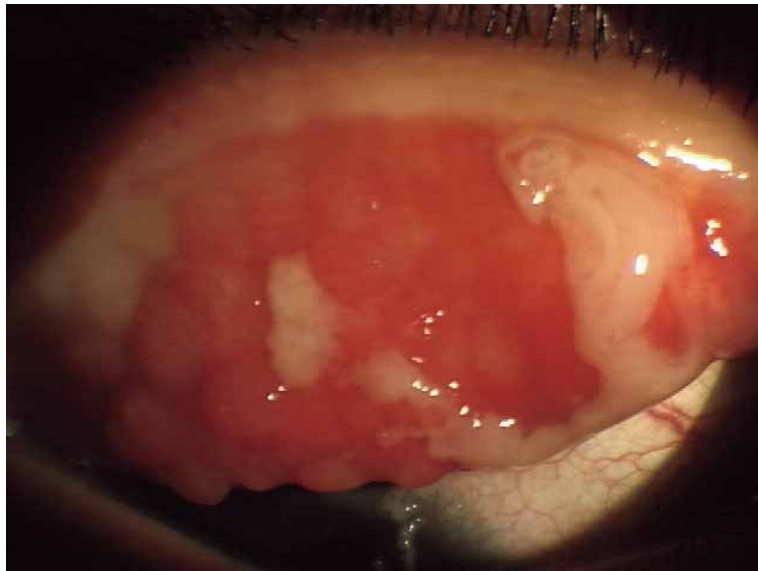

(問題 6)

図 7



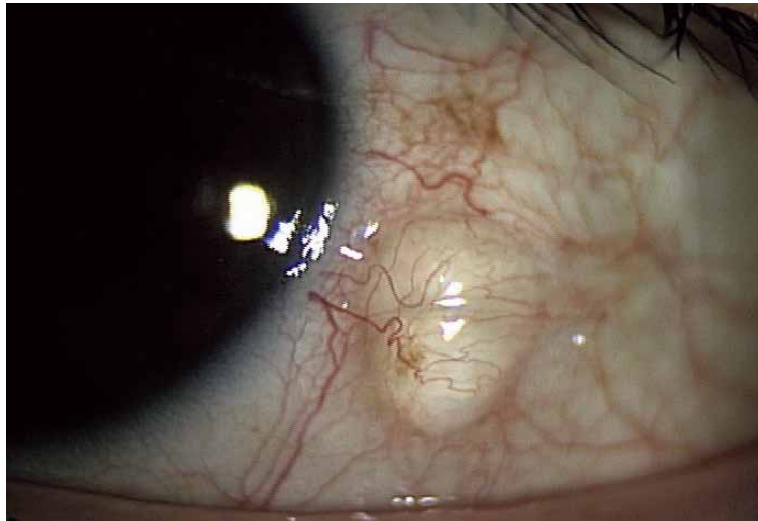

(問題 7)

図 8



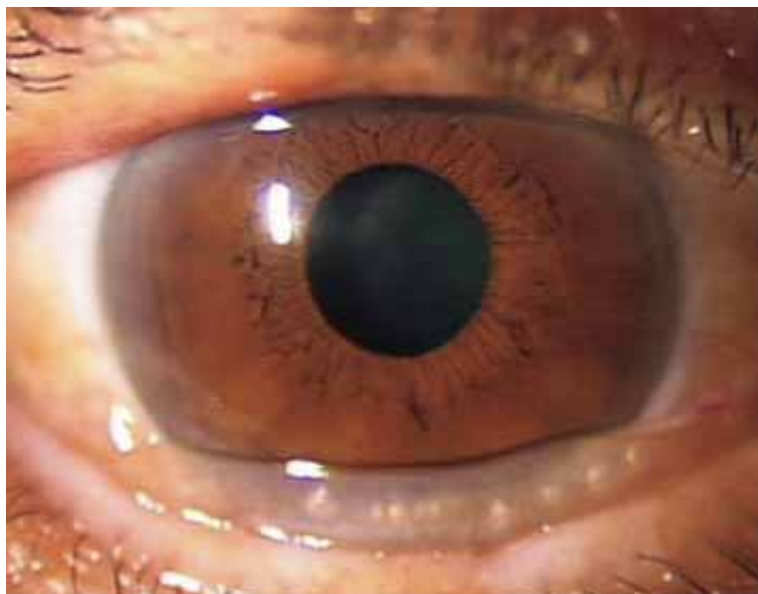

(問題 8)

図 9A



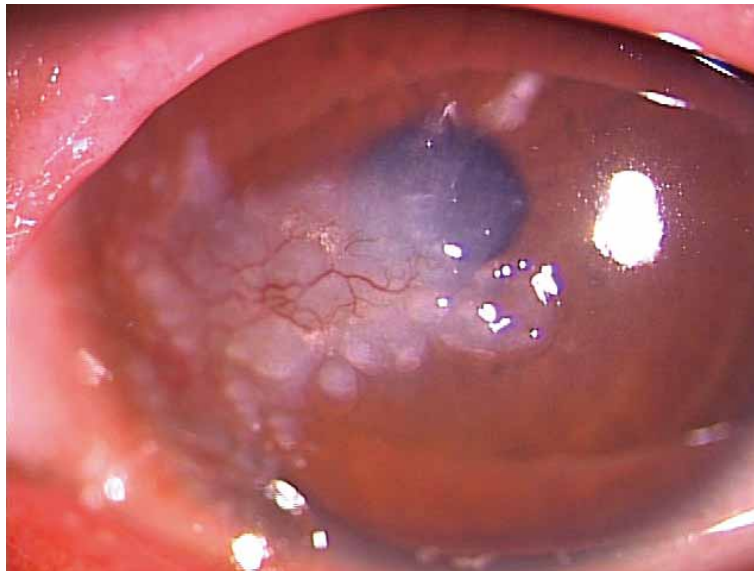

(問題 9)

図 9B
(H-E 染色)



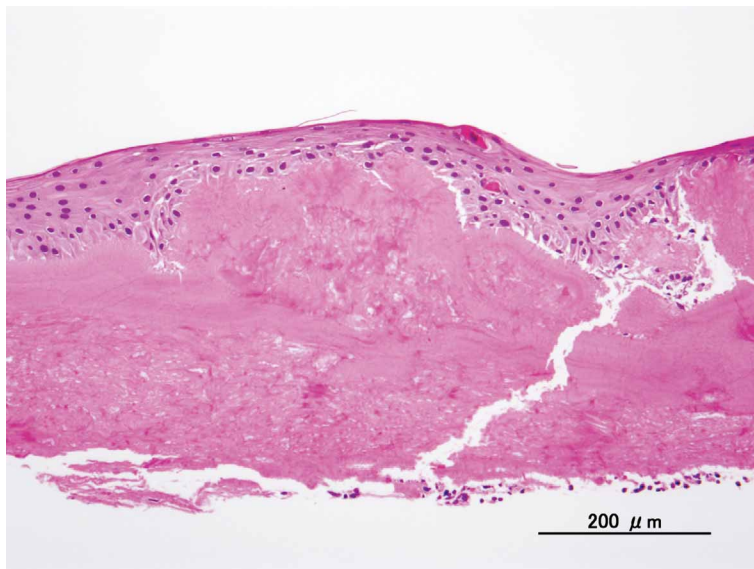

(問題 9)

図 10A



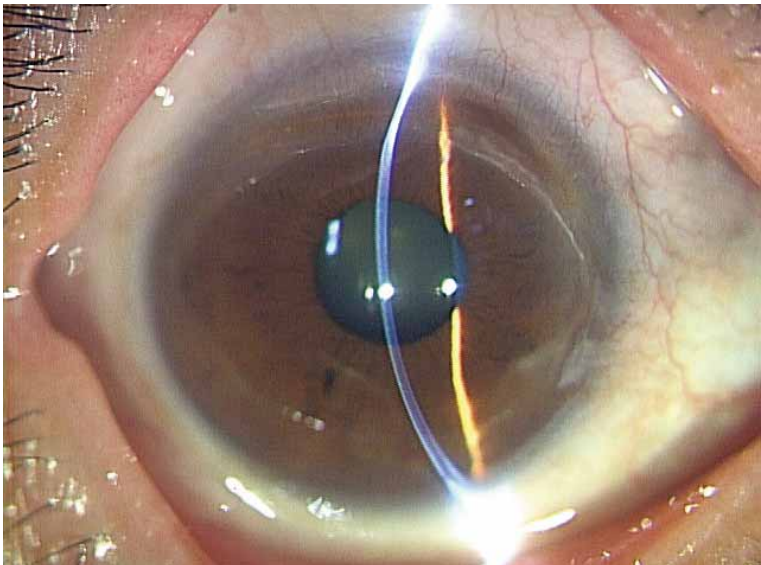

(問題 10)

図 10B



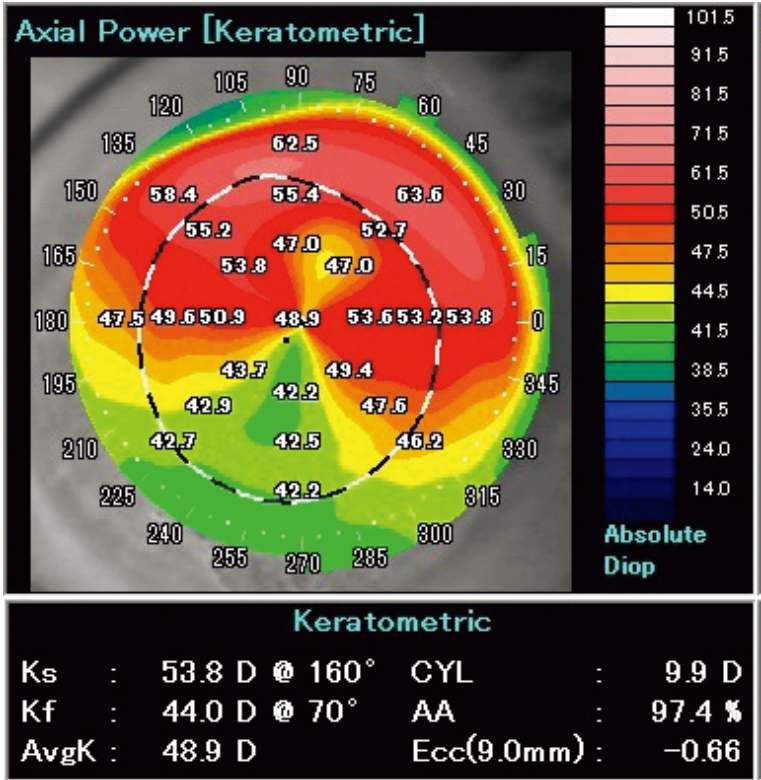

(問題 10)

図 11A
(H-E 染色)
角膜中央部



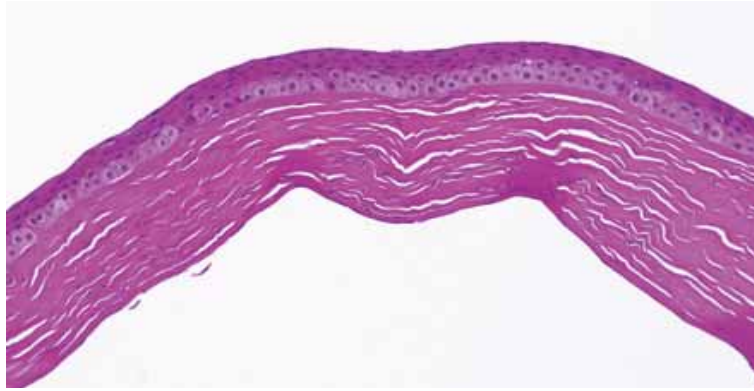

(問題 11)

図 11B
(PAS 染色)
角膜表層拡大



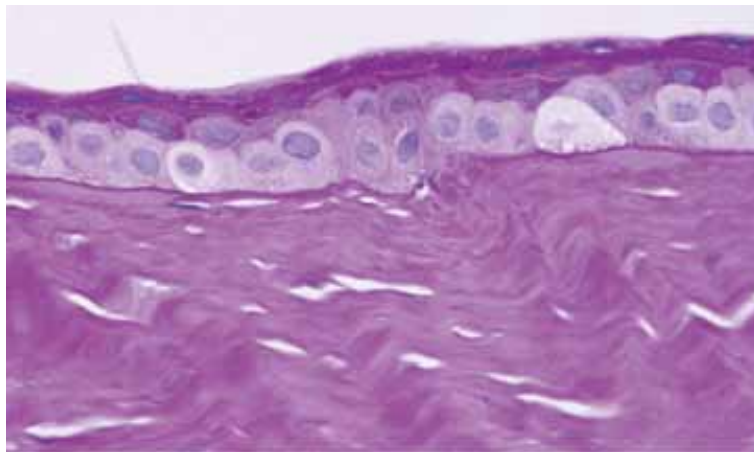

(問題 11)

図 11C
(ベルリンブルー染色)
角膜周辺部



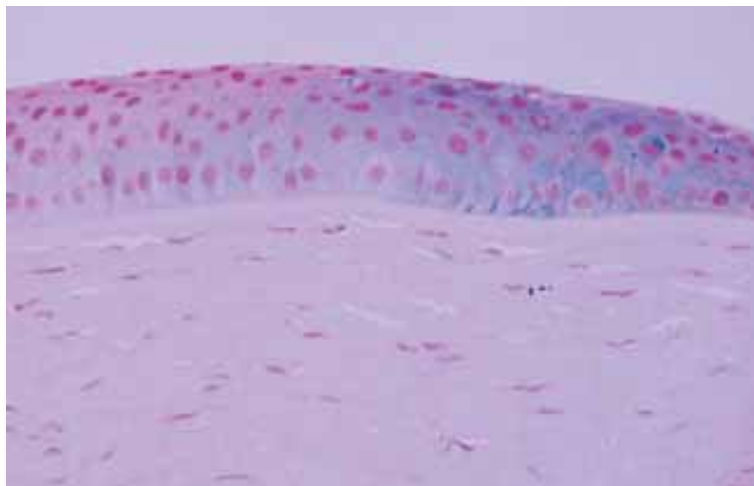

(問題 11)

図 12



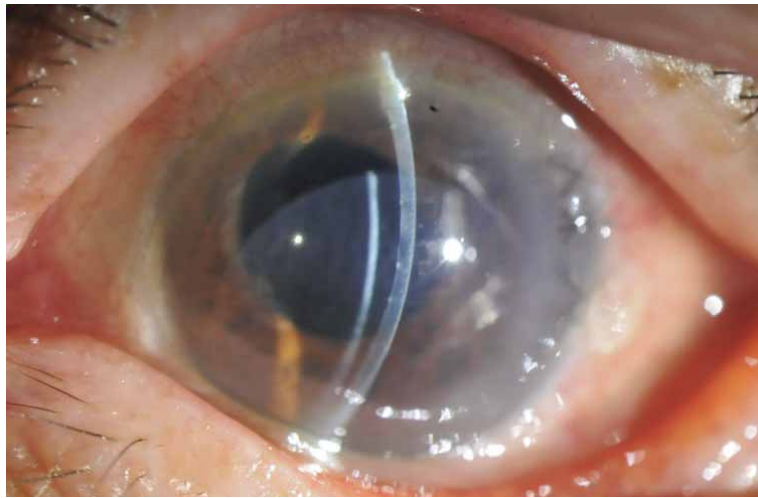

(問題 12)

図 13A



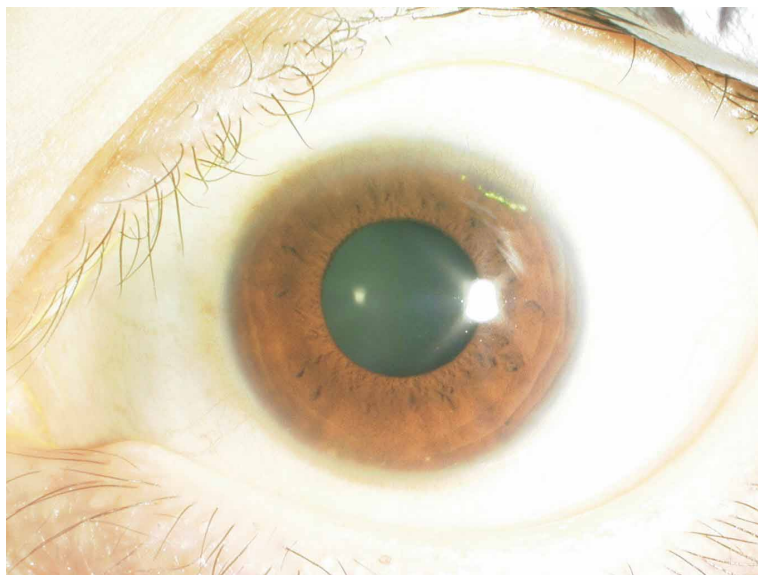

(問題 13)

図 13B



(問題 13)

図 14A



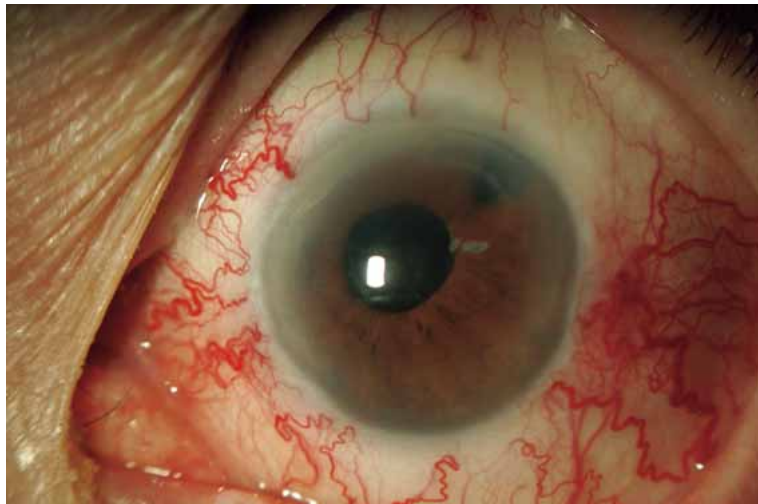

(問題 14)

図 14B



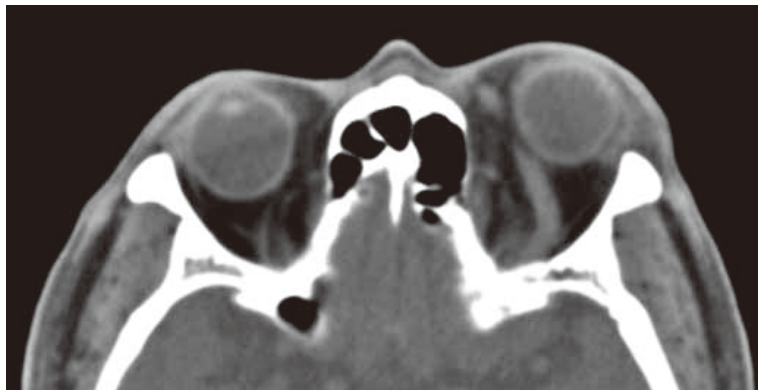

(問題 14)

図 15A



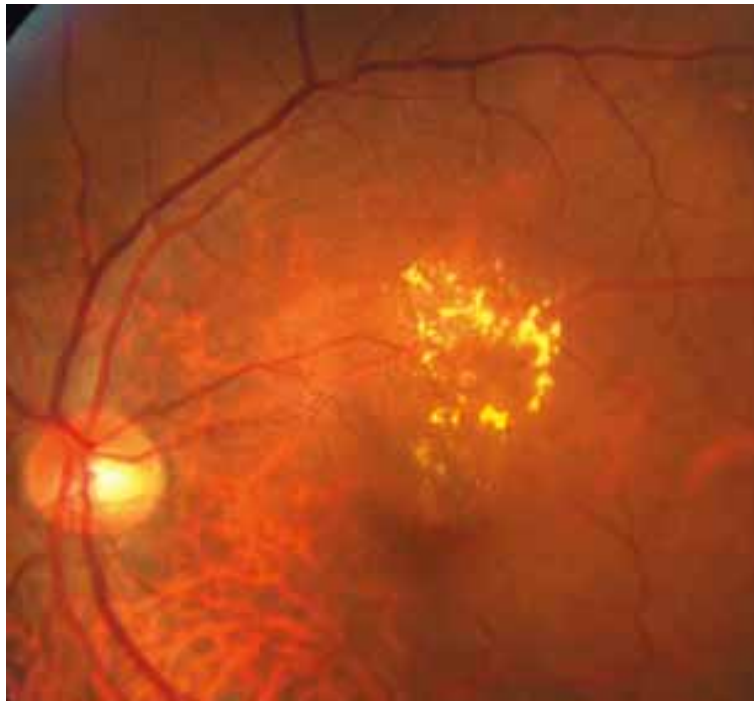

(問題 15)

図 15B

(問題 15)



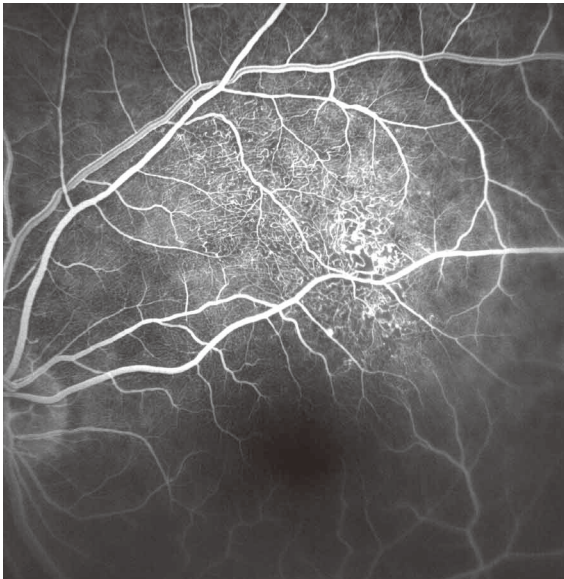

図 15C

(問題 15)



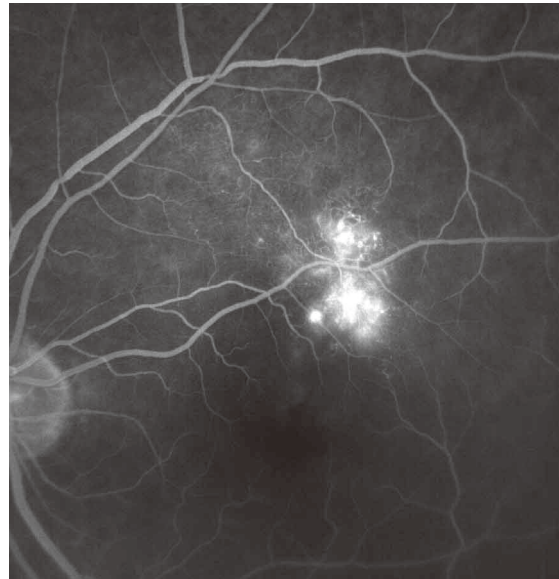

図 15D

(問題 15)

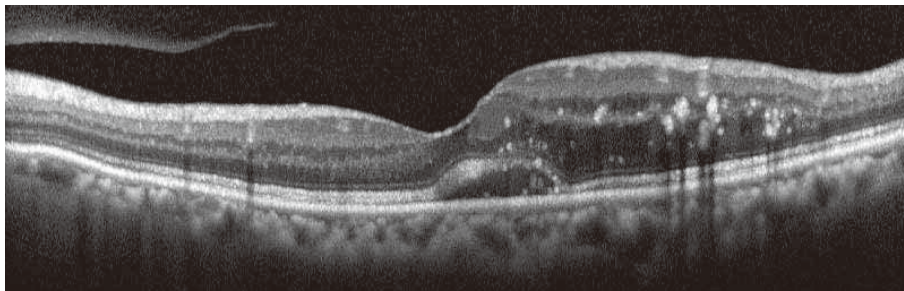

図 16A

(問題 16)

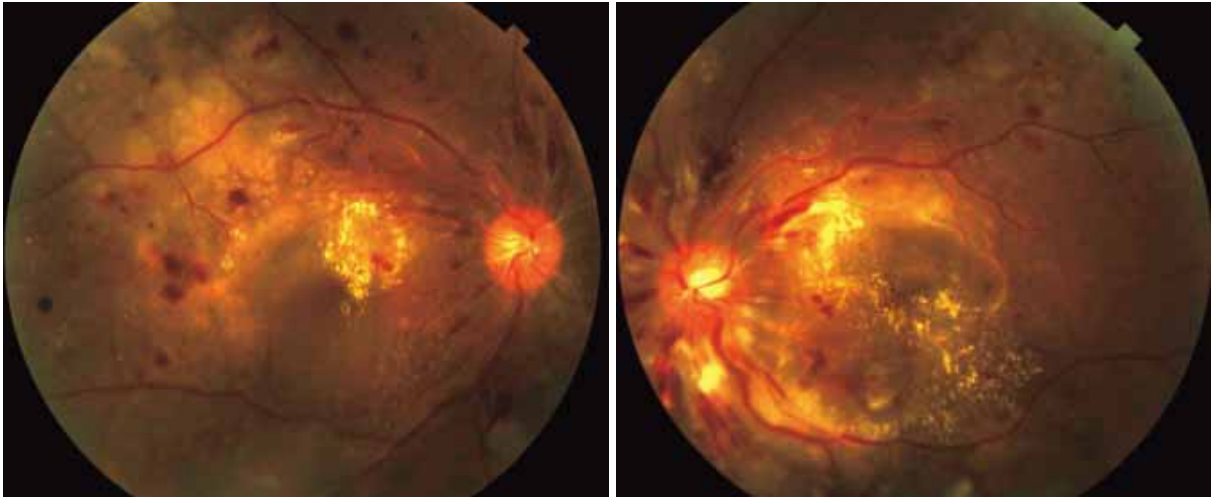

図 16B

(問題 16)

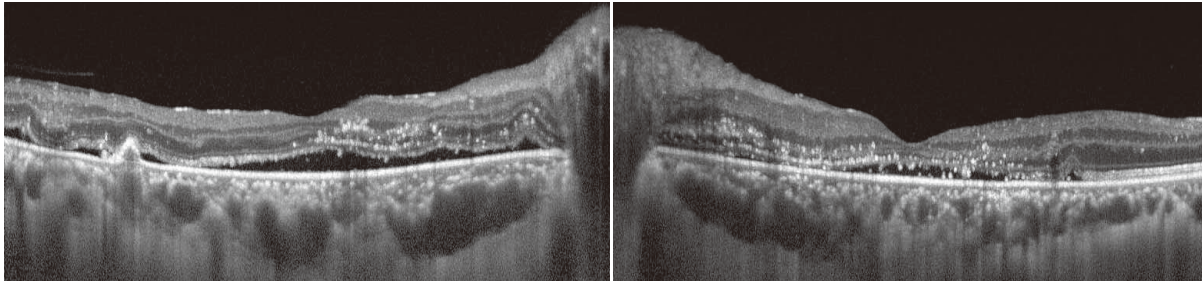

図 17A



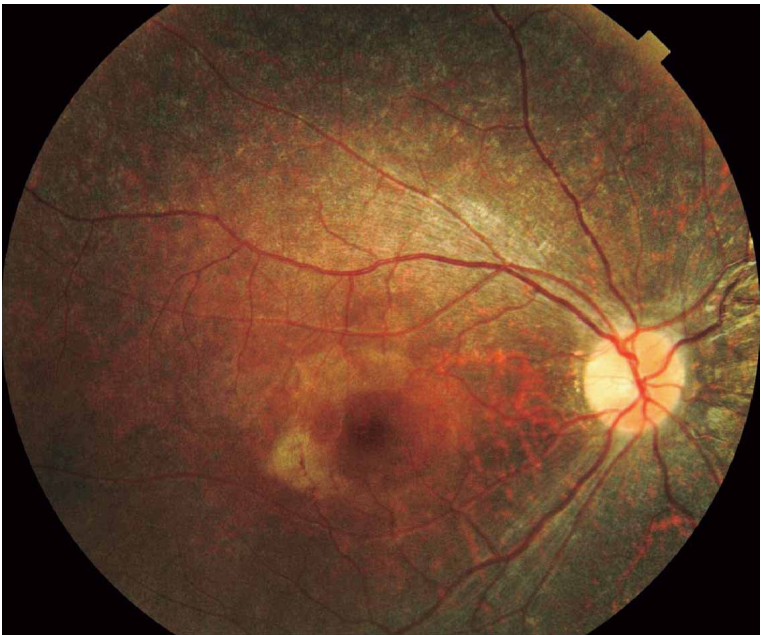

(問題 17)

図 17B



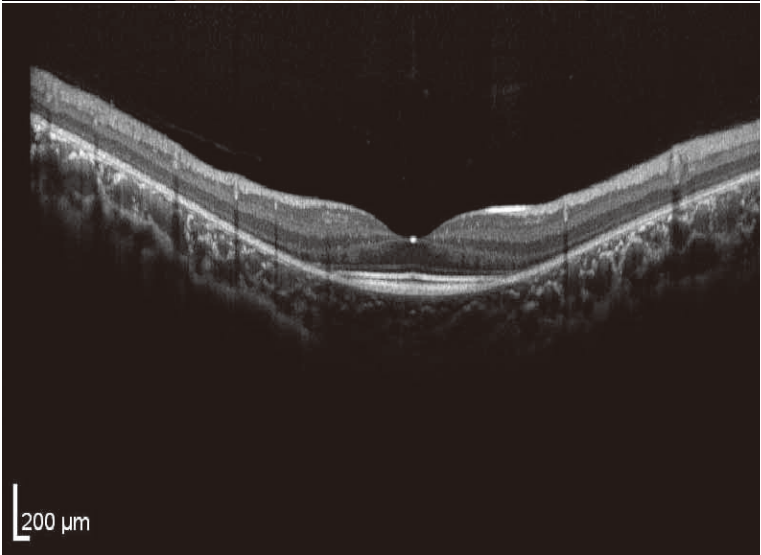

(問題 17)

図 18A



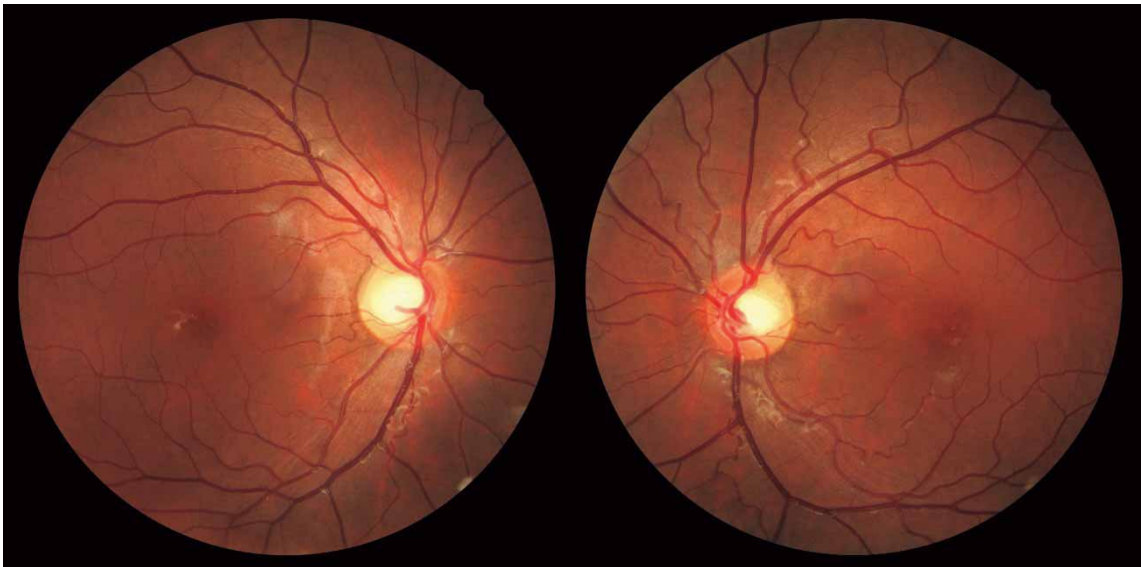

(問題 18)

図 18B



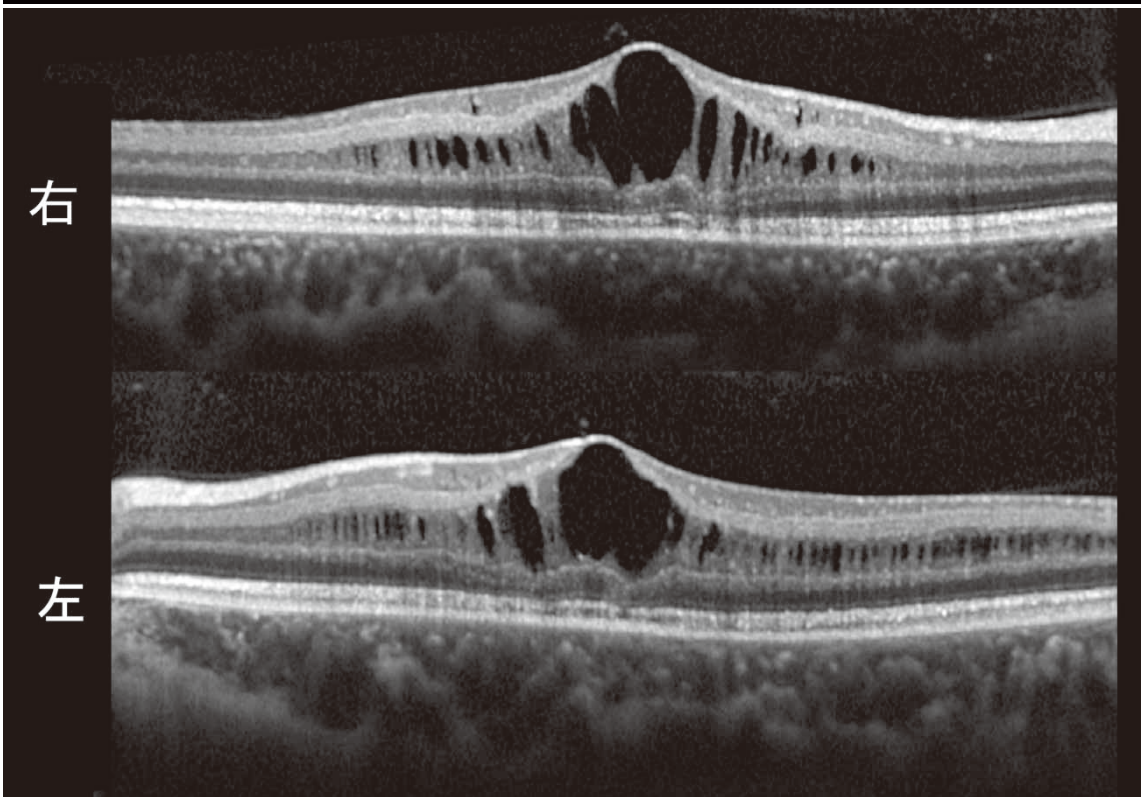

(問題 18)

図 19A



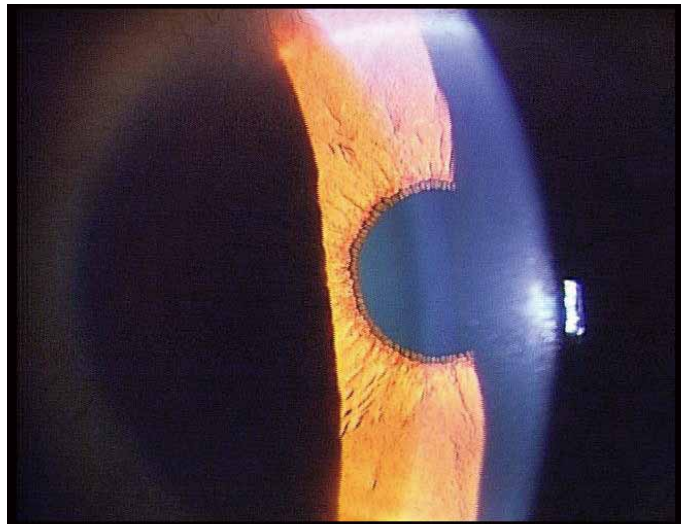

(問題 19)

図 19B



(問題 19)

図 19C



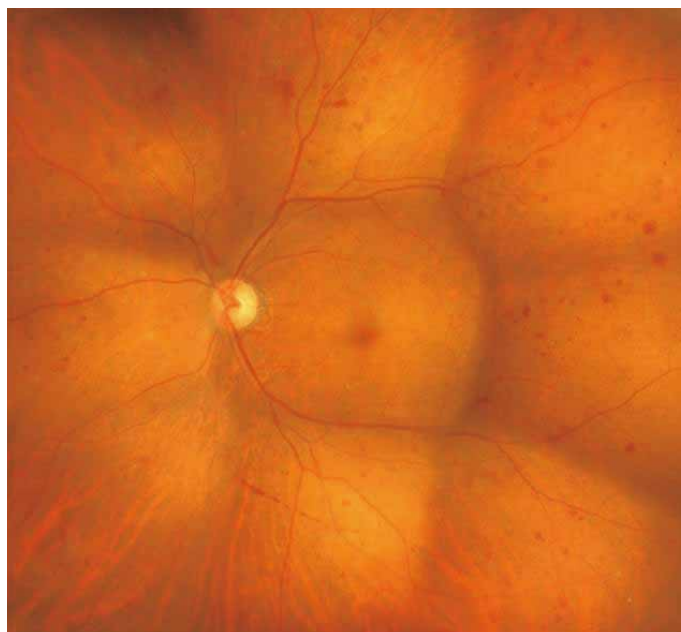

(問題 19)

図 20



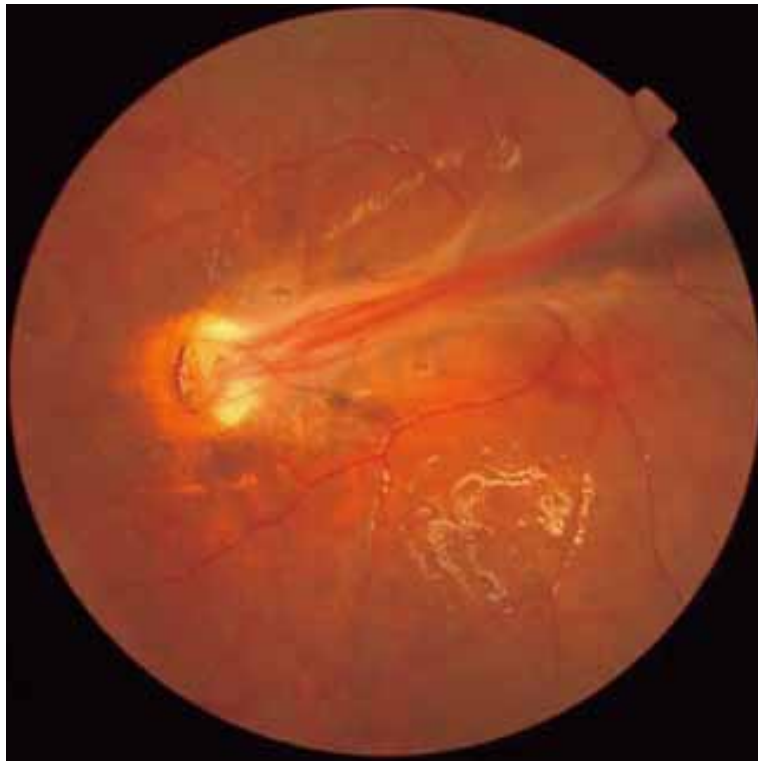

(問題 20)

図 21



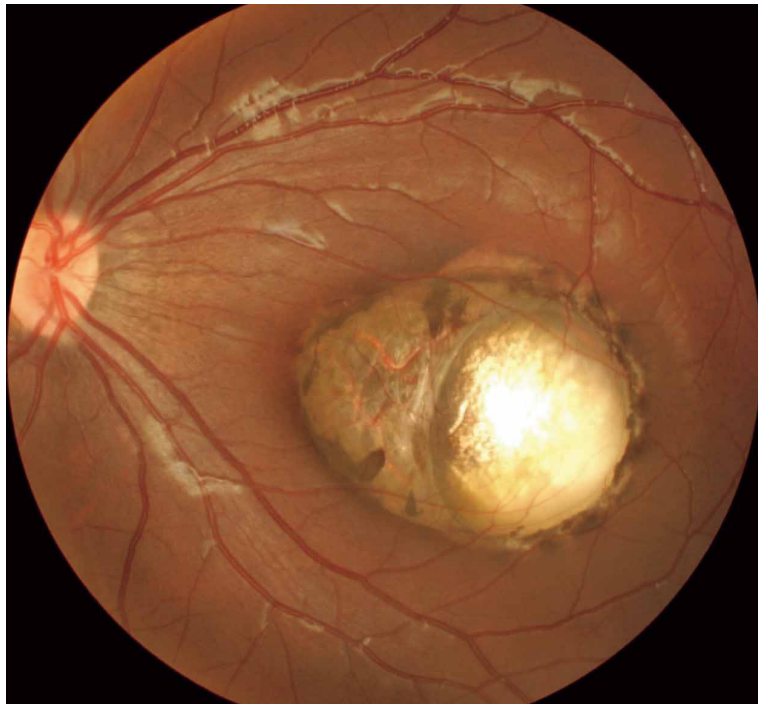

(問題 21)

図 22A
(H-E 染色)



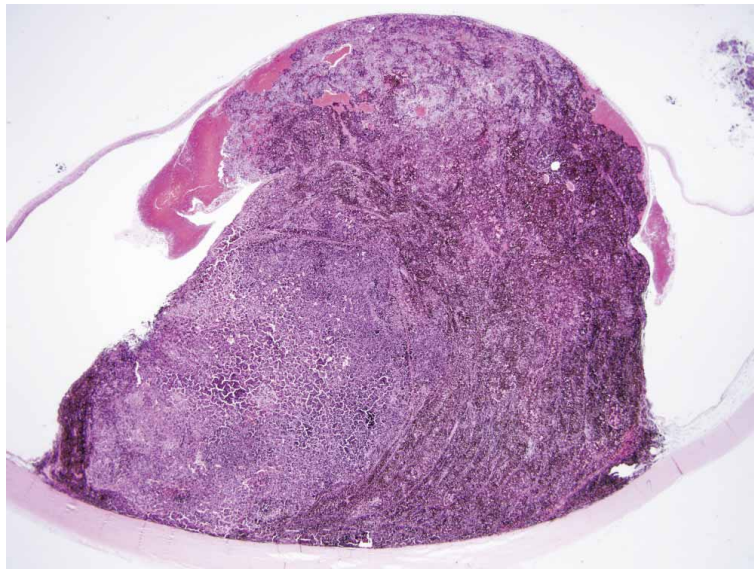

(問題 22)

図 22B
(H-E 染色)



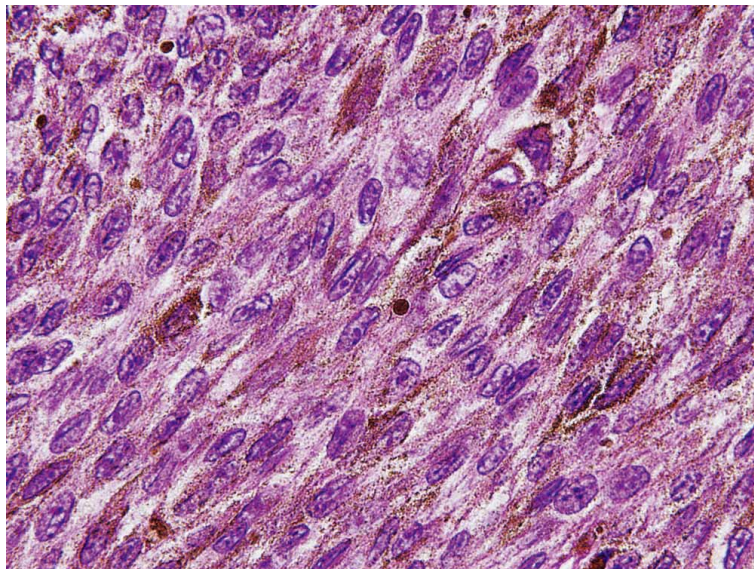

(問題 22)

図 23A



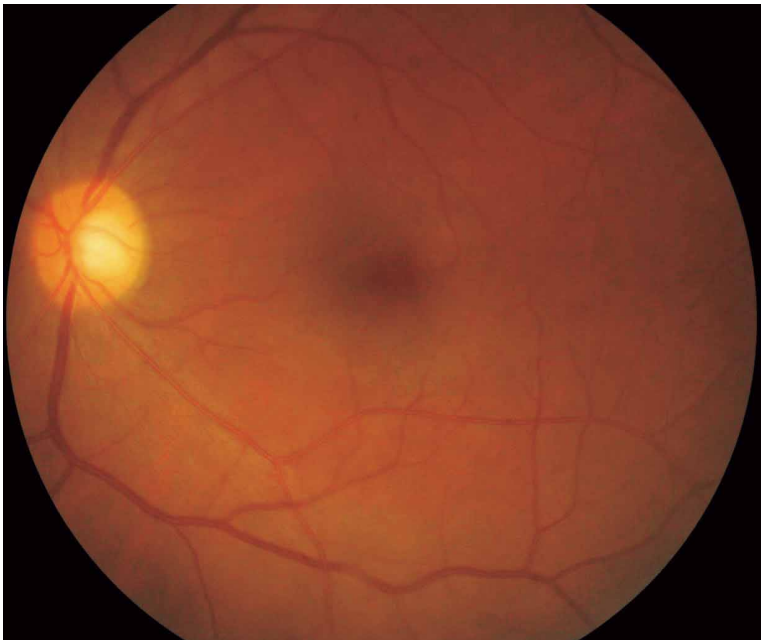

(問題 23)

図 23B



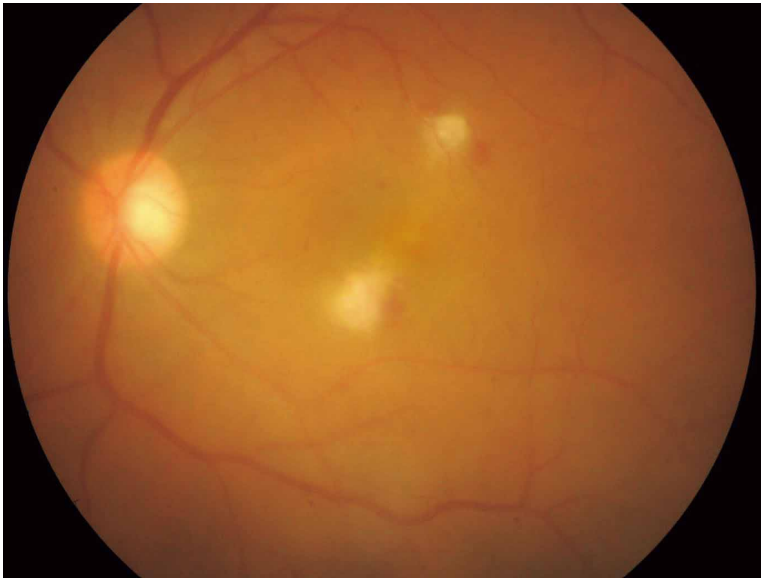

(問題 23)

図 24



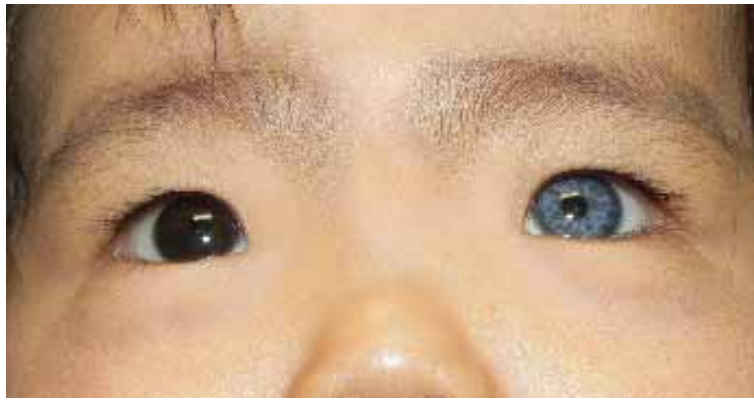

(問題 24)

図 25A

右眼



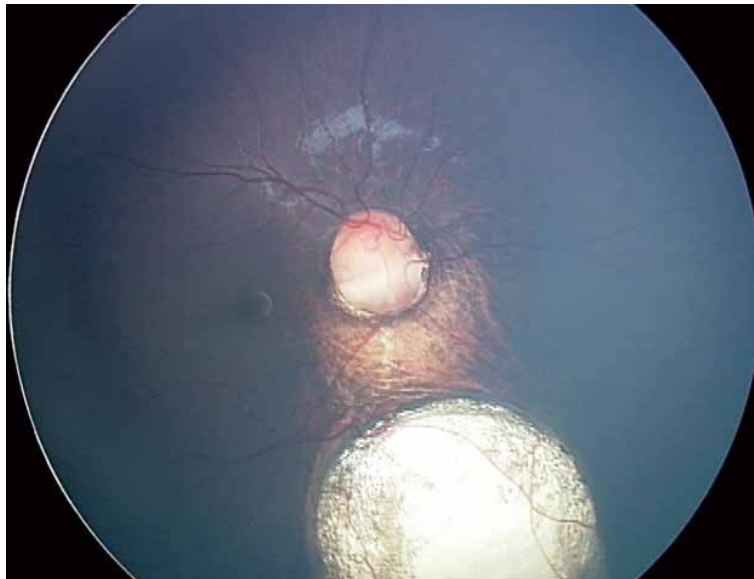

(問題 25)

図 25B

左眼



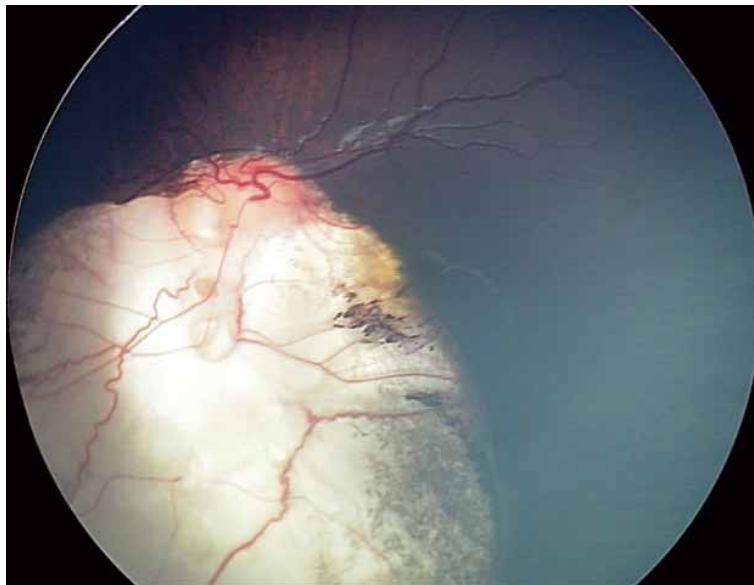

(問題 25)

図 26A



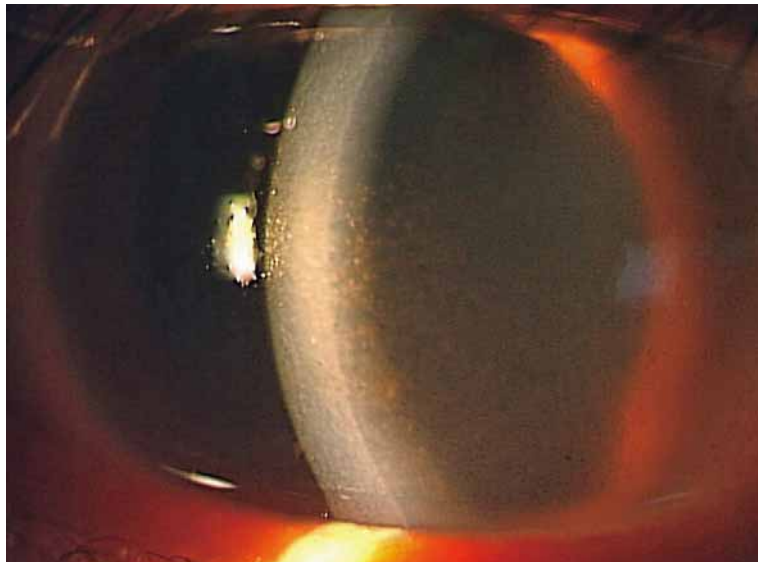

(問題 26)

図 26B



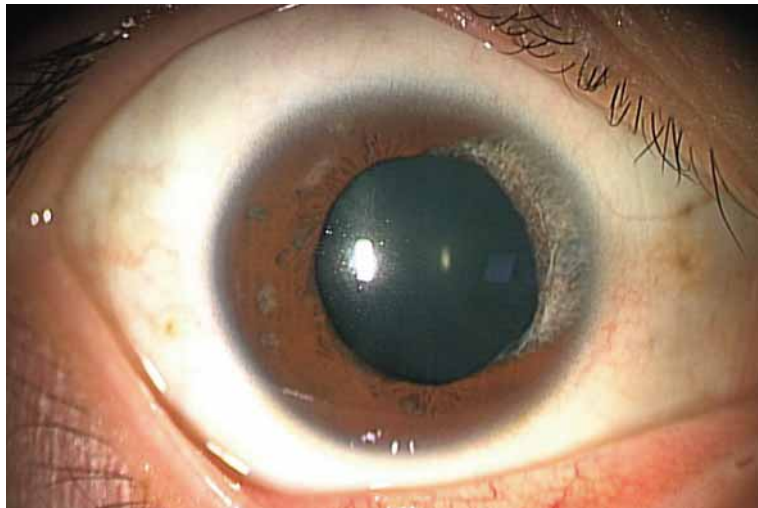

(問題 26)

図 27A



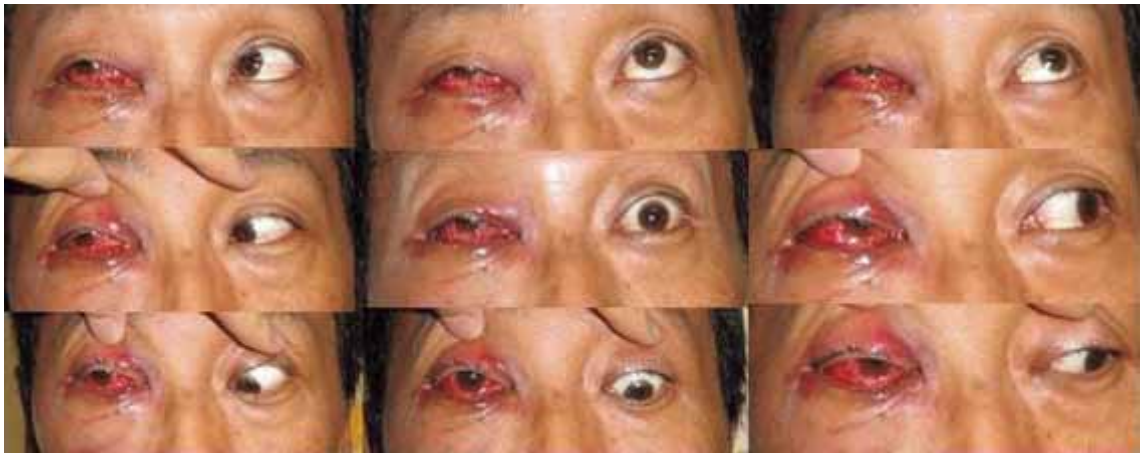

(問題 27)

図 27B



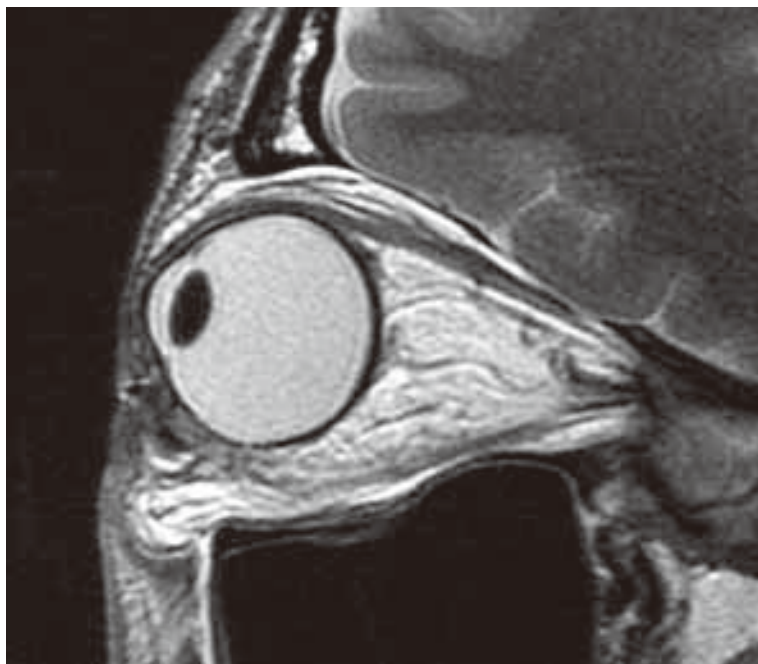

(問題 27)

図 28A



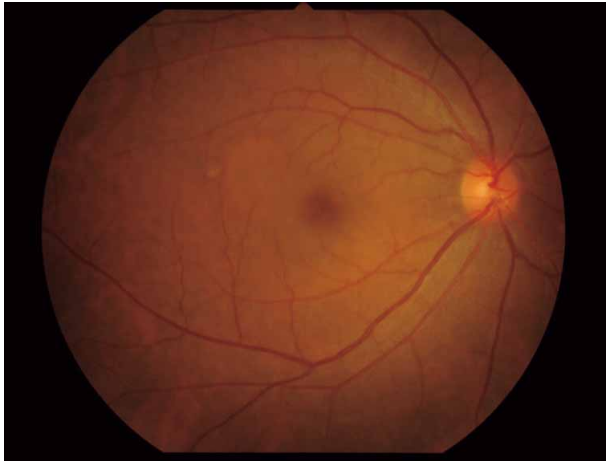

(問題 28)

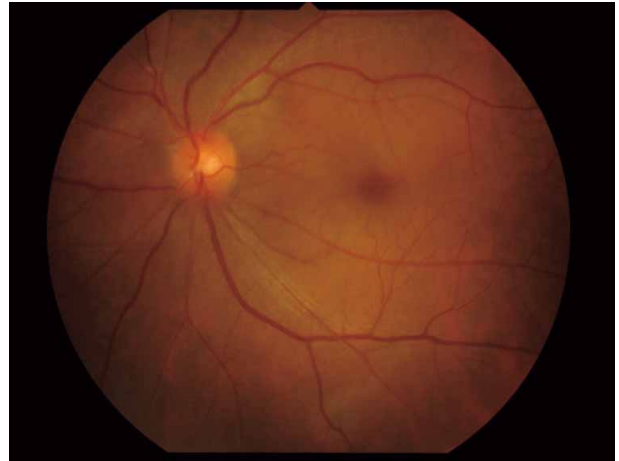

図 28B



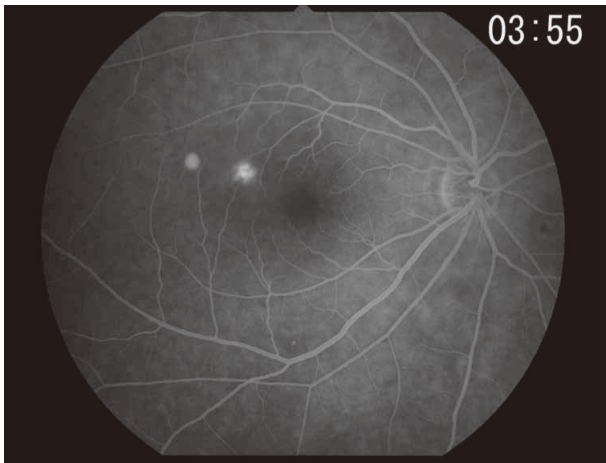

(問題 28)



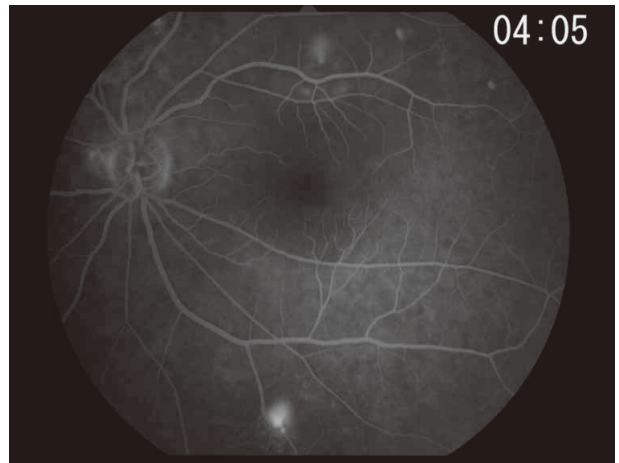

図 29



(問題 29)

図 30



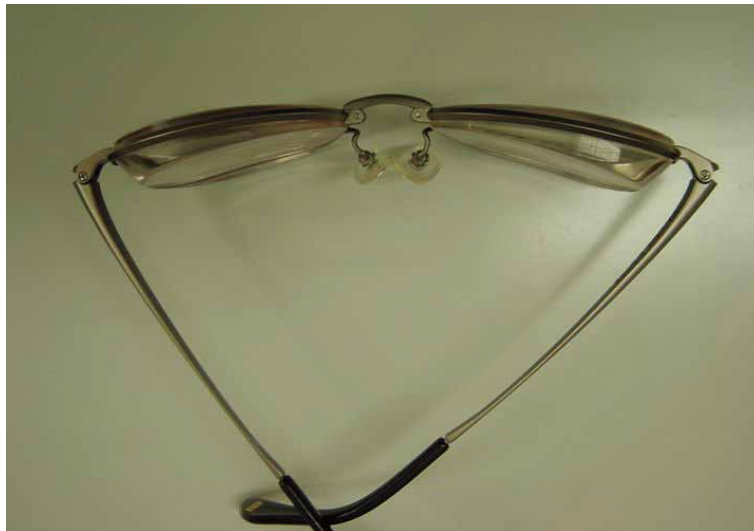

(問題 30)

図 31



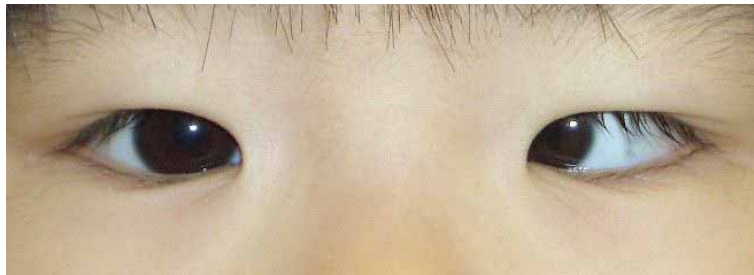

(問題 31)

図 32

(問題 32)

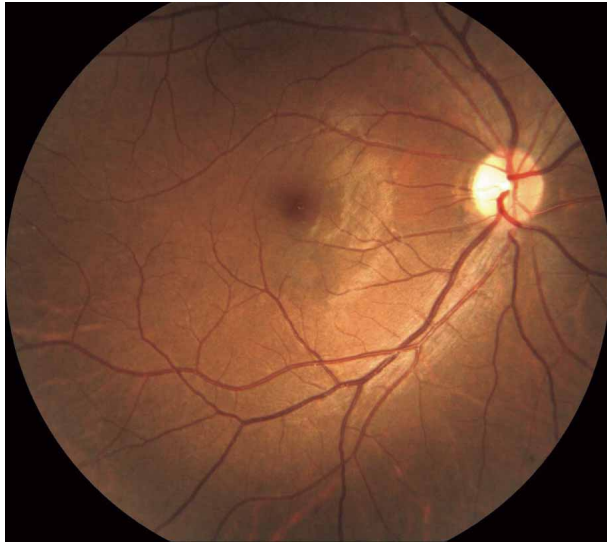

右眼



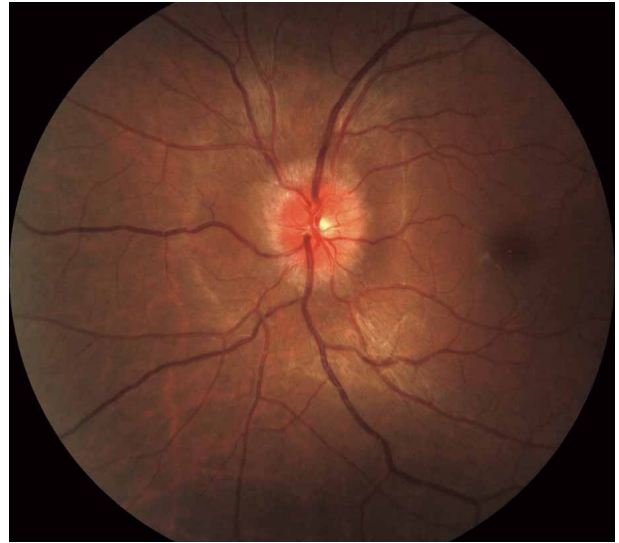

左眼

図 33A



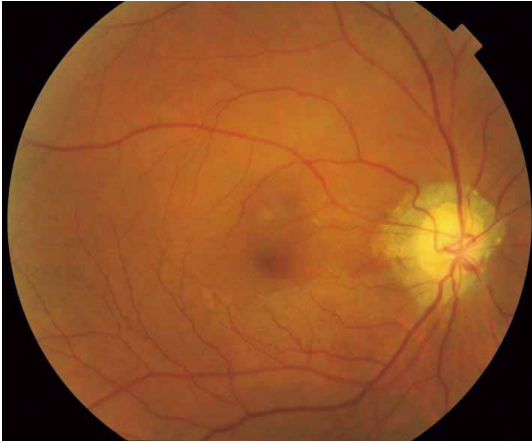

(問題 33)



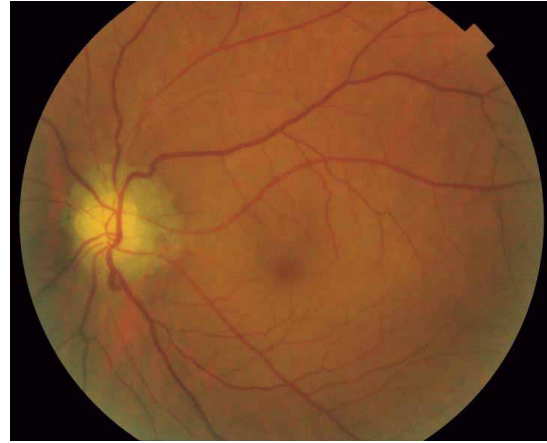

図 33B



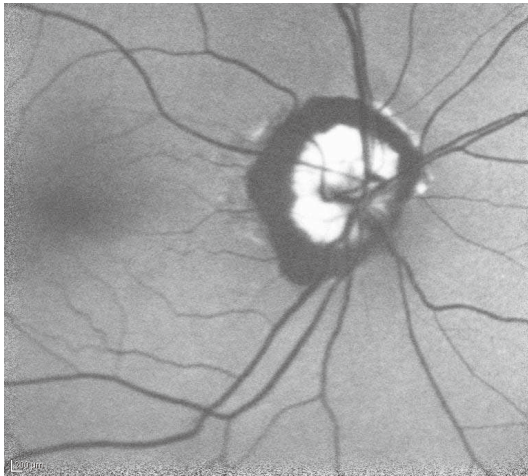

(問題 33)

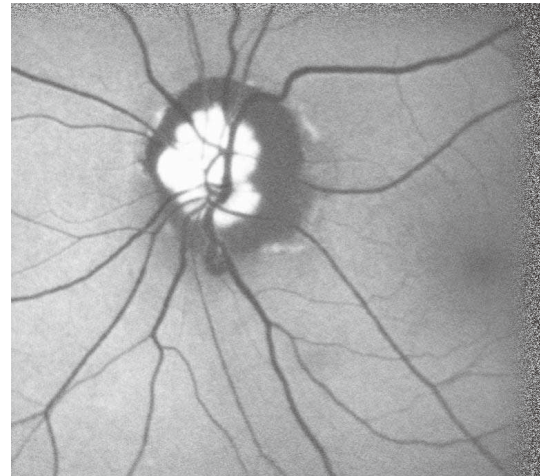

図 33C

(問題 33)

① a



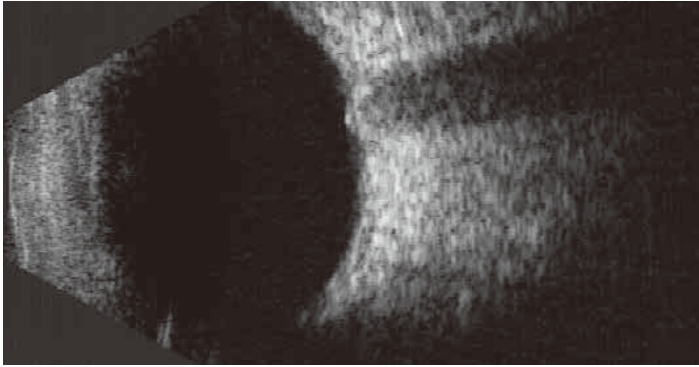

② b



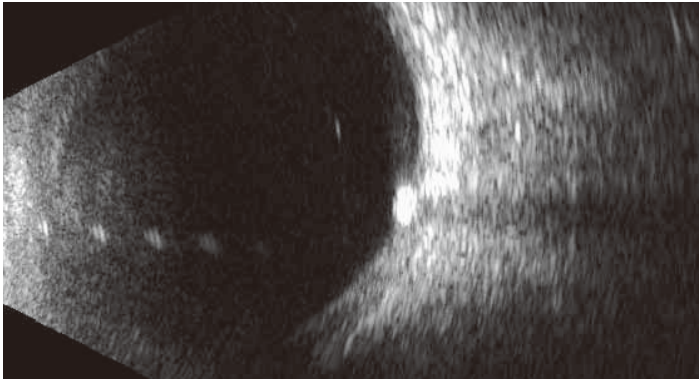

③ c



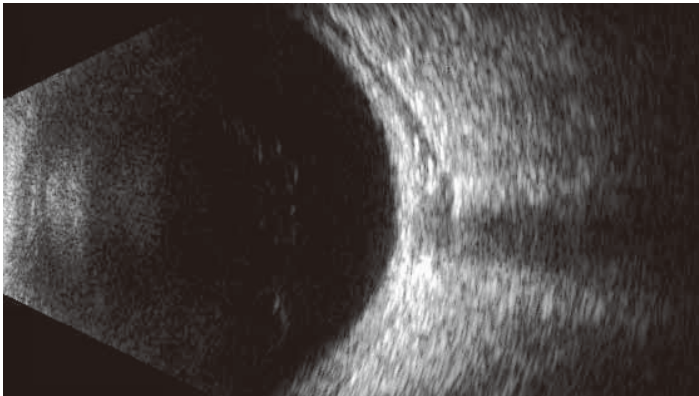

④ d



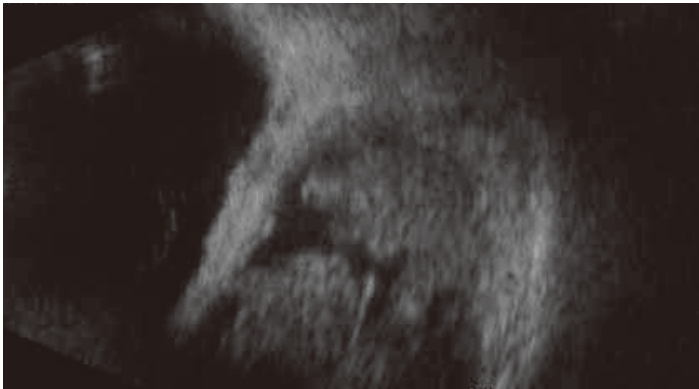

⑤ e

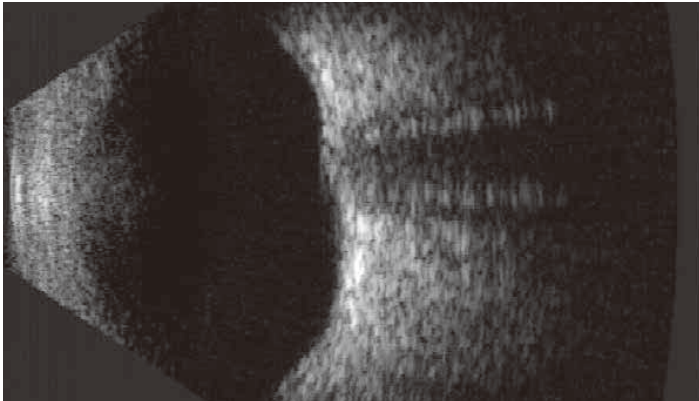

図 34A



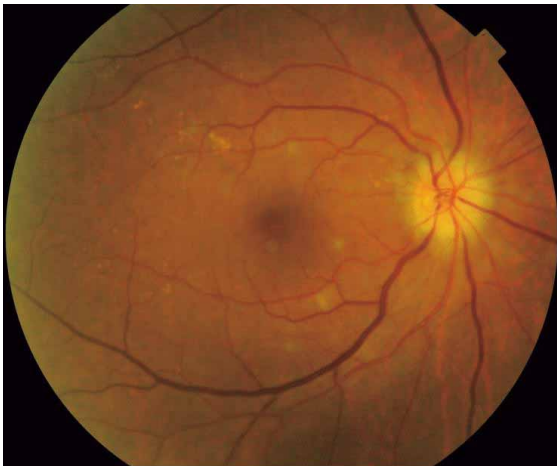

(問題 34)



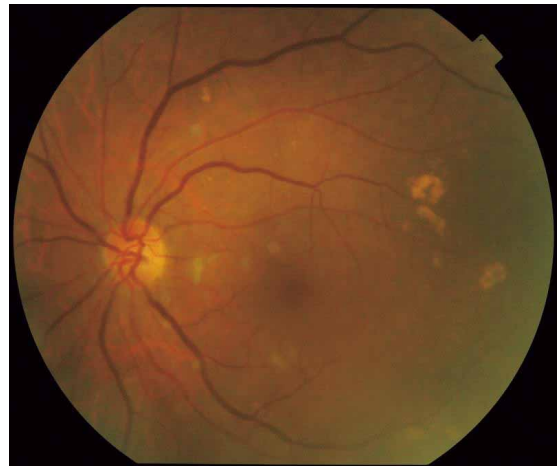

図 34B

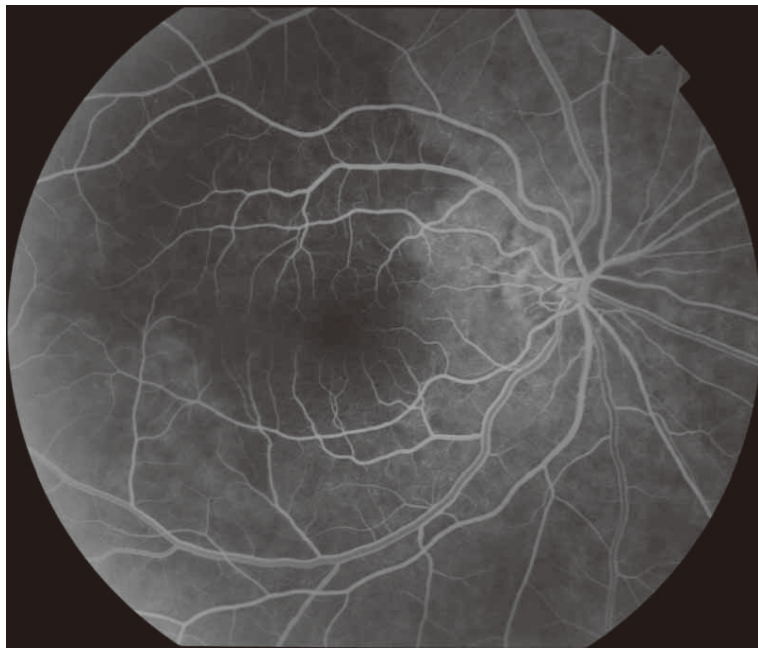

(問題 34)

図 34C
(H-E 染色)

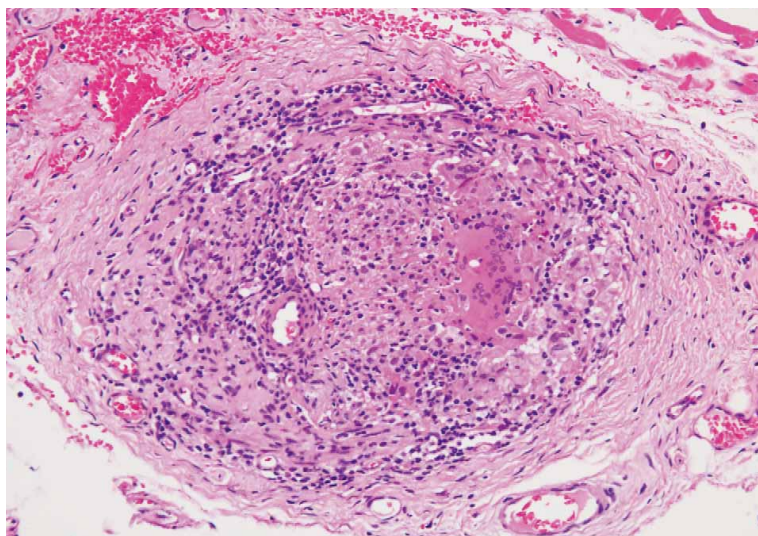

(問題 34)

図 35A



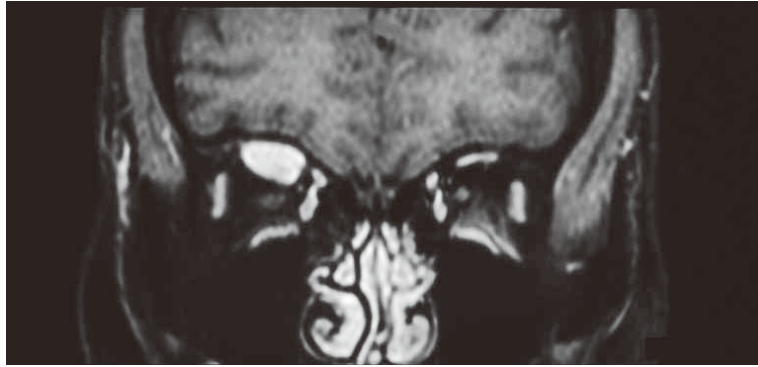

(問題 35)

図 35B



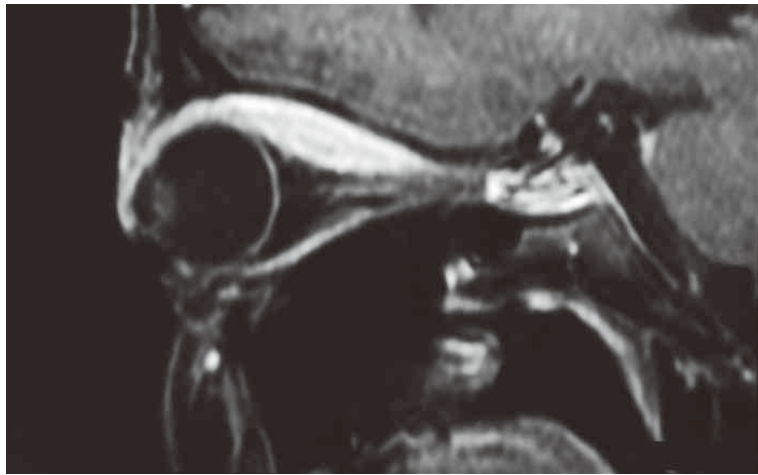

(問題 35)

図 36



(問題 36)



上方視



右方視



正面視



左方視

下方視

図 37

(問題 37)

a



b



c



d



e

図 38A



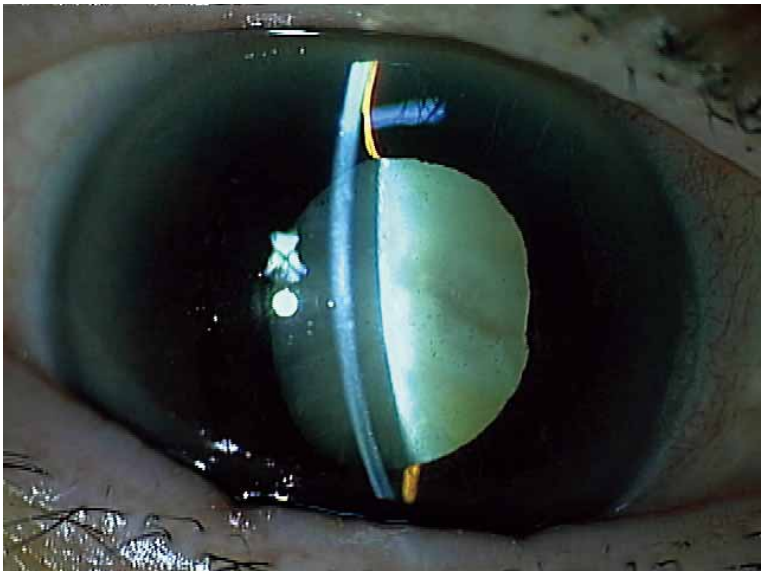

(問題 38)

図 38B



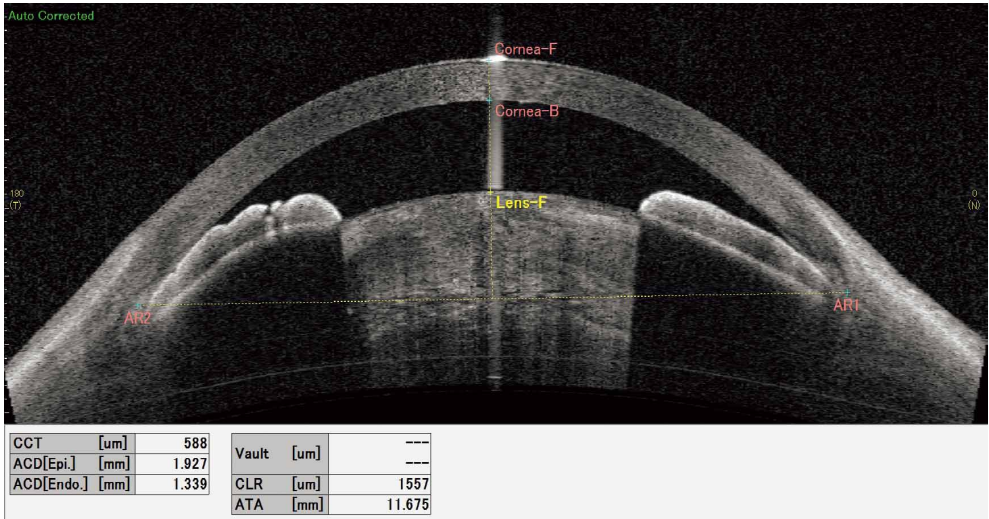

(問題 38)

図 39A



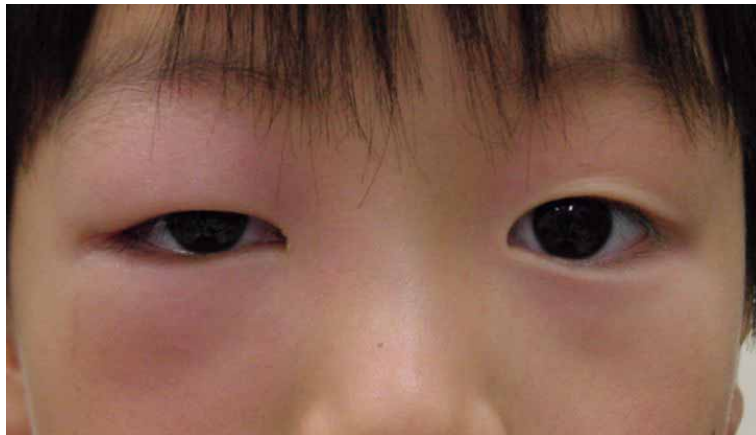

(問題 39)

図 39B



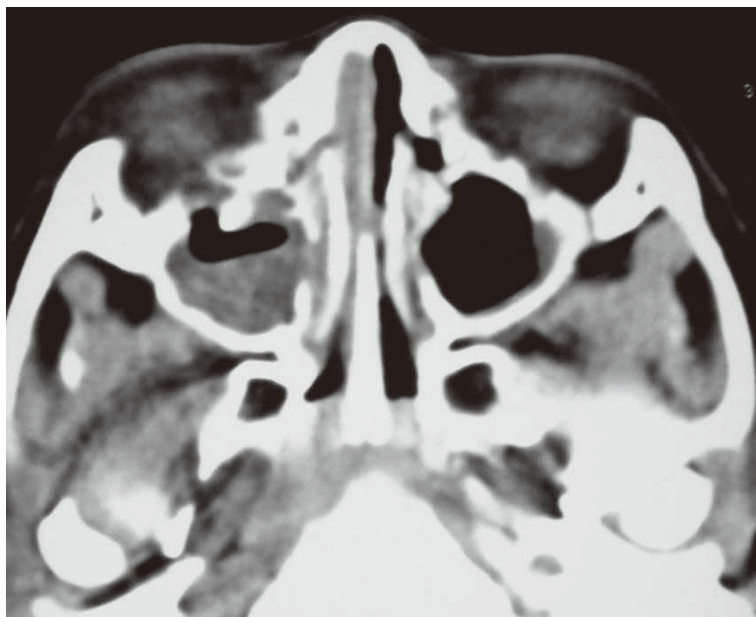

(問題 39)

図 39C



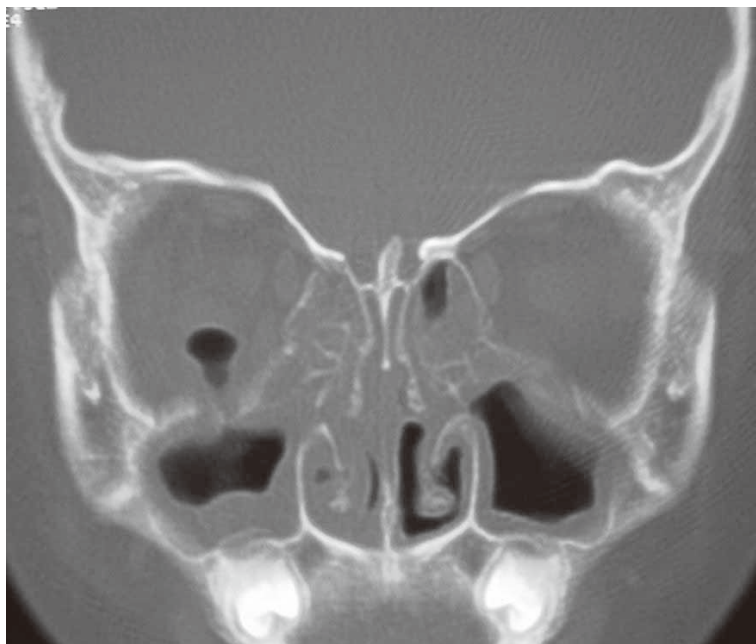

(問題 39)

図 40A



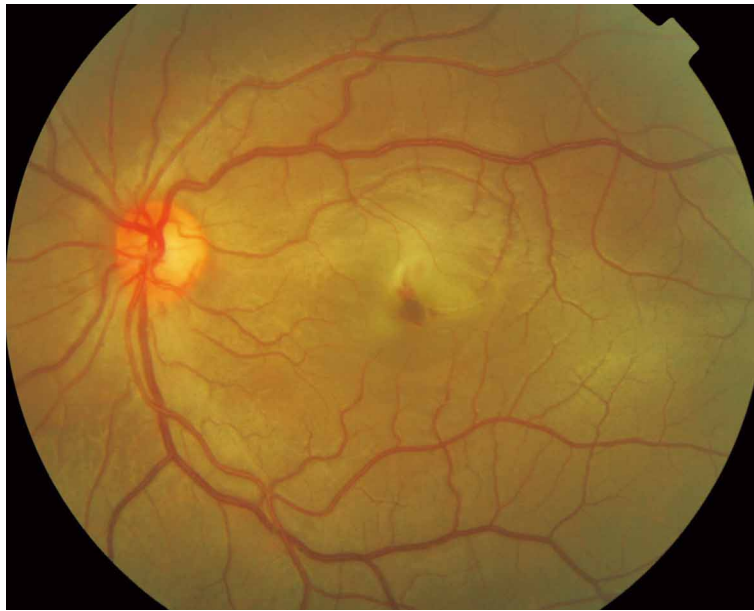

(問題 40)

図 40B



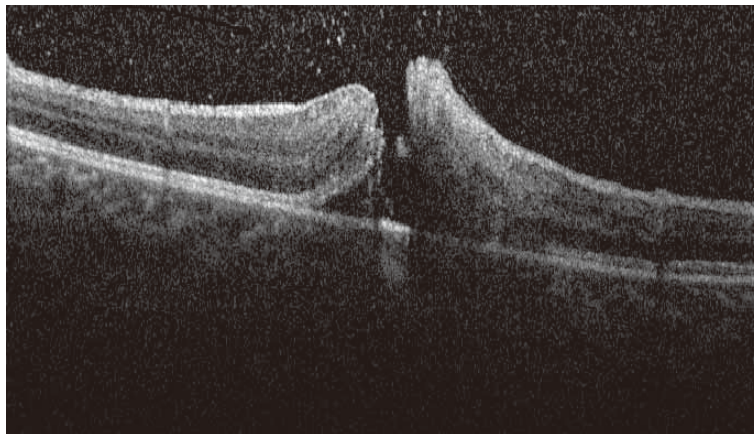

(問題 40)

図 41

(問題 41)

治療前

治療後

図 42A



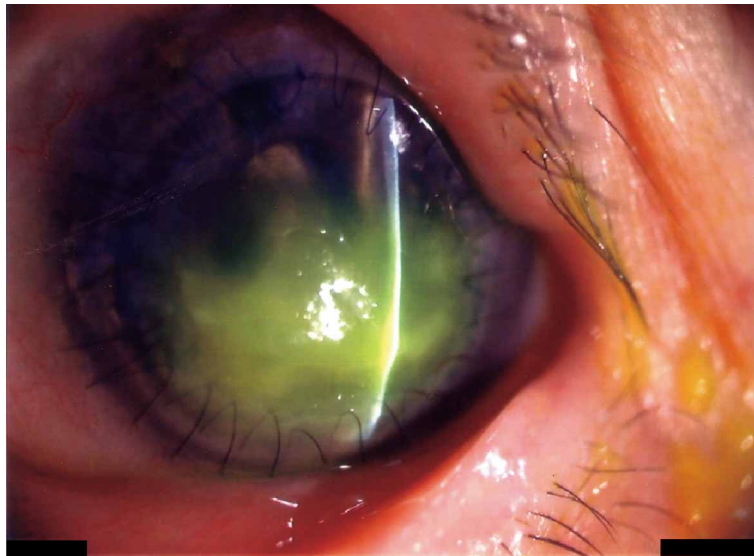

(問題 42)

図 42B
(H-E 染色)

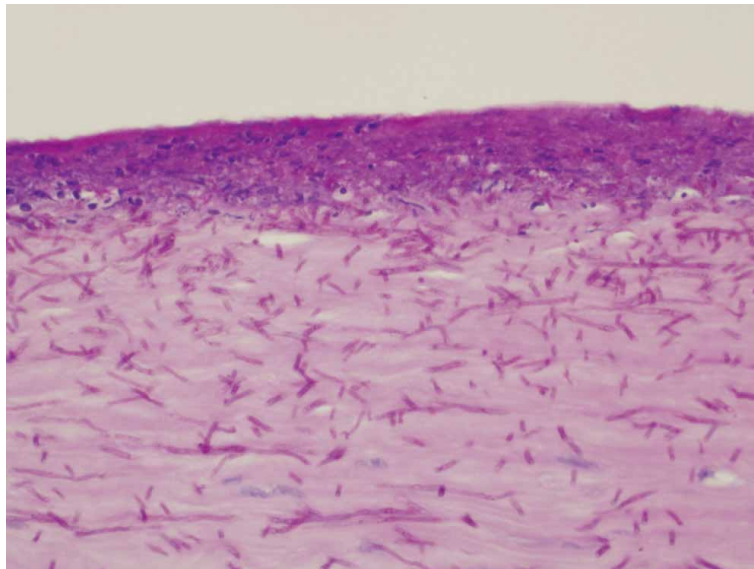

(問題 42)

図 43A

(問題 43)

治療前

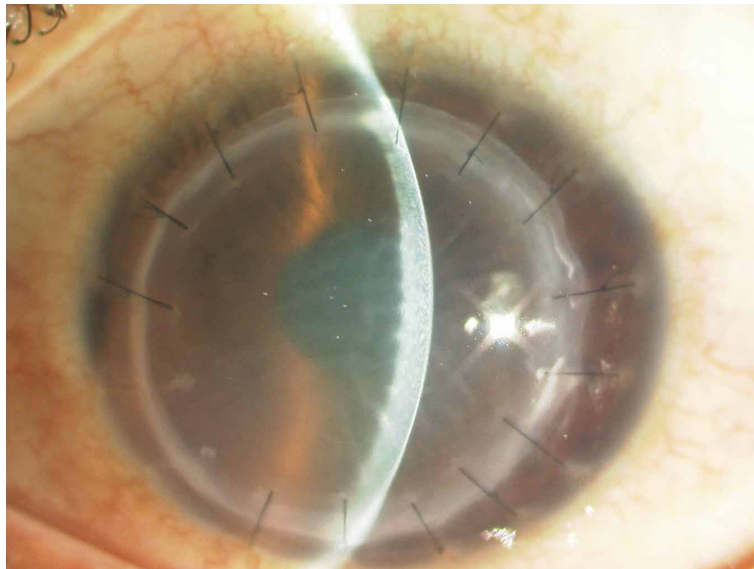

図 43B

(問題 43)

治療後

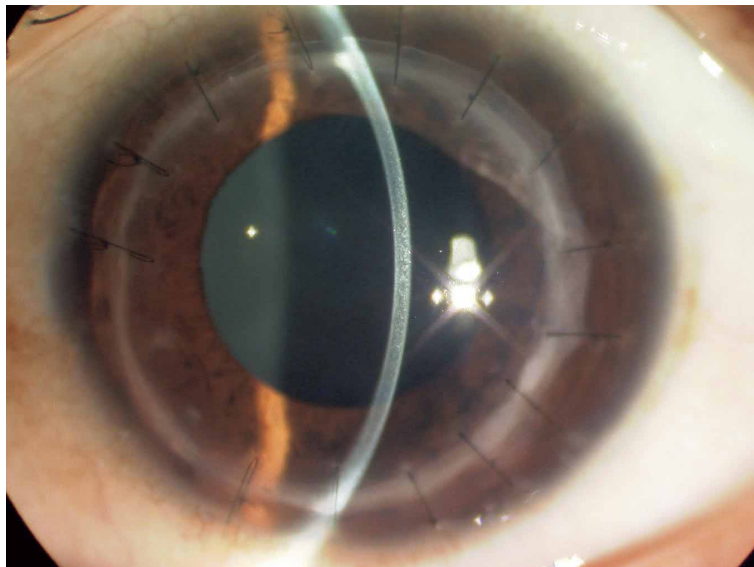

図 44

(問題 44)

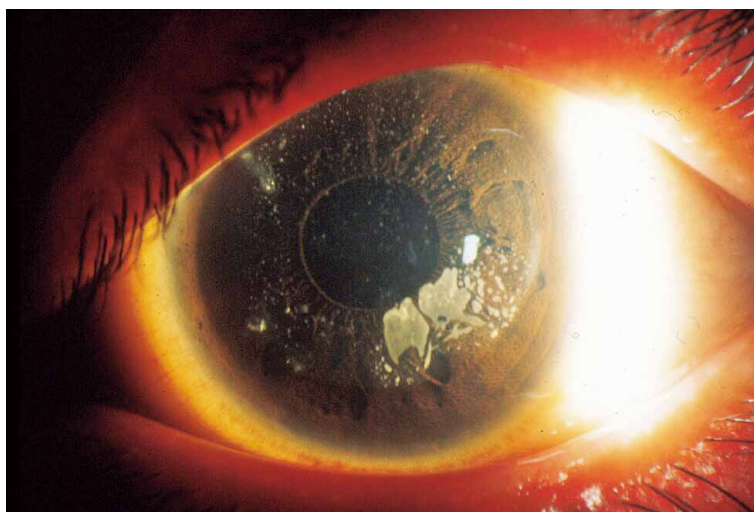

図 45



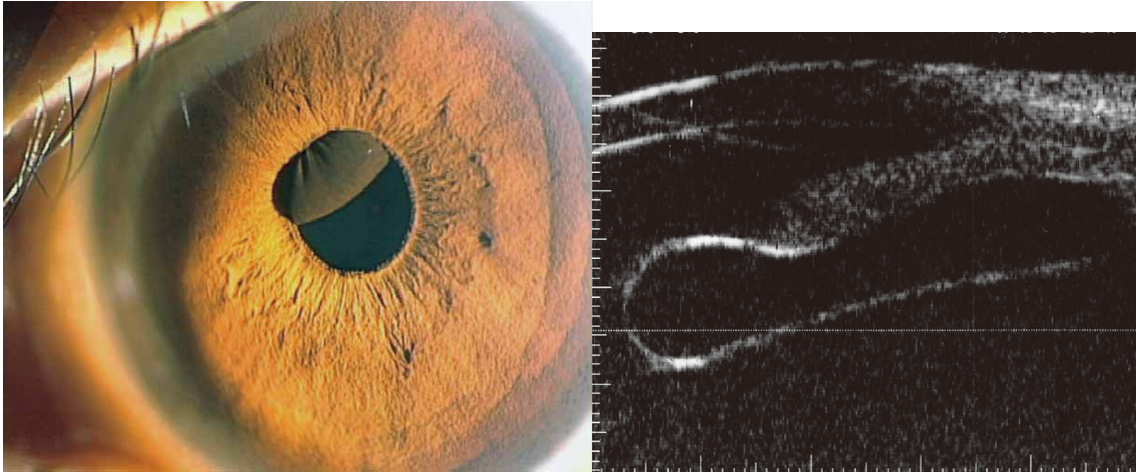

(問題 45)

図 46



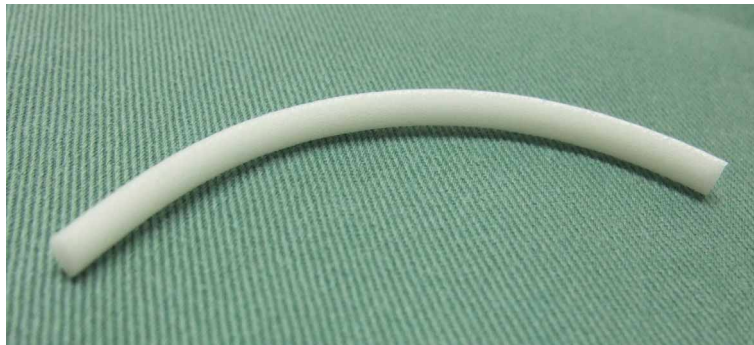

(問題 46)

図 47A



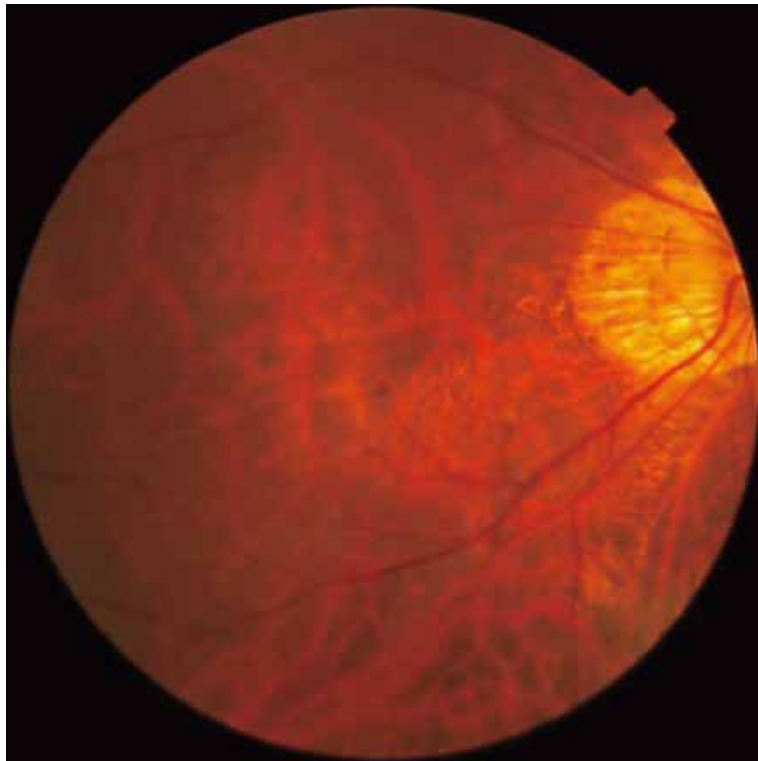

(問題 47)

図 47B



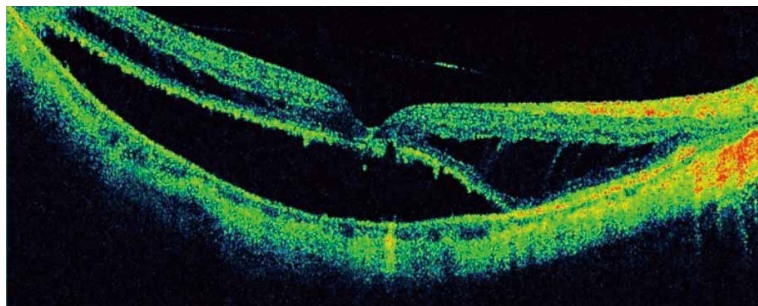

(問題 47)

図 48A



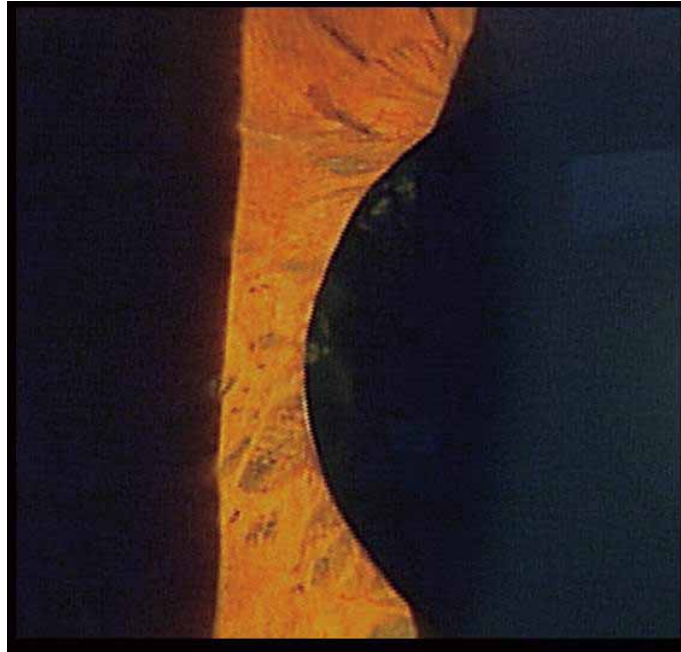

(問題 48)

図 48B



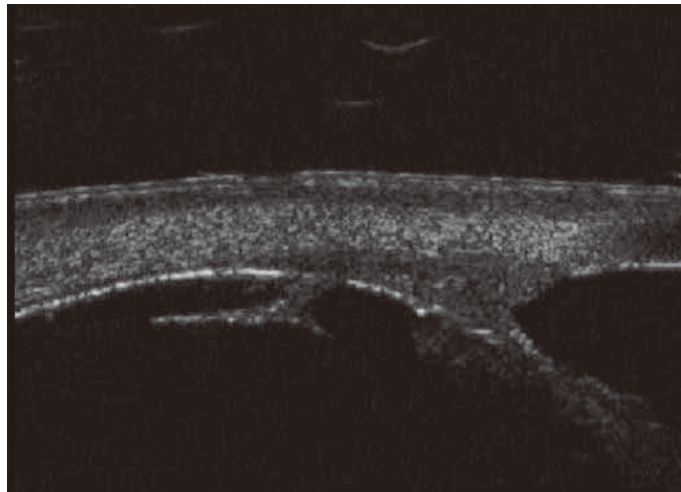

(問題 48)

図 48C



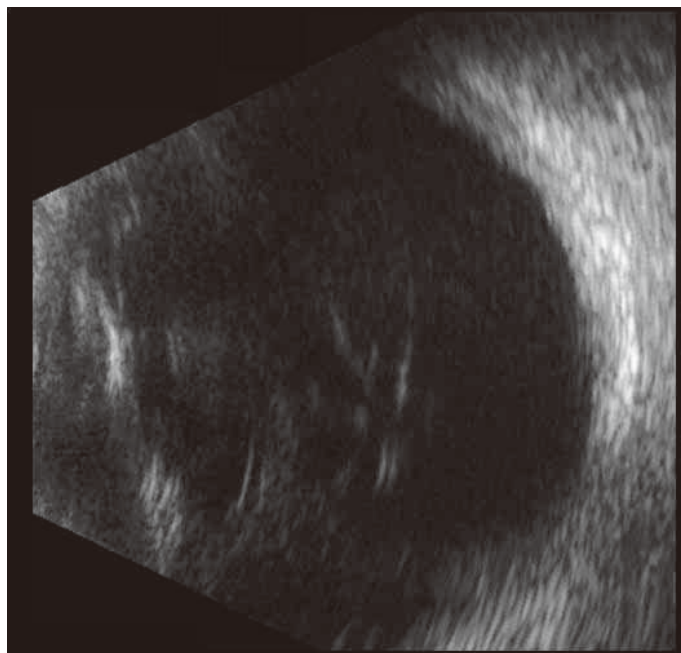

(問題 48)

図 49



(問題 49)

図 50A



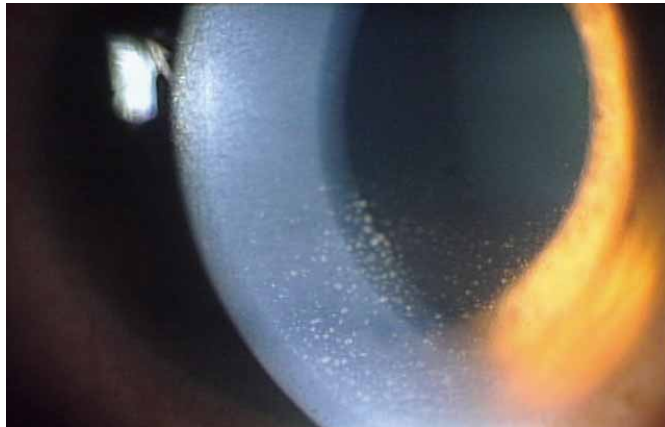

(問題 50)

図 50B



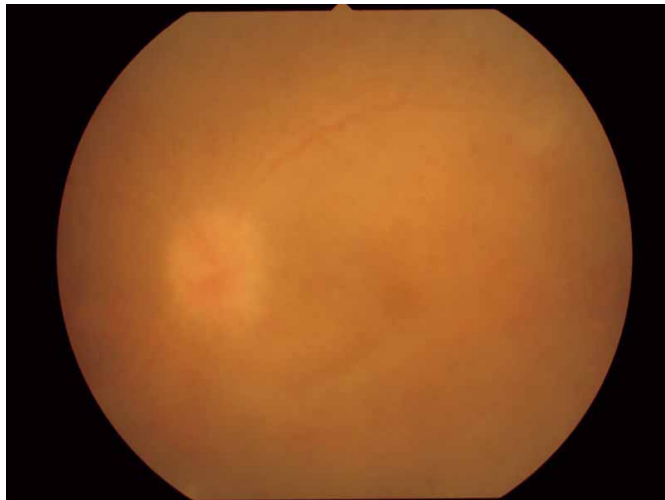

(問題 50)

図 50C



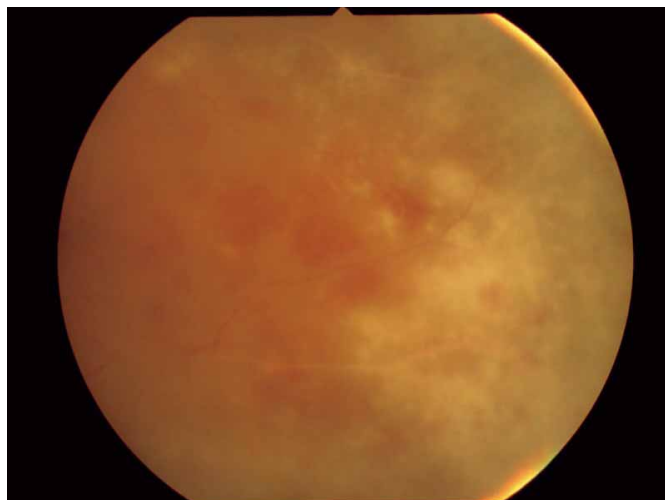

(問題 50)