図 1
(H-E 染色)



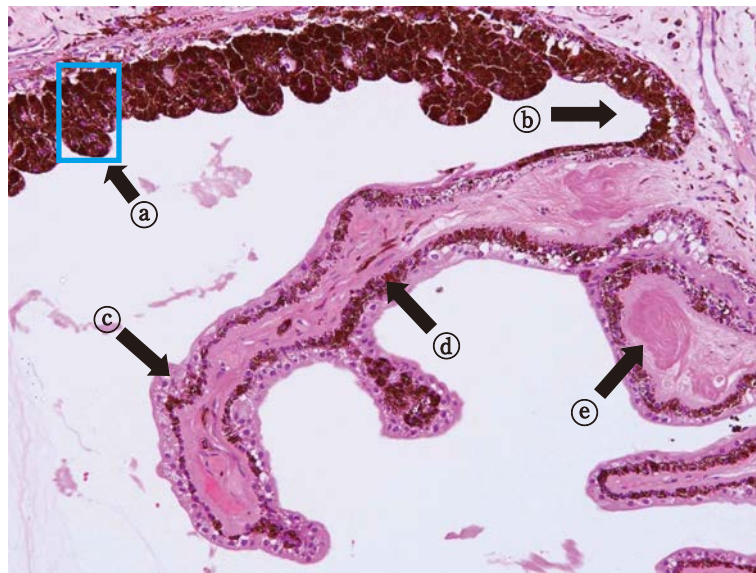

(問題 1)

図 2



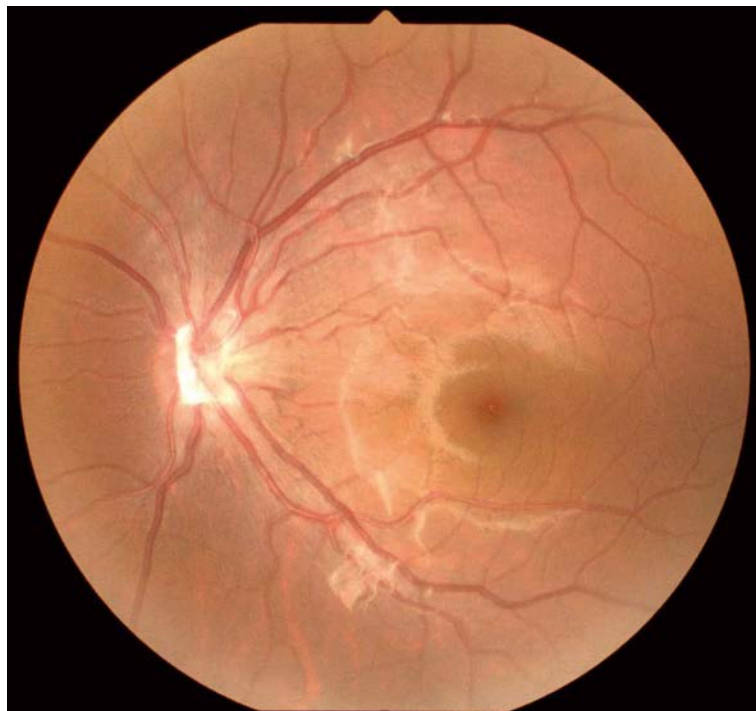

(問題 2)

図 3



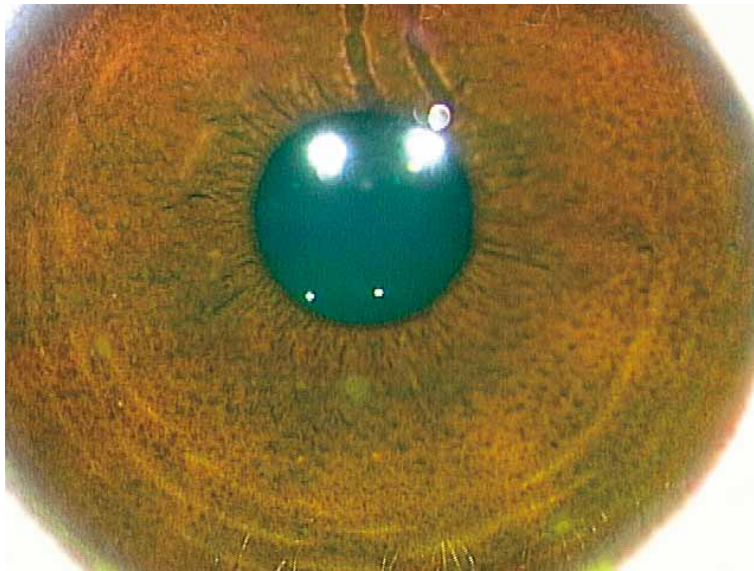

(問題 3)

図 4

(問題 4)

図 5A

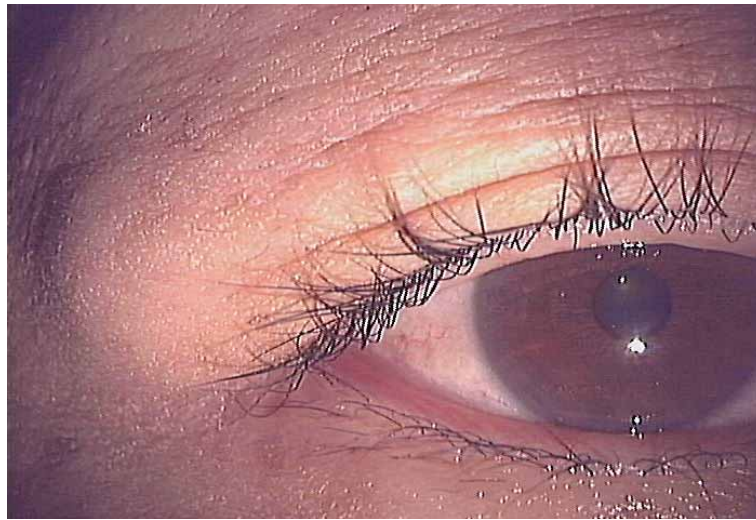

(問題 5)

図 5B
(H-E 染色)

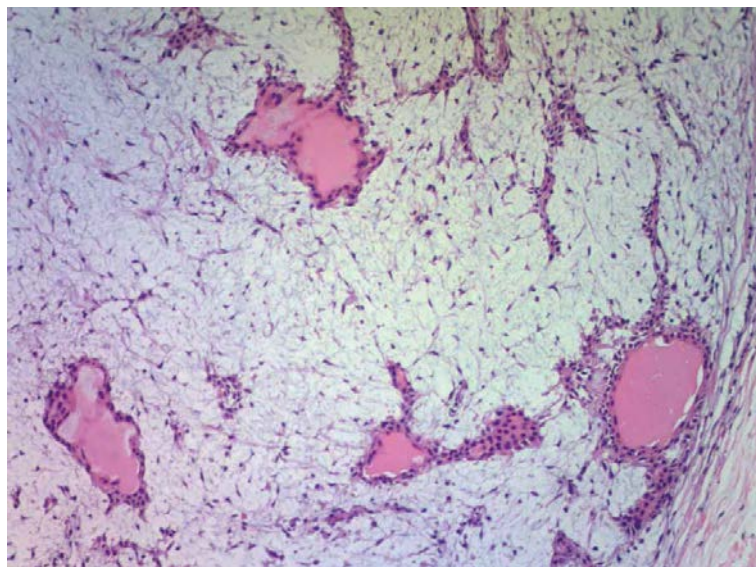

(問題 5)

図 6



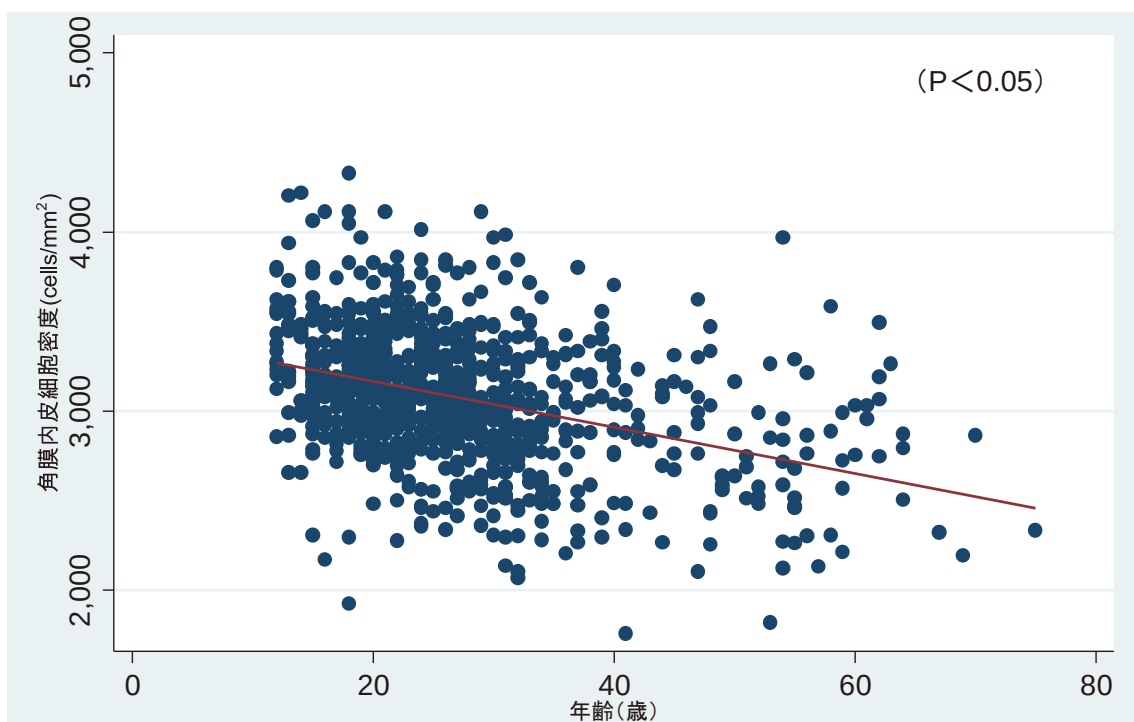

(問題 6)

図 7



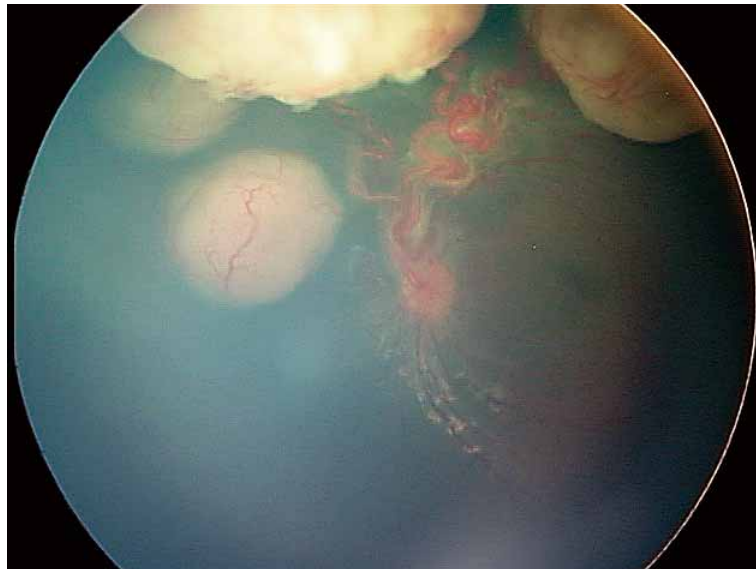

(問題 7)

図 8A



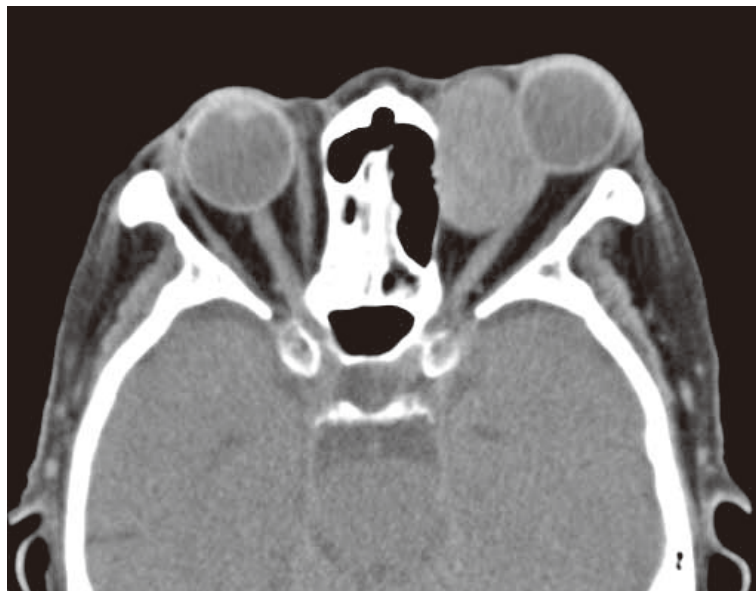

(問題 8)

図 8B
(H-E 染色)



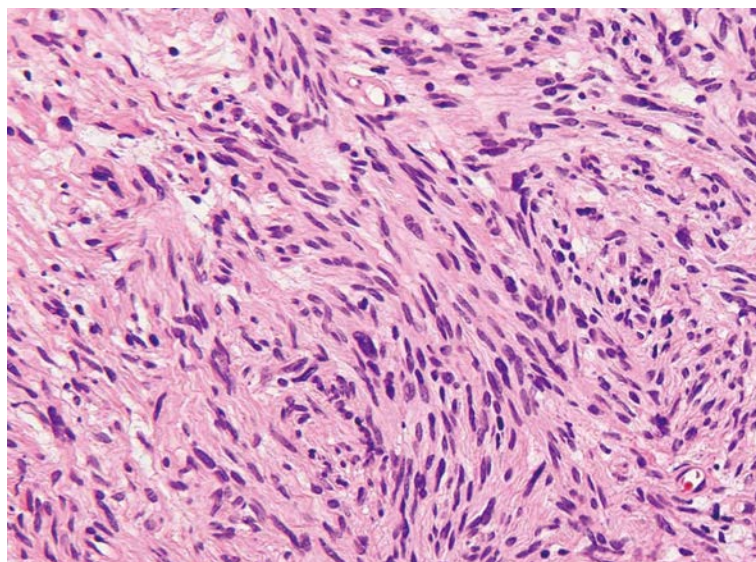

(問題 8)

図 9



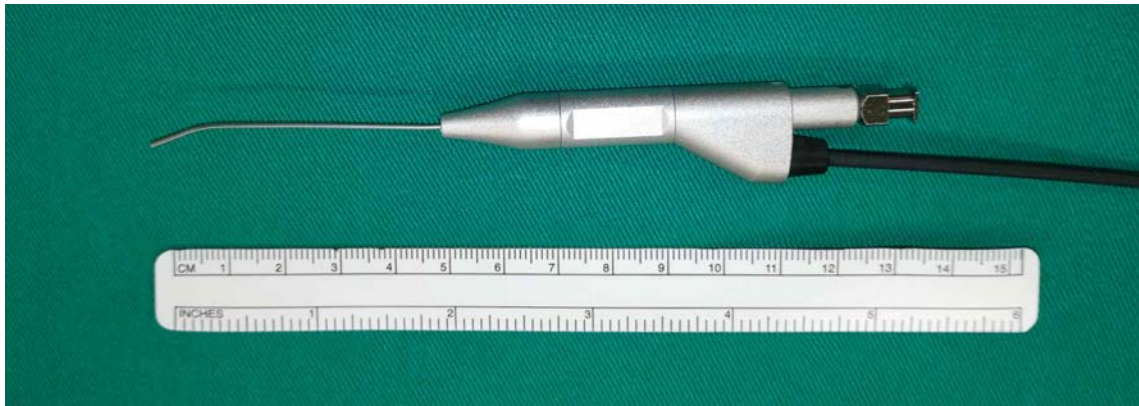

(問題 9)

図 10



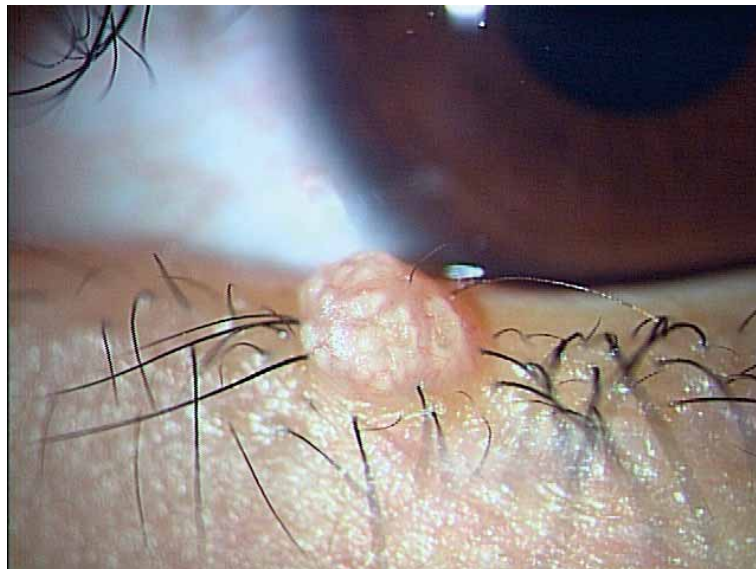

(問題 10)

図 11A



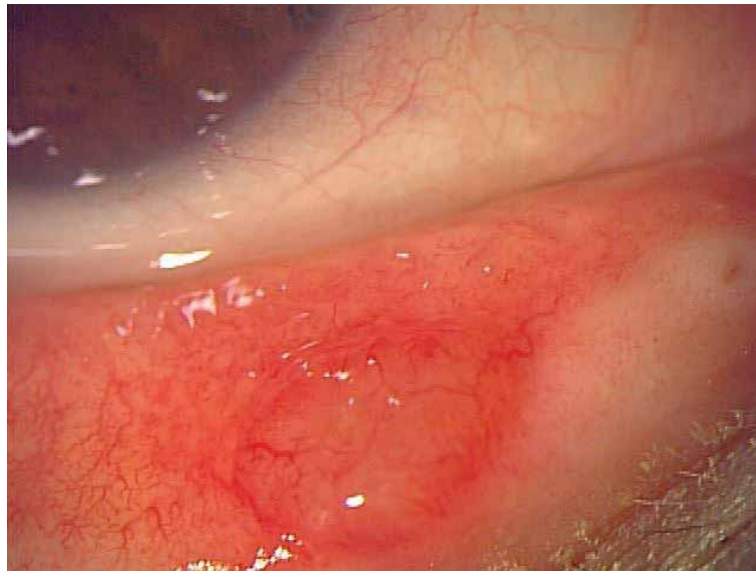

(問題 11)

図 11B
(H-E 染色)



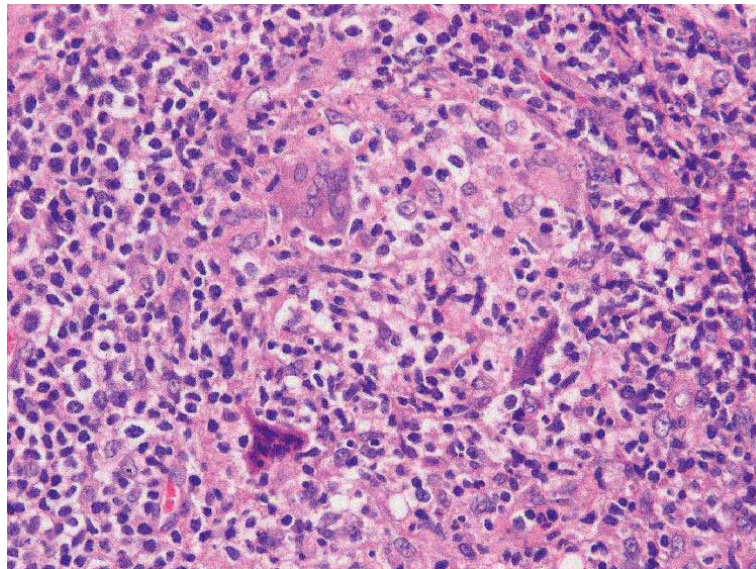

(問題 11)

図 12

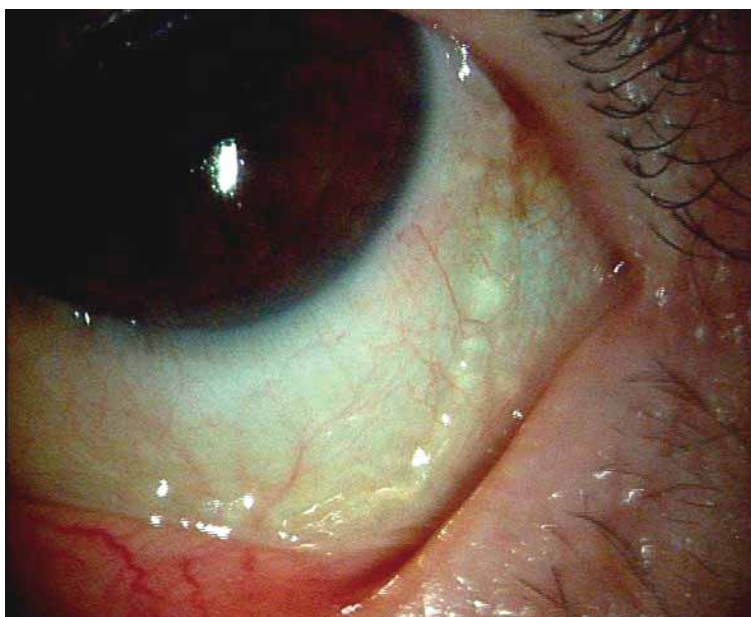

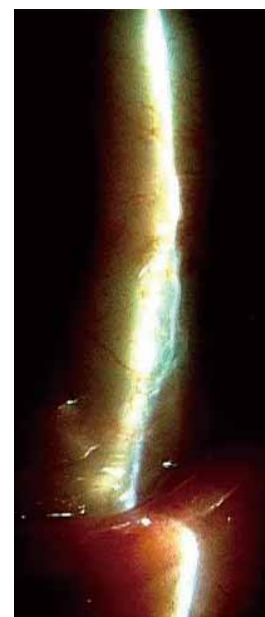

(問題 12)

図 13A

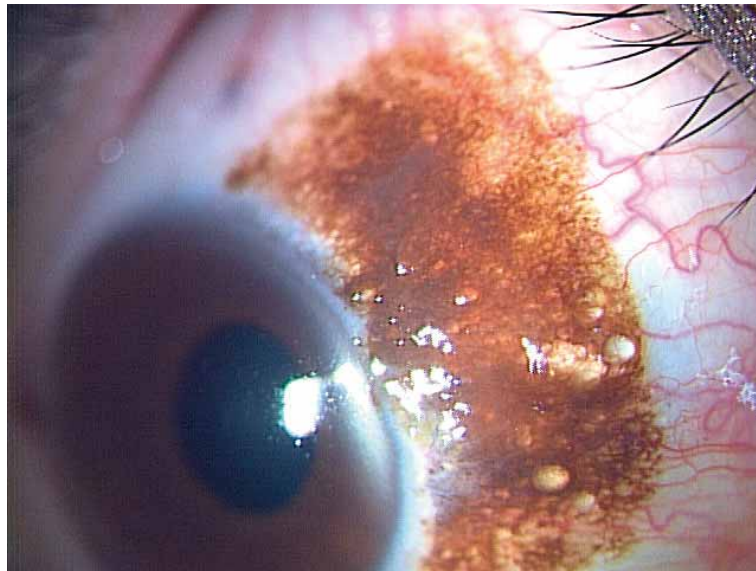

(問題 13)

図 13B
(H-E 染色)

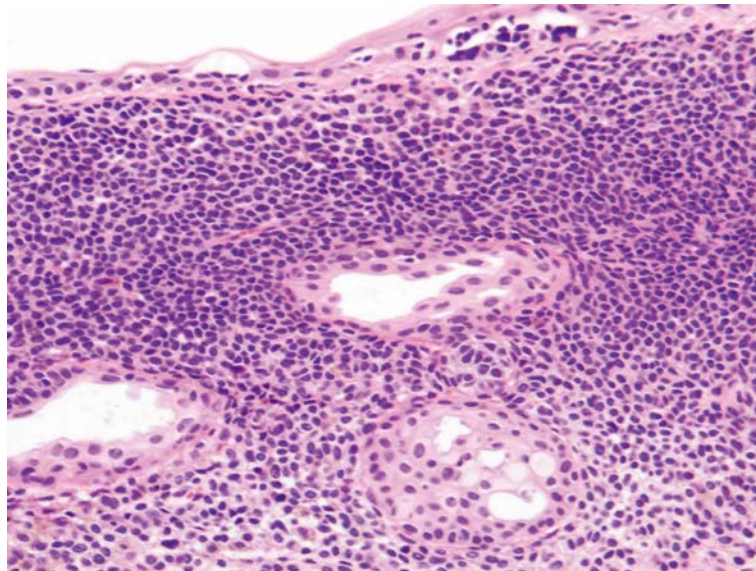

(問題 13)

図 14



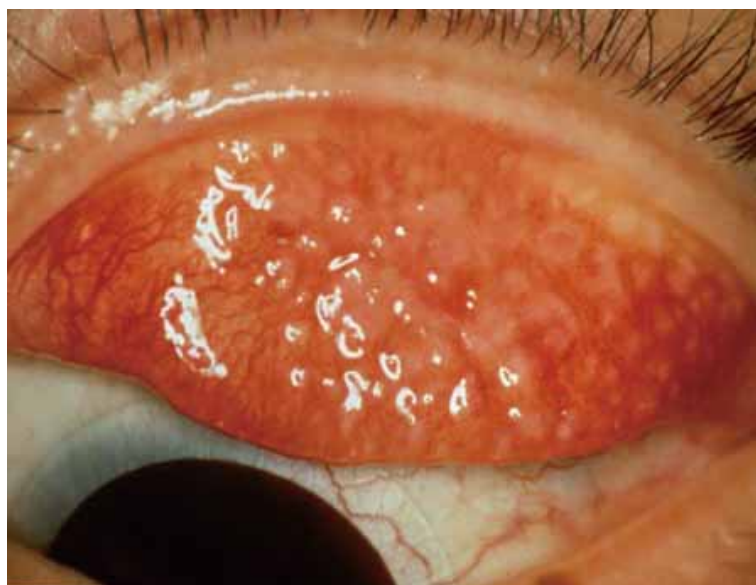

(問題 14)

図 15A



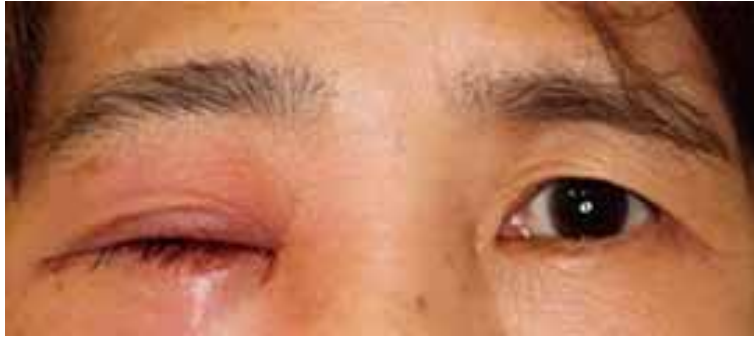

(問題 15)

図 15B



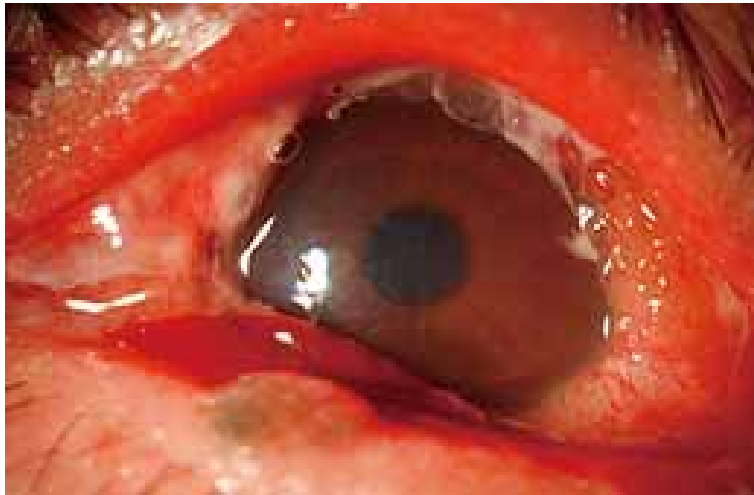

(問題 15)

図 16A



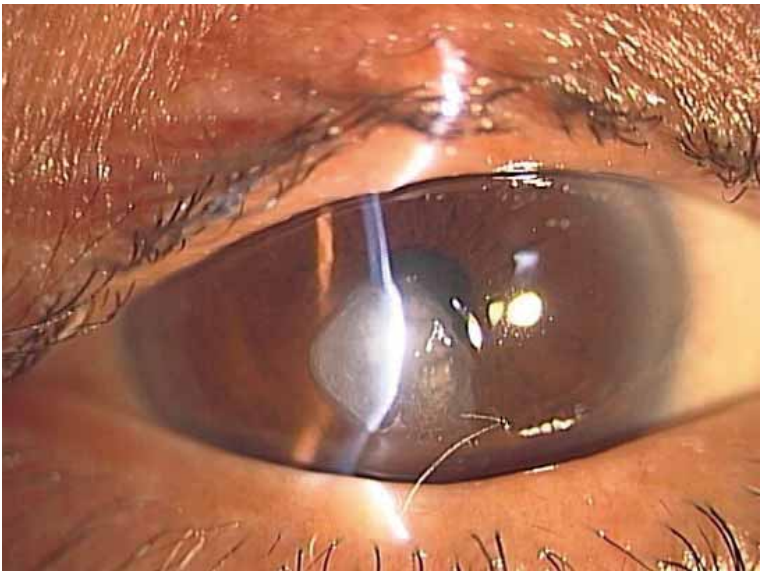

(問題 16)

図 16B



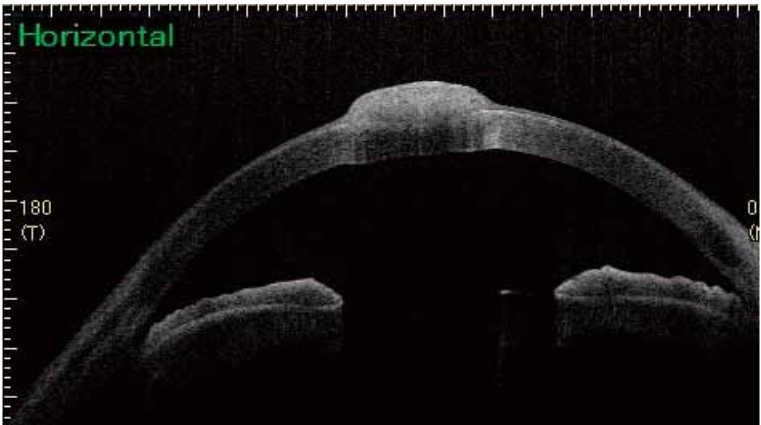

(問題 16)

図 17A



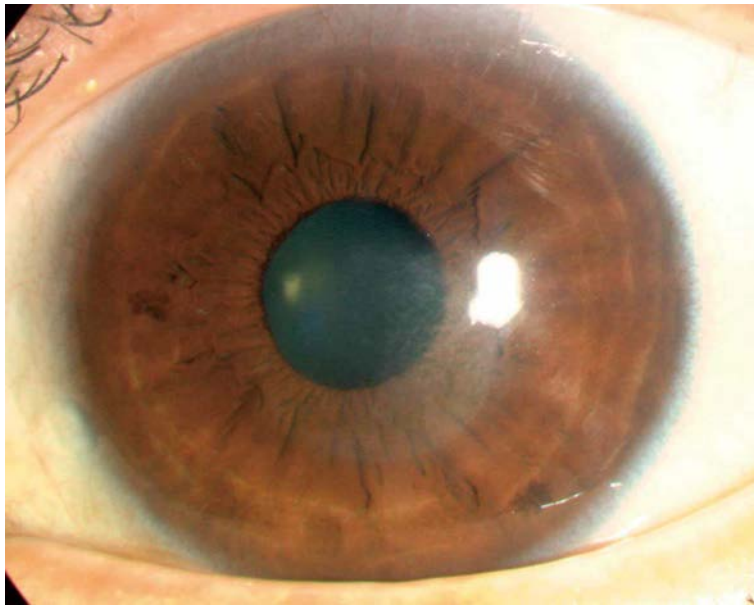

(問題 17)

図 17B



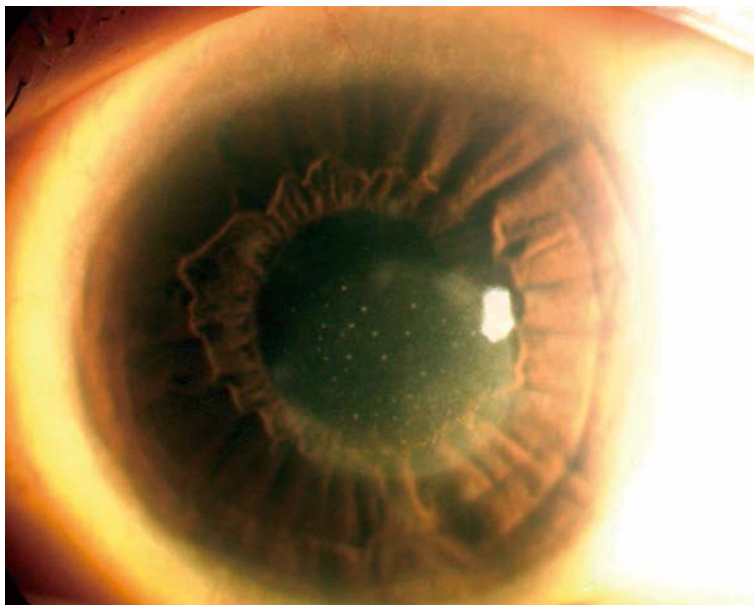

(問題 17)

図 18



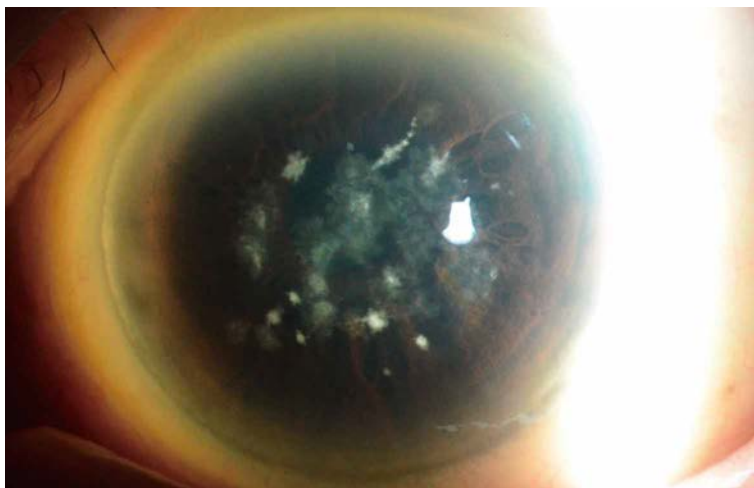

(問題 18)

図 19



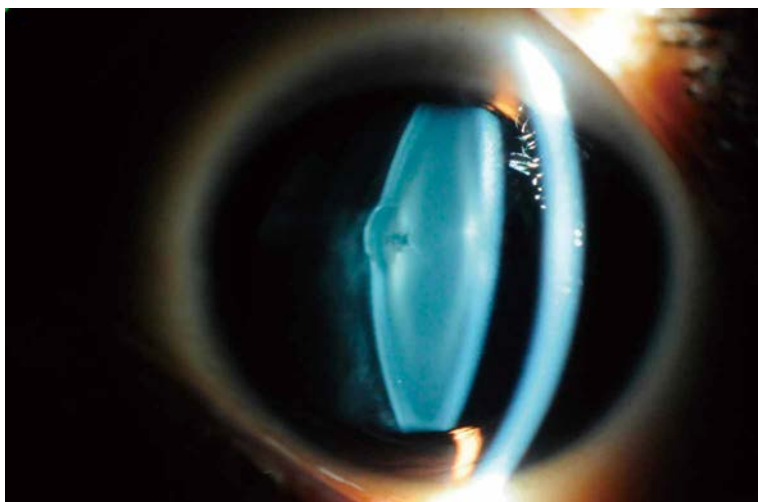

(問題 19)

図 20



(問題 20)

図 21A



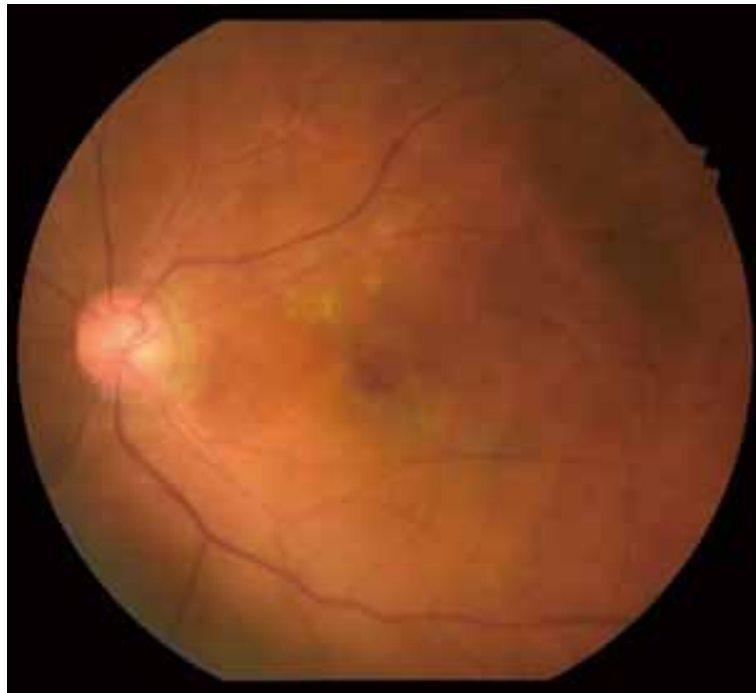

(問題 21)

図 21B



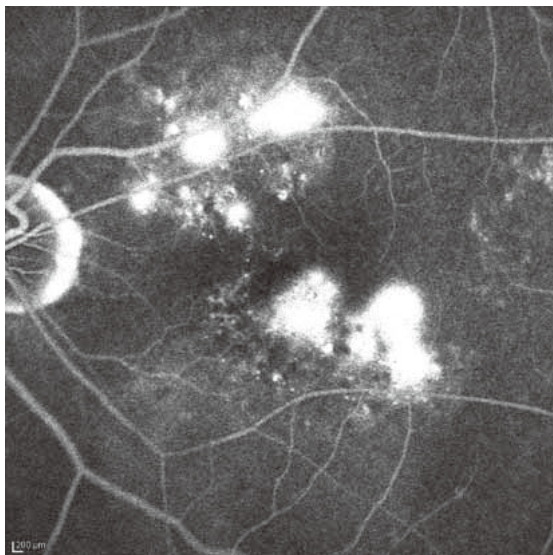

フルオレセイン蛍光眼底造影写真

図 21C



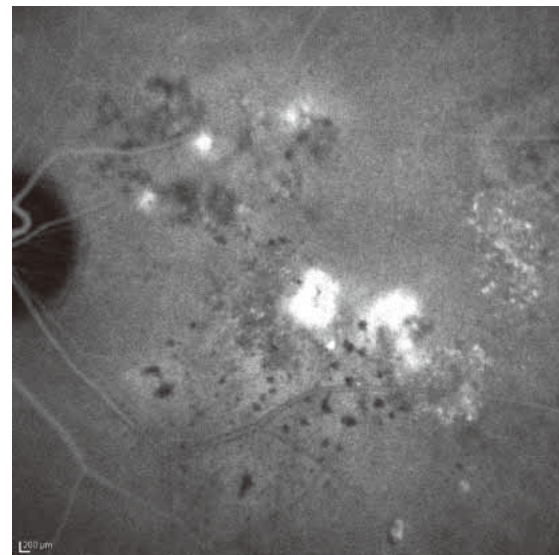

(問題 21)

インドシアニングリーン蛍光眼底造影写真

図 21D



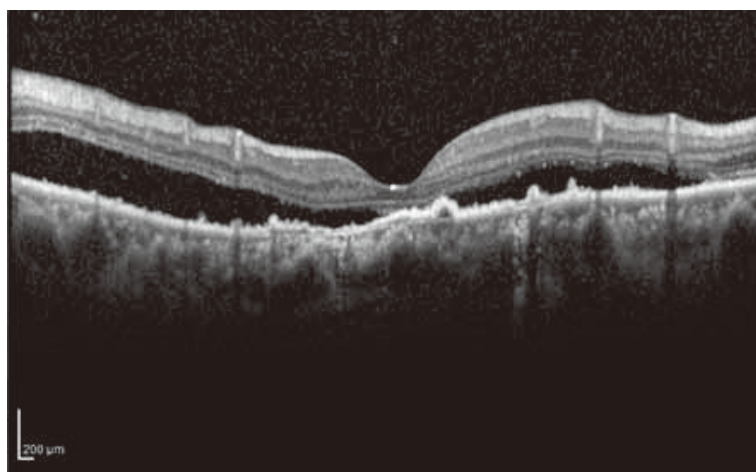

(問題 21)

図 22

(問題 22)

右眼



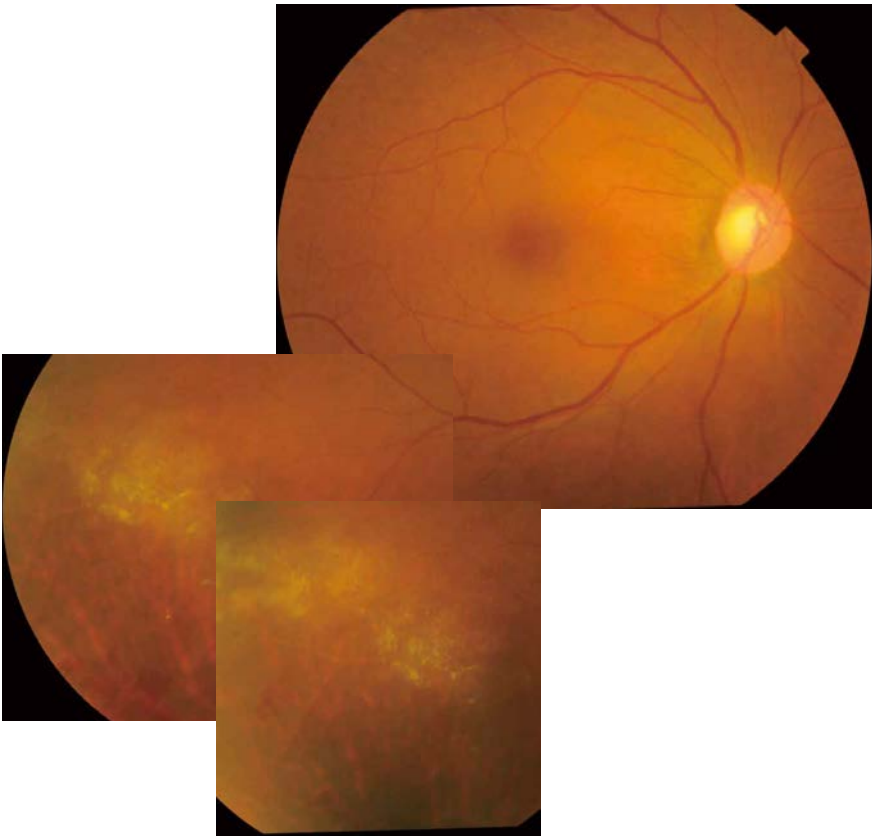

左眼



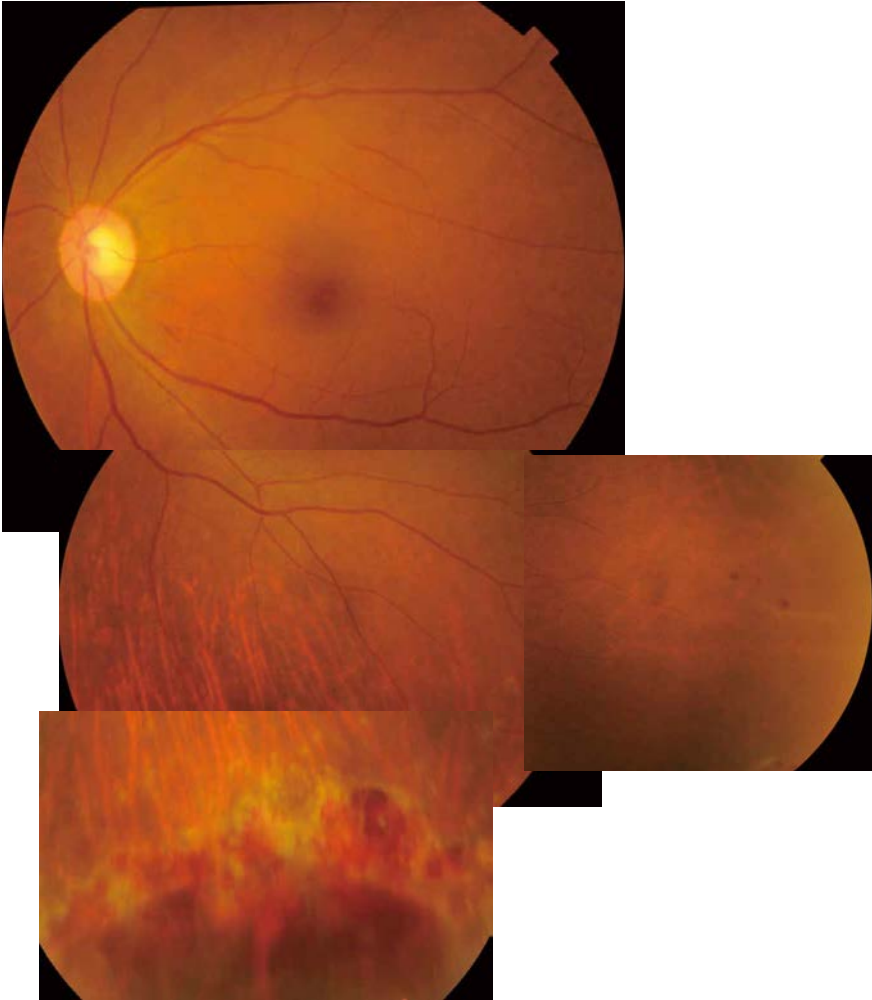

図 23

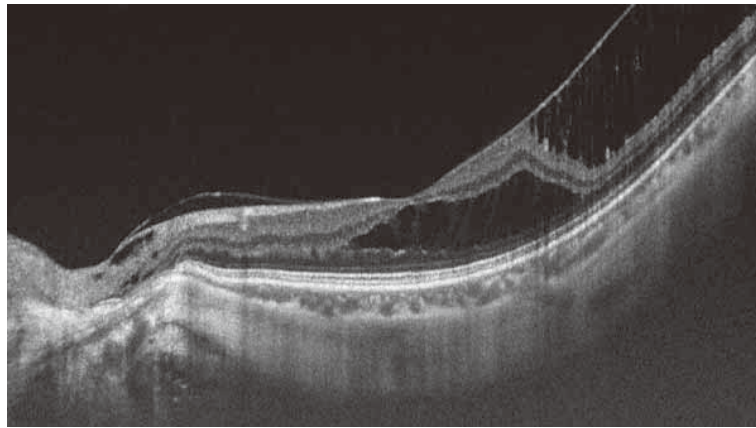

(問題 23)

図 24A



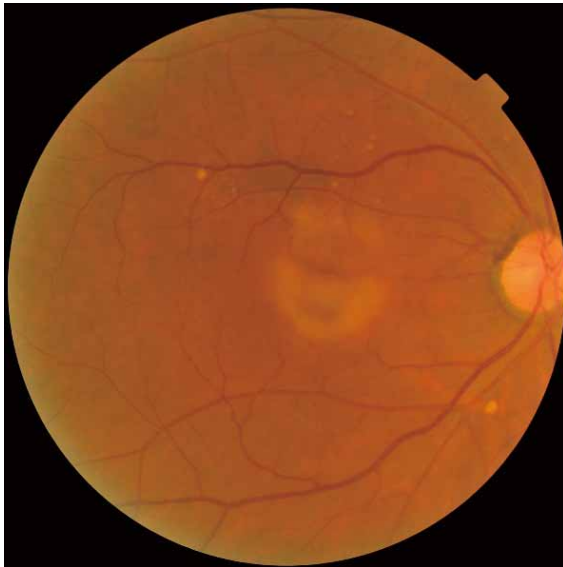

図 24B



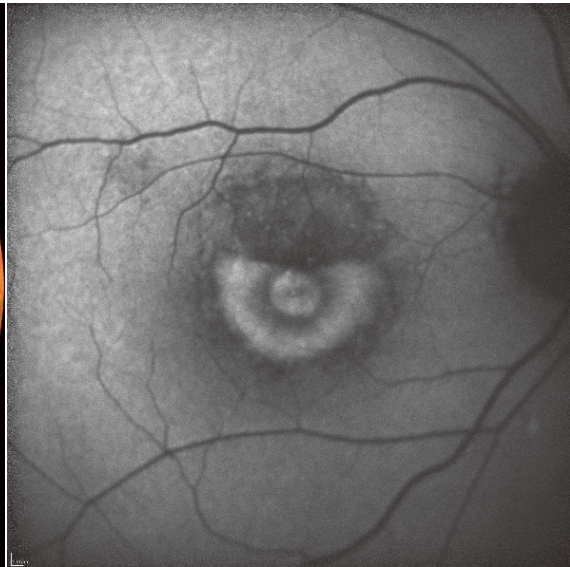

(問題 24)

眼底自発蛍光写真

図 24C



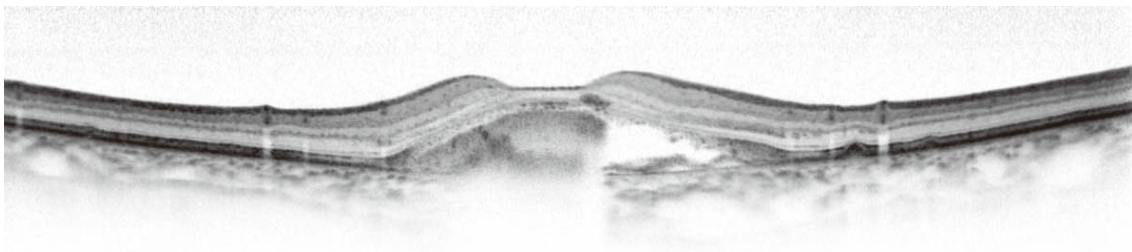

(問題 24)

OCT の垂直断

図 25A



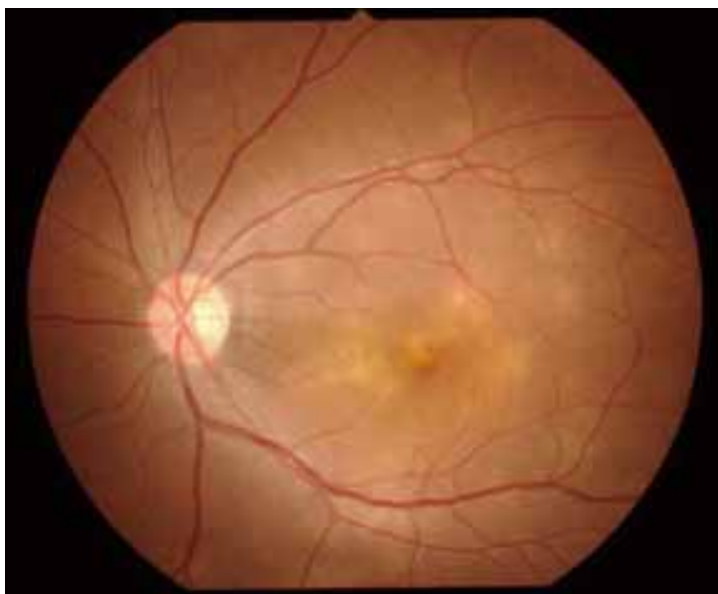

(問題 25)

図 25B



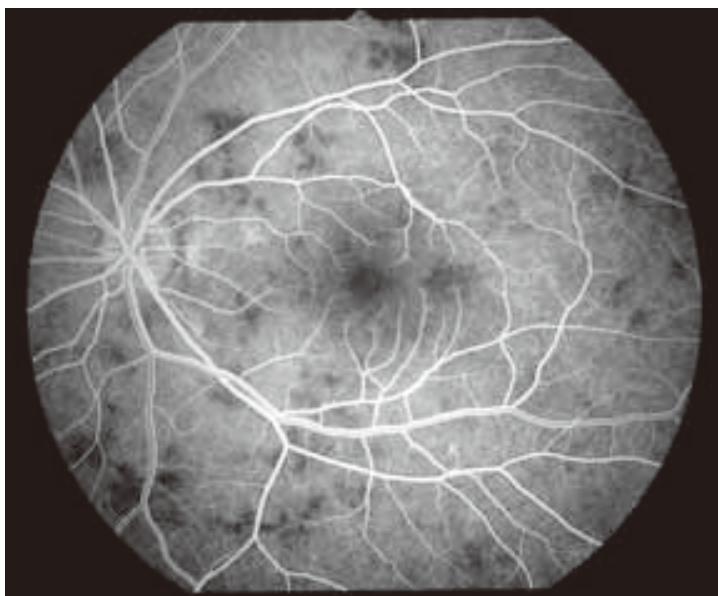

(問題 25)

フルオレセイン蛍光眼底造影写真の初期像

図 25C



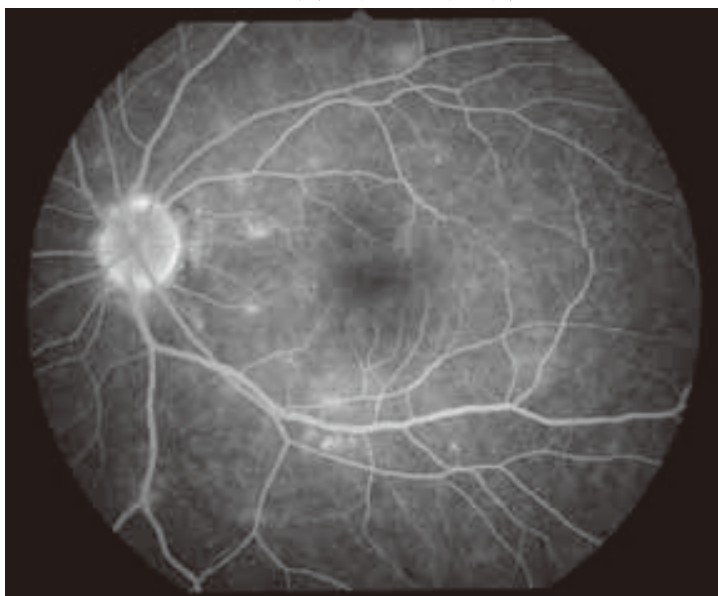

(問題 25)

フルオレセイン蛍光眼底造影写真の後期像

図 26

(問題 26)

①a



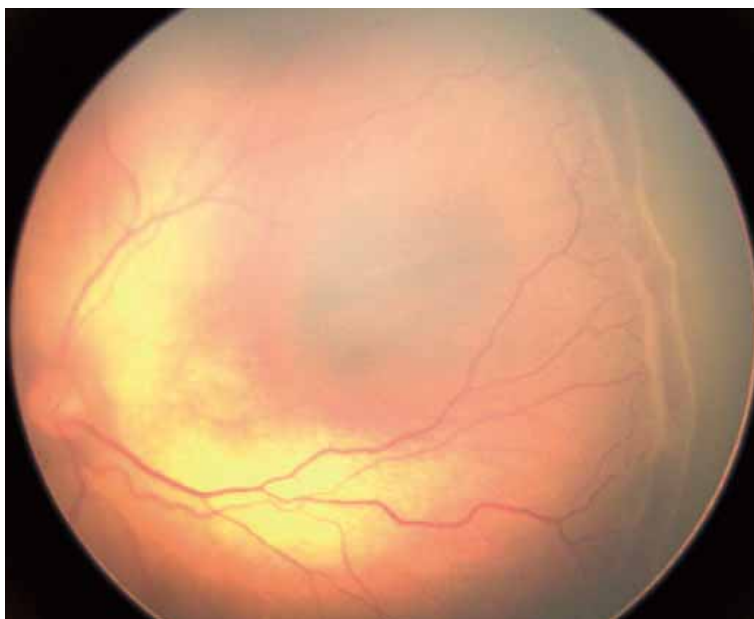

①b



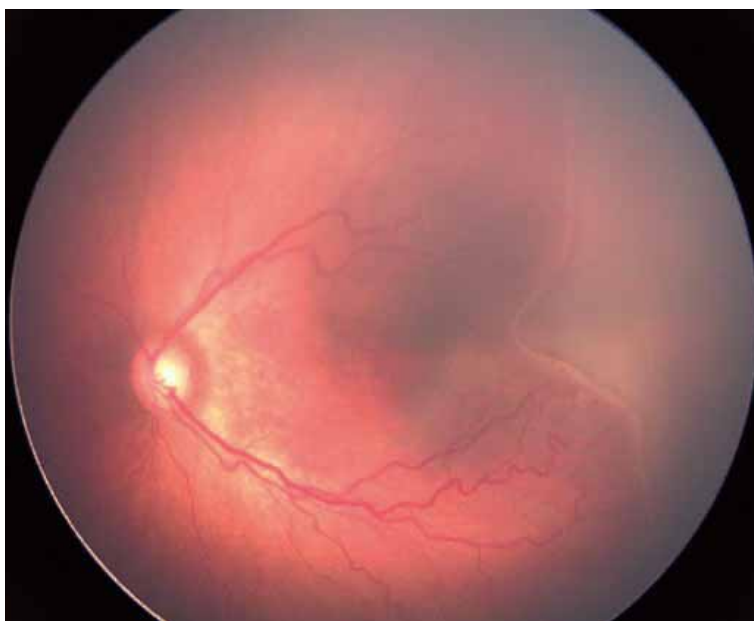

①c

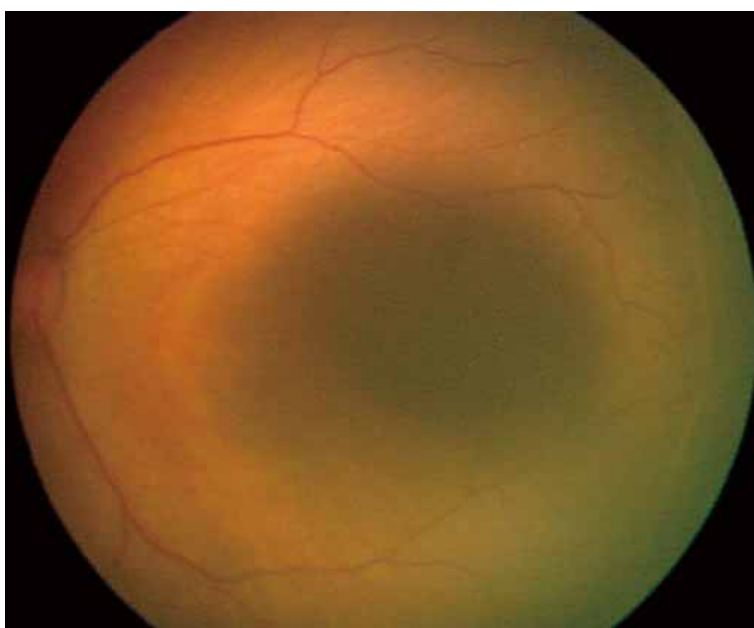

図 26

(問題 26)

④



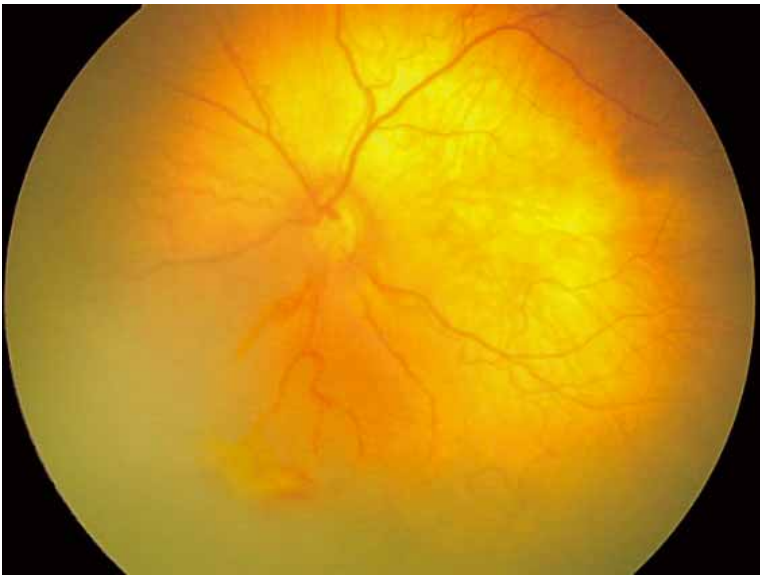

⑤



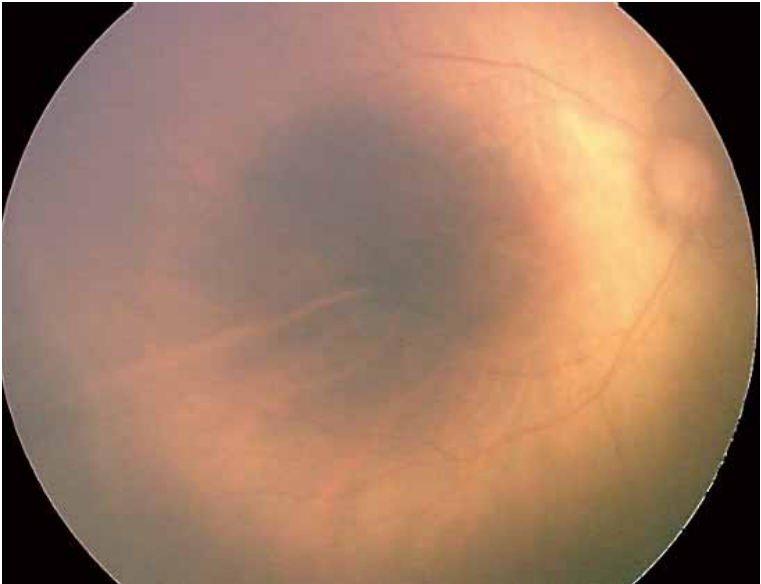

図 27

(問題 27)

右眼



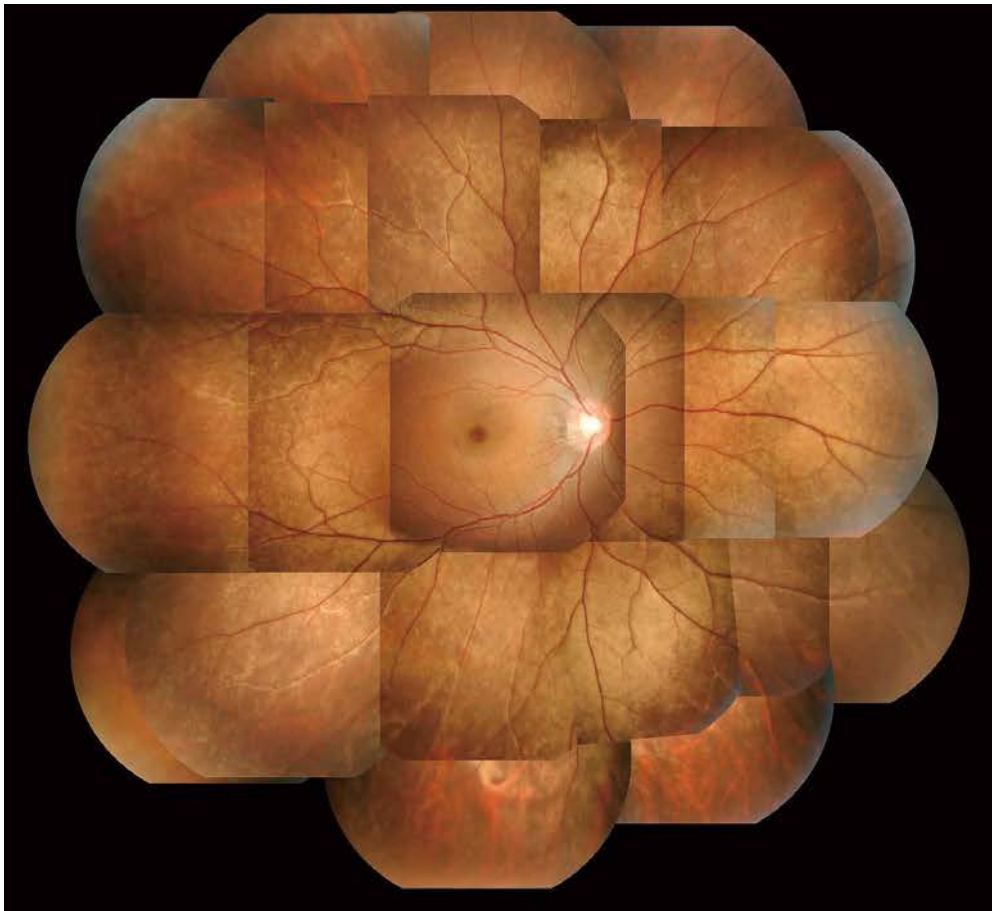

左眼

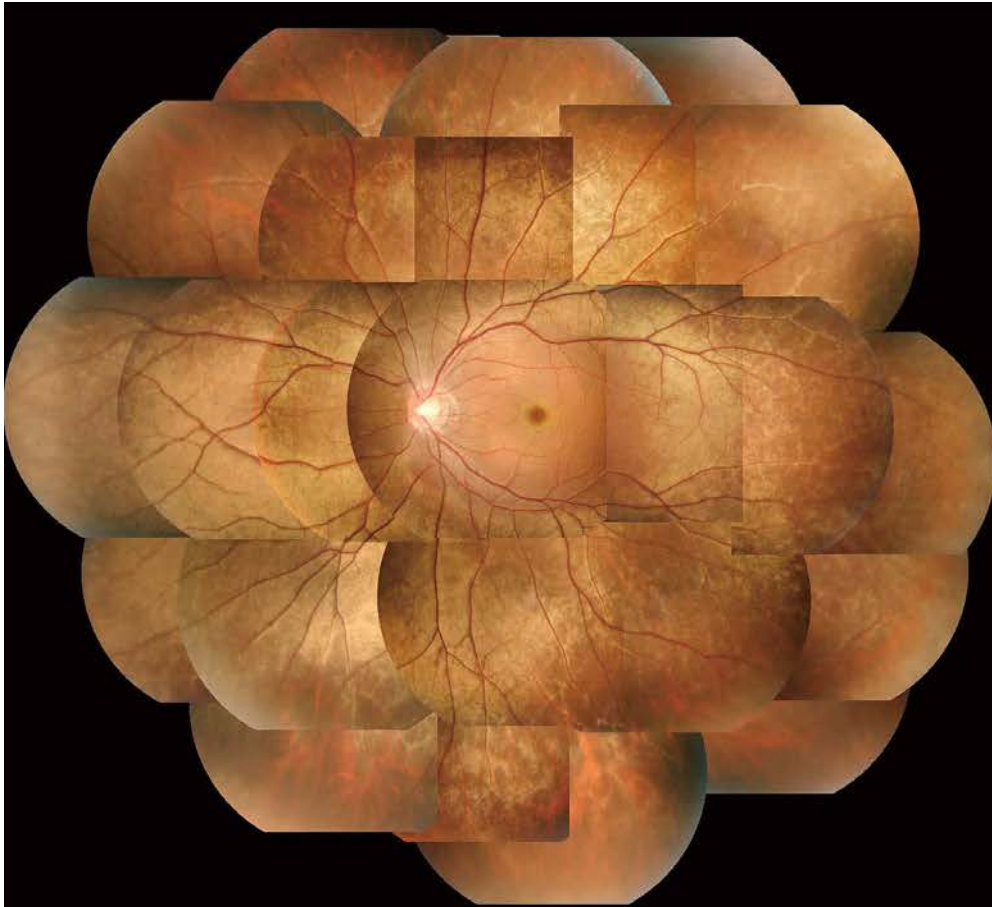

図 28A



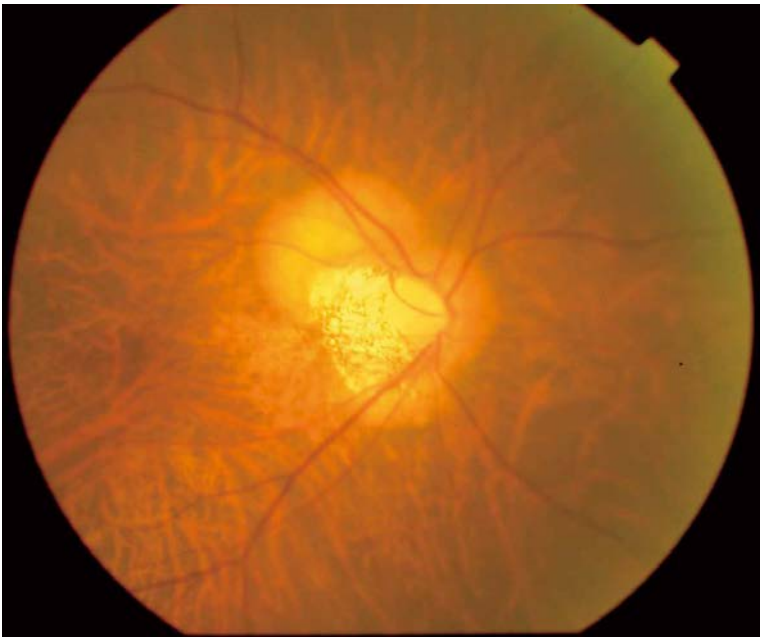

(問題 28)

図 28B



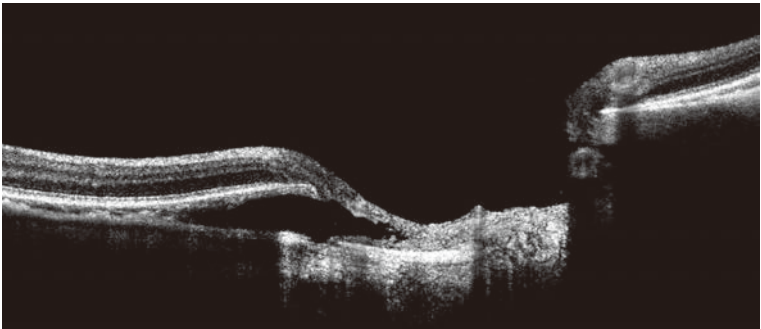

(問題 28)

図 28C



(問題 28)

図 29A



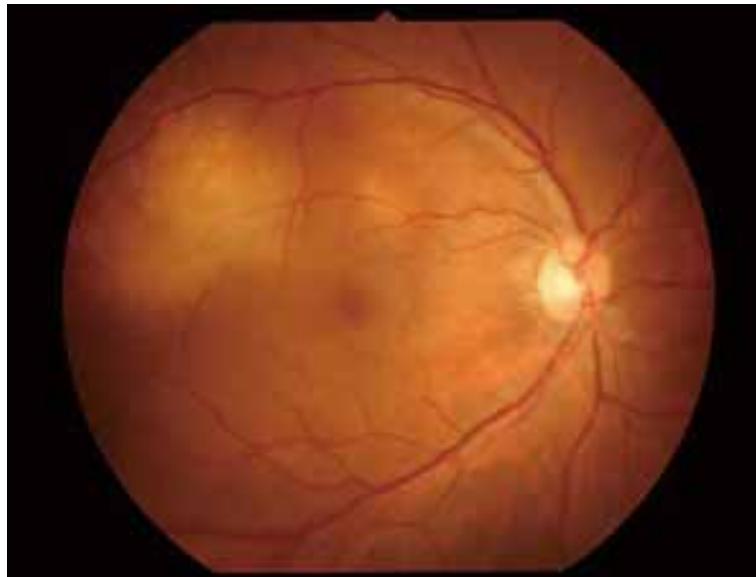

(問題 29)

図 29B



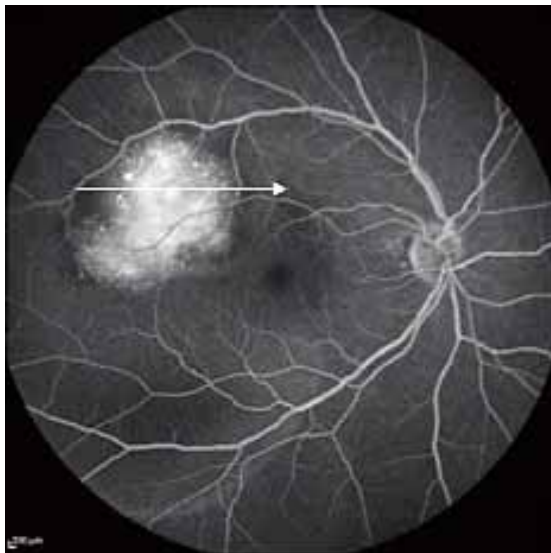

フルオレセイン蛍光眼底造影写真
(図の白矢印は OCT 像の断面部位)

図 29C



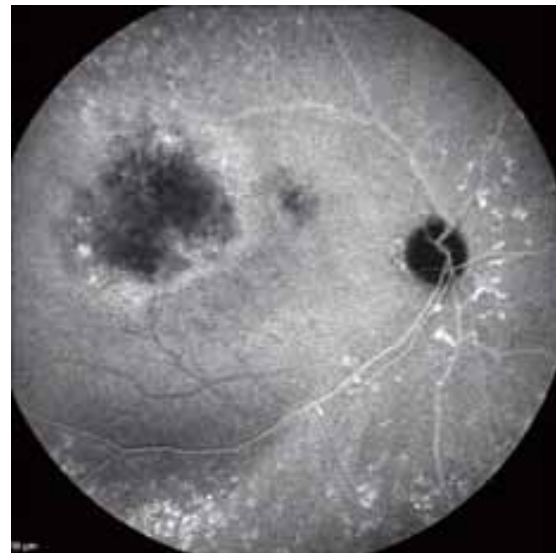

(問題 29)

インドシアニングリーン蛍光眼底造影写真

図 29D

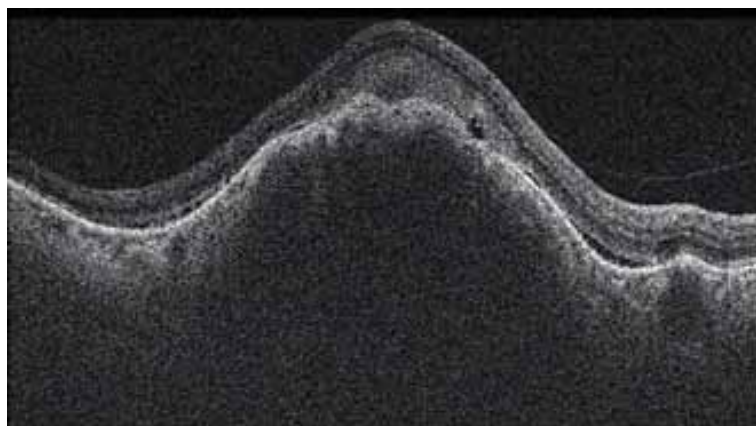

(問題 29)

図 30

(問題 30)

右眼
OCT 像(水平断)



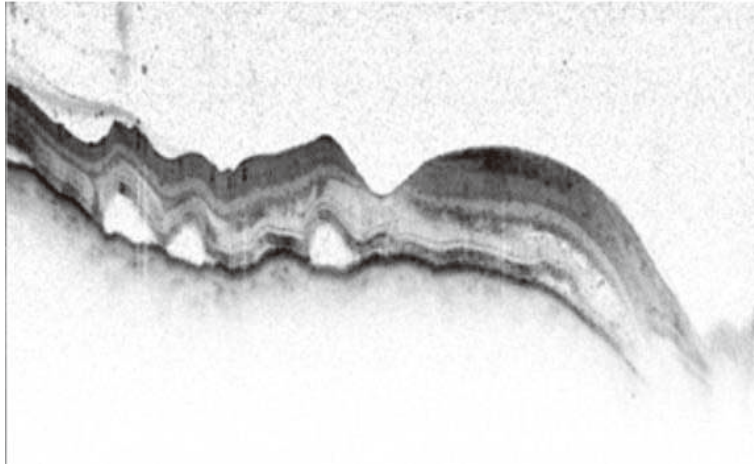

左眼
OCT 像(水平断)

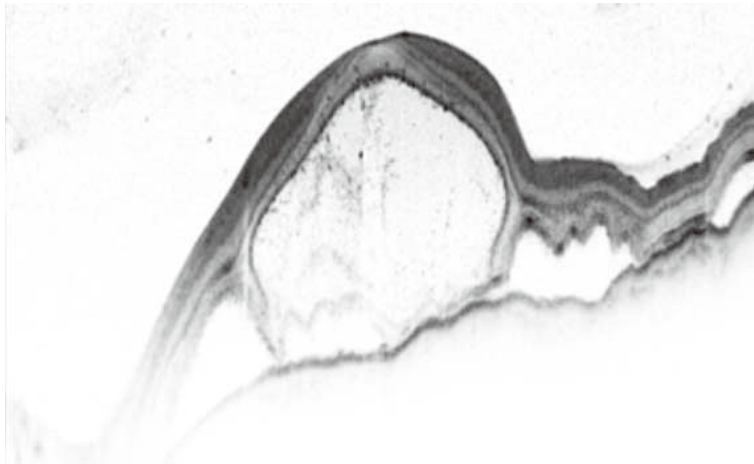

図 31A



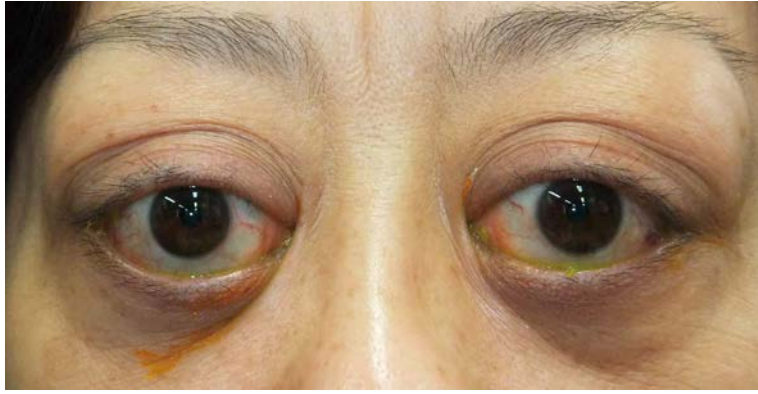

(問題 31)

図 31B



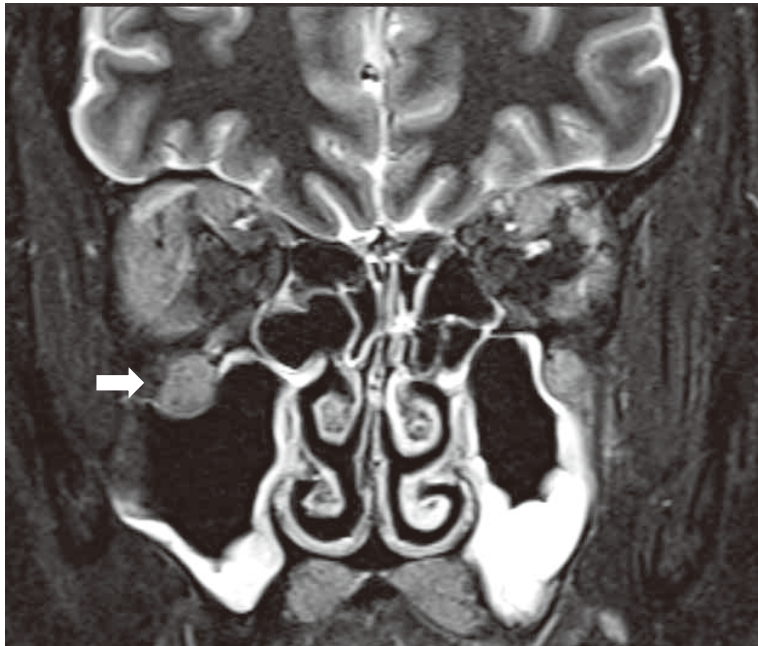

(問題 31)

図 32



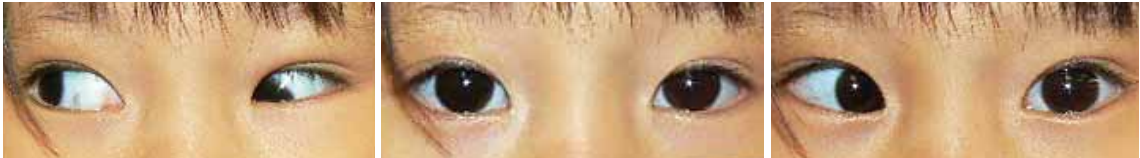

(問題 32)

図 33



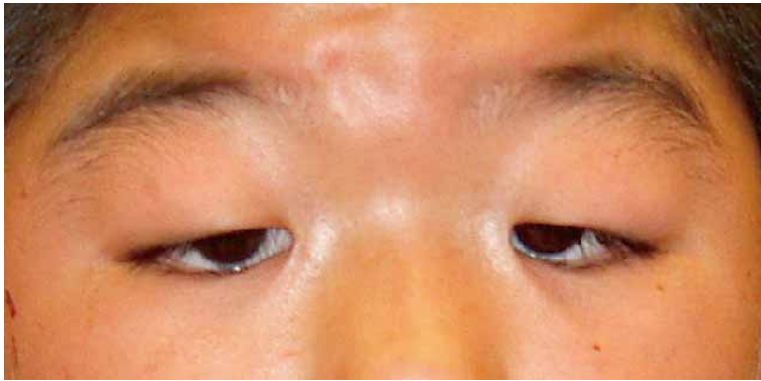

(問題 33)

図 34A



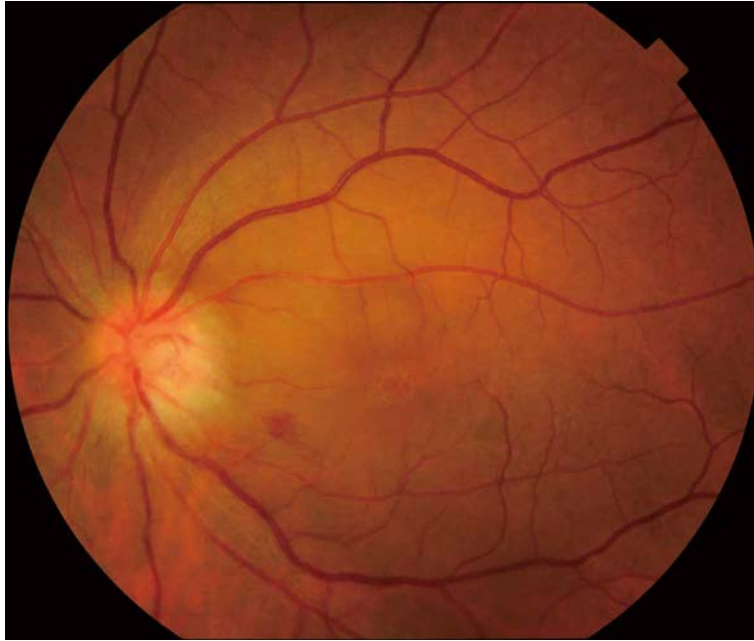

(問題 34)

図 34B



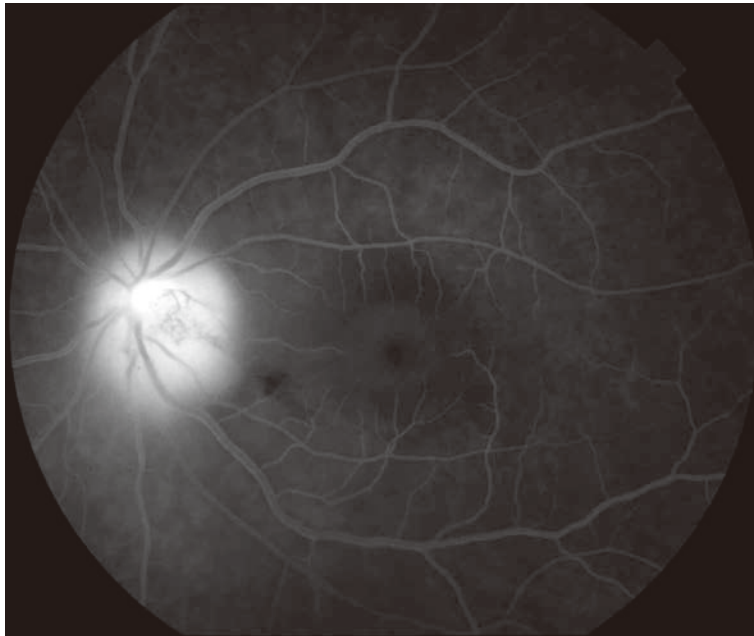

(問題 34)

図 34C



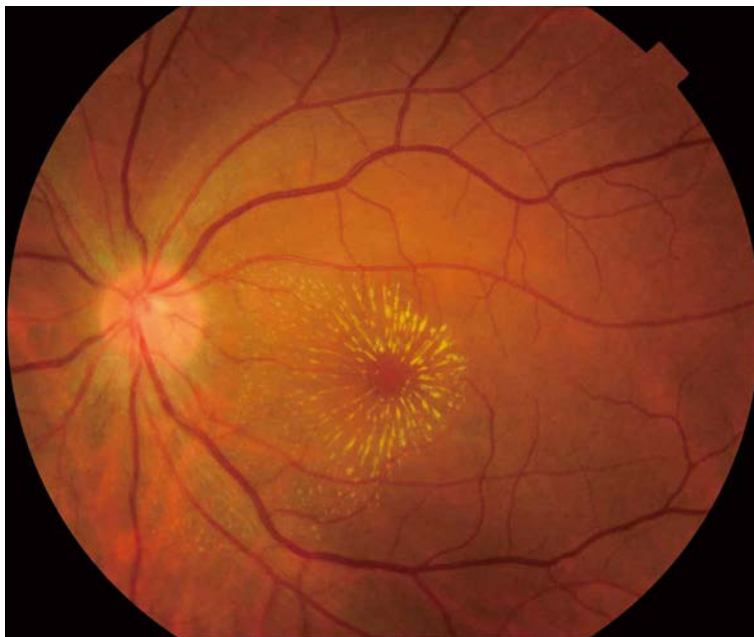

(問題 34)

図 35A



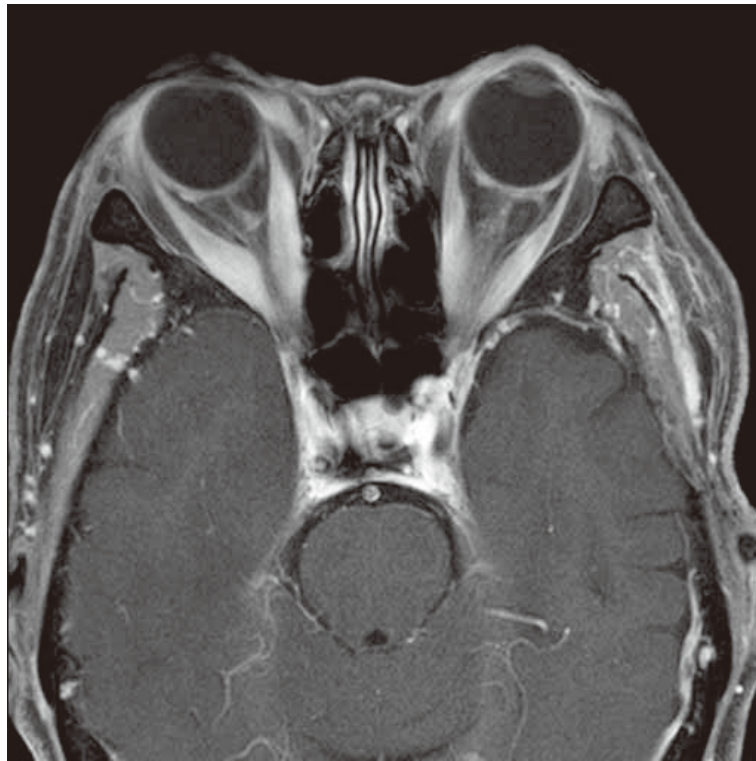

(問題 35)

MRI 水平断

図 35B



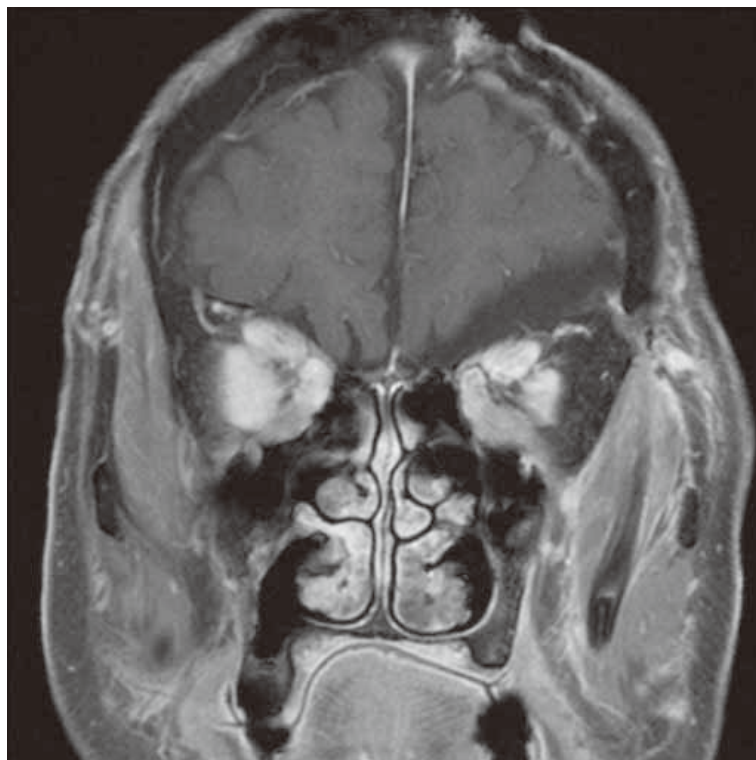

(問題 35)

MRI 冠状断

図 36A



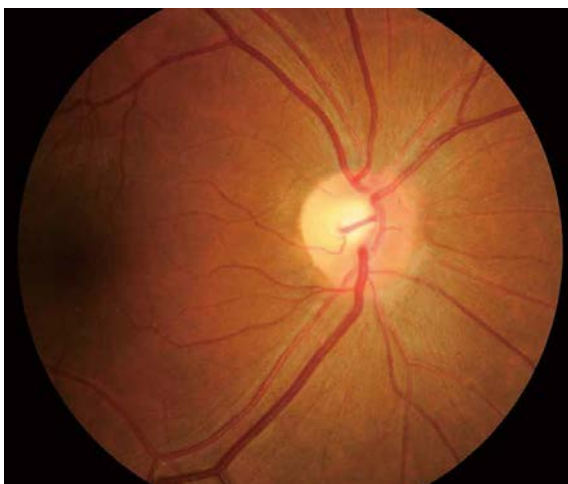

(問題 36)



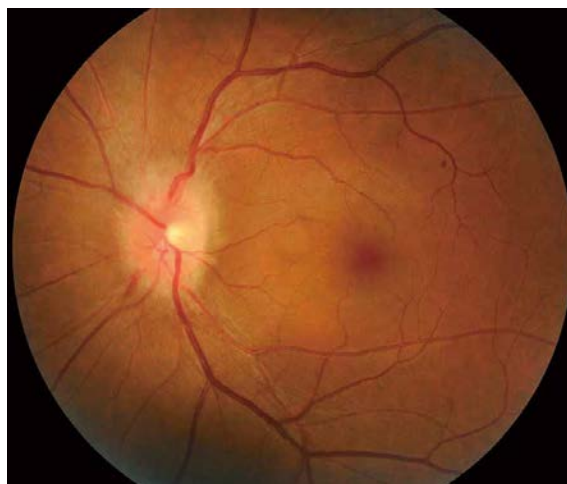

図 36B

(問題 36)

① a



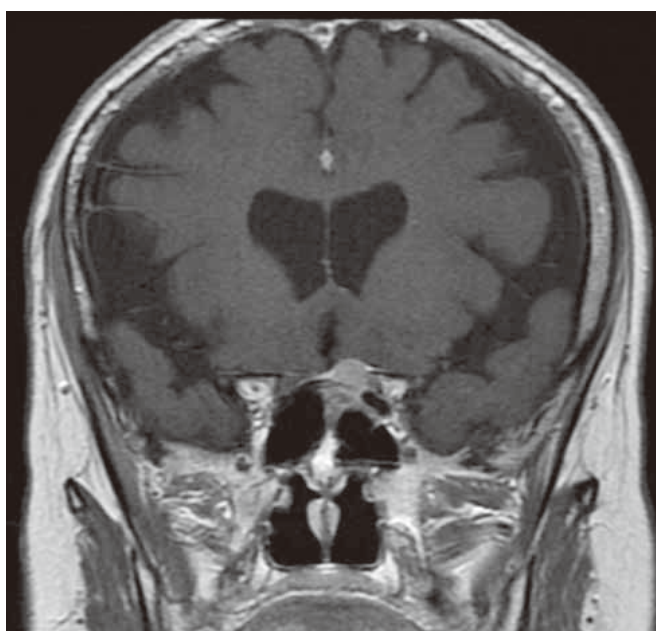

① b

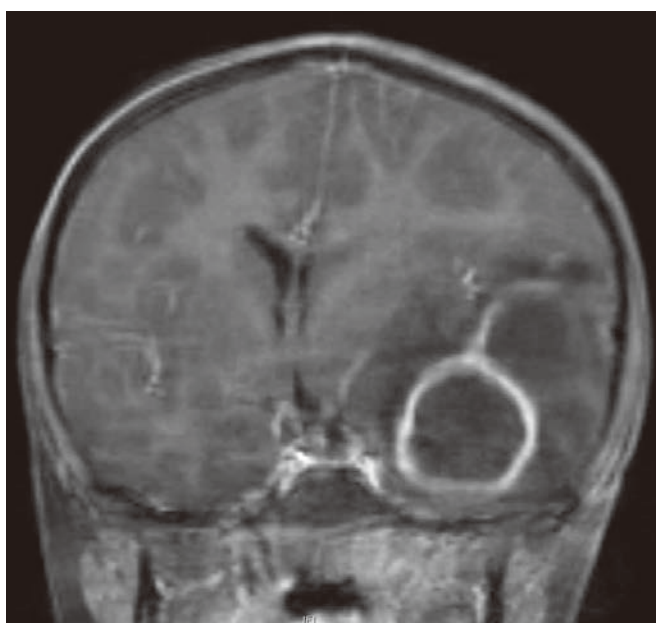

図 36B

(問題 36)

c



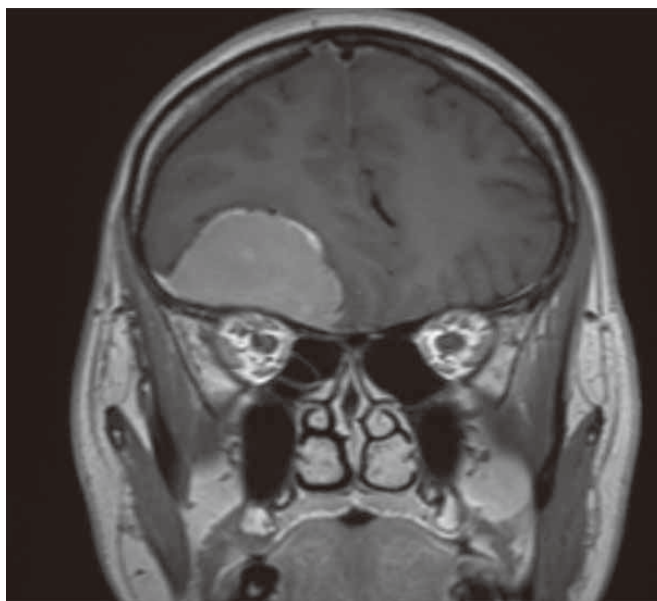

d



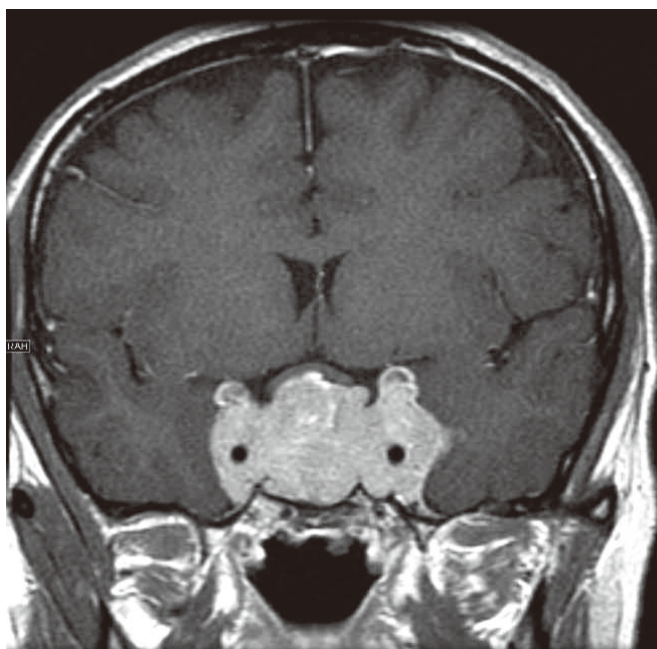

e

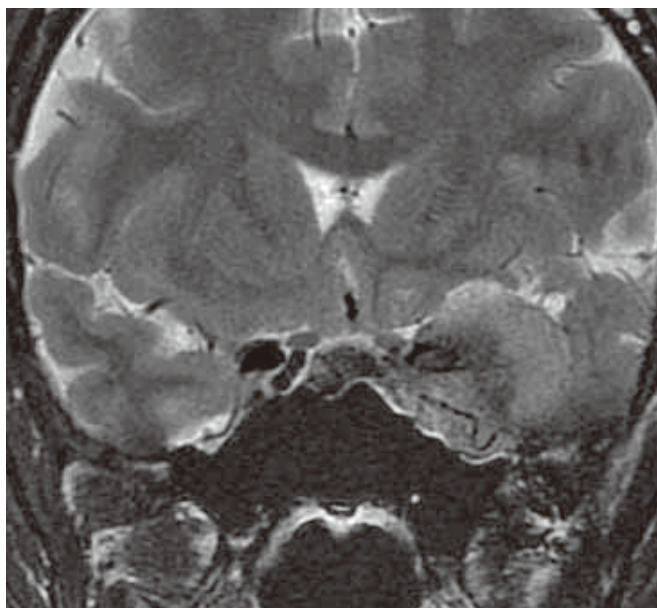

図 37A



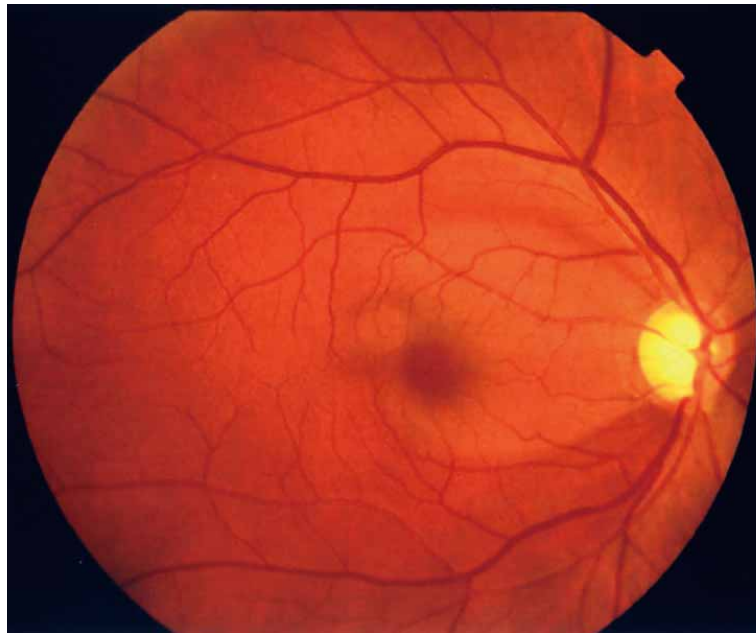

(問題 37)

図 37B



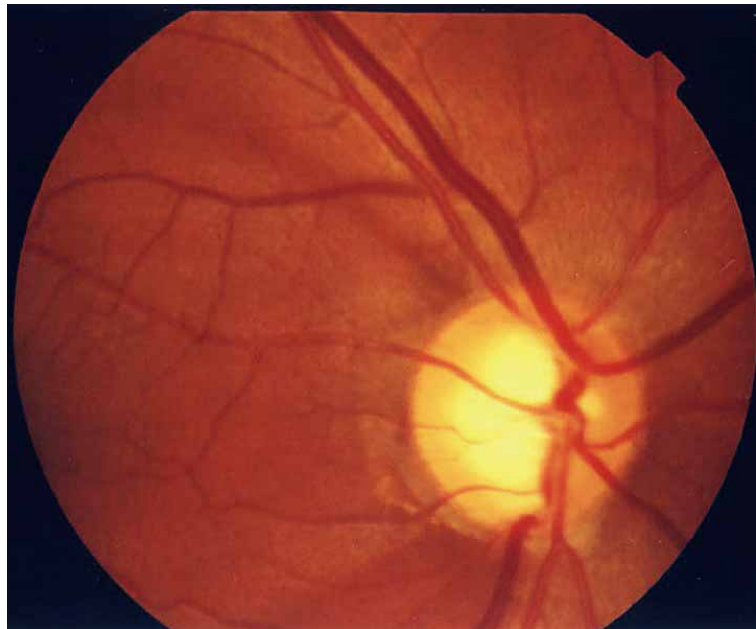

(問題 37)

乳頭拡大写真

図 37C

(問題 37)

(a)



(b)



(c)



(d)



(e)

図 38A



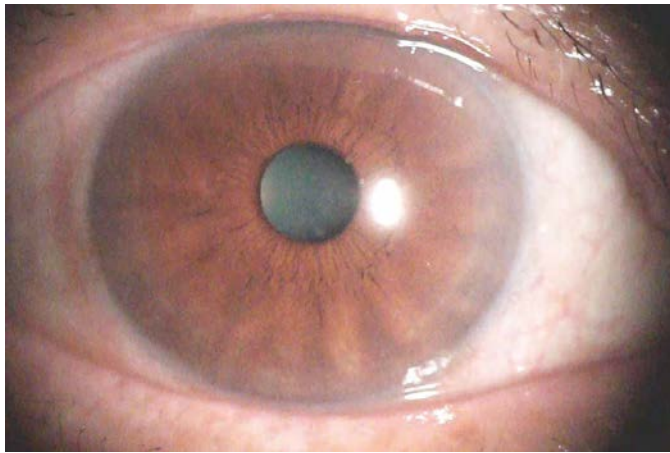

右眼

(問題 38)
図 38C



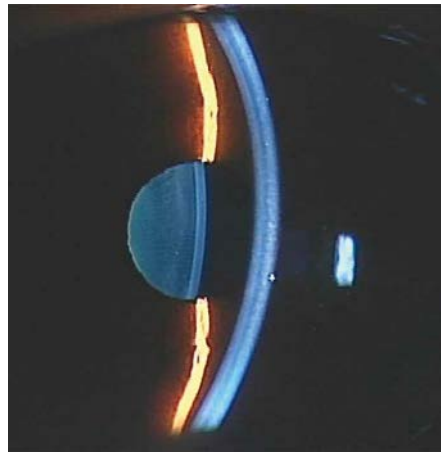

右眼

図 38B



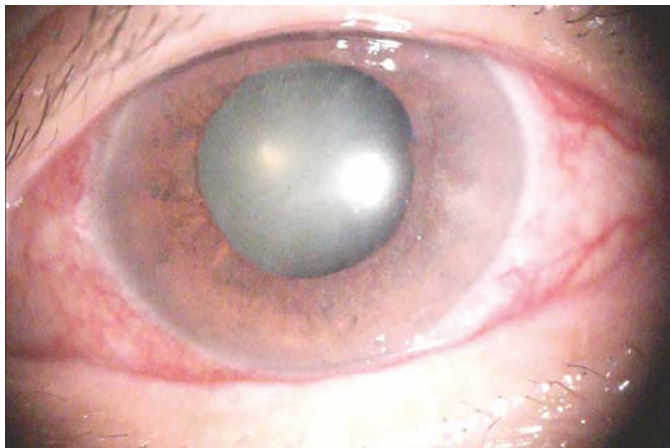

左眼

図 38D



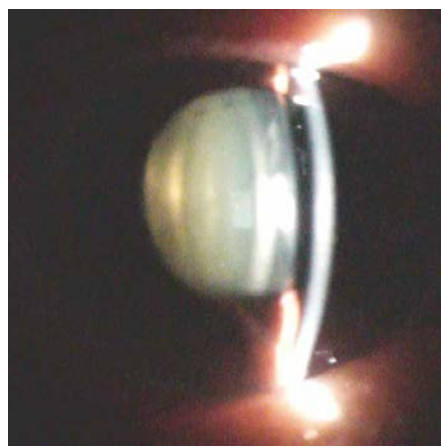

左眼

図 39



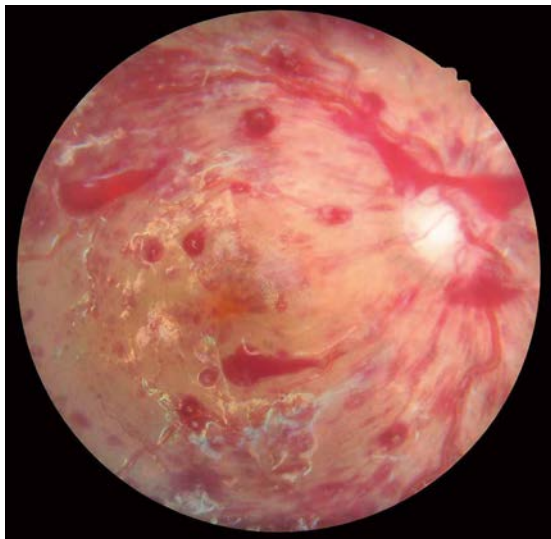

右眼

(問題 39)



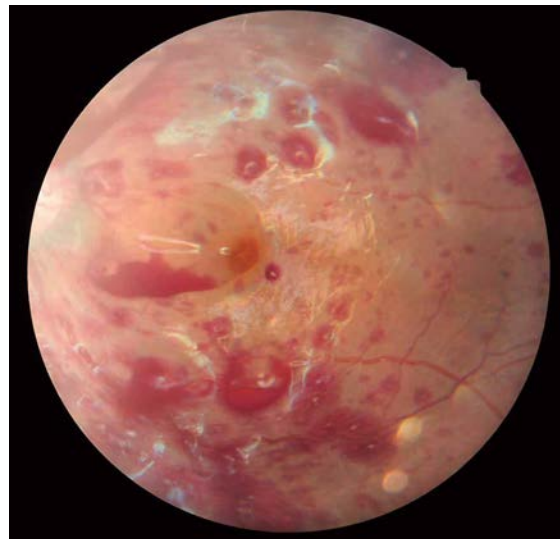

左眼

図 40A



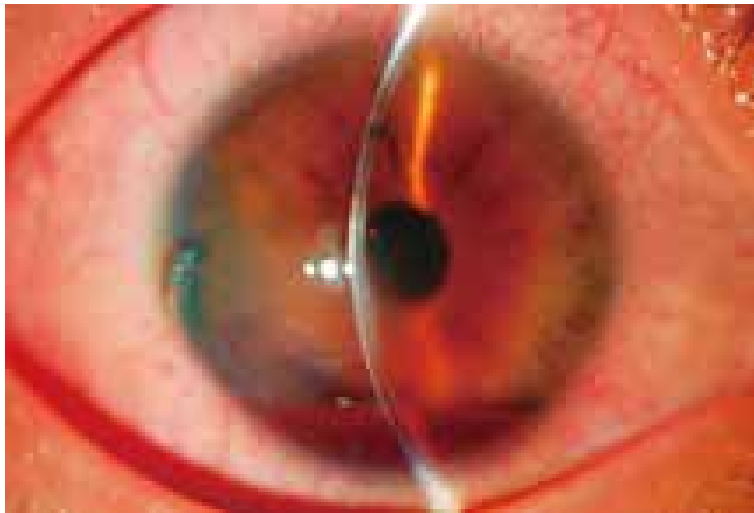

(問題 40)

図 40B



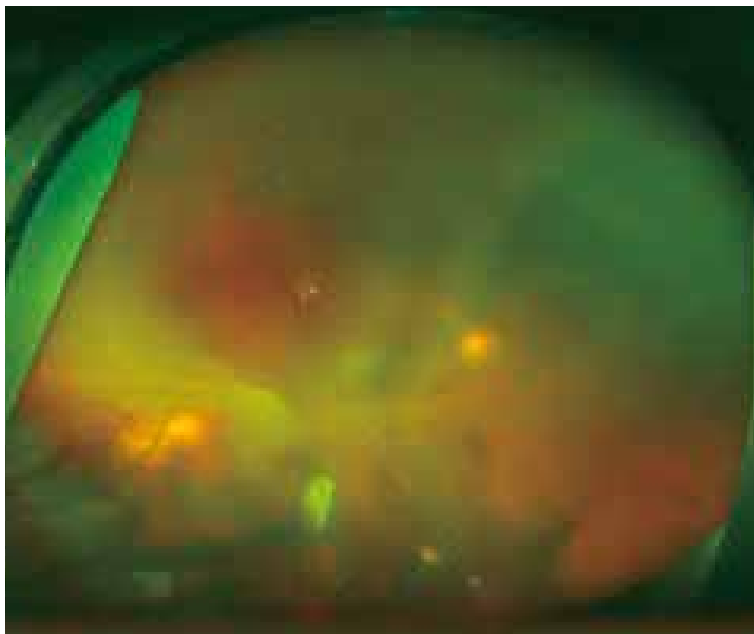

(問題 40)

図 41

(問題 41)

①



②



③



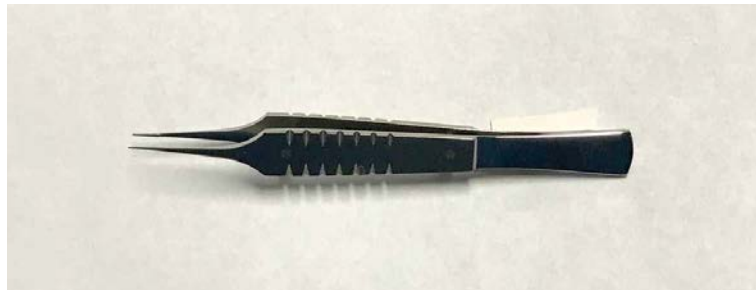

④



⑤

図 42



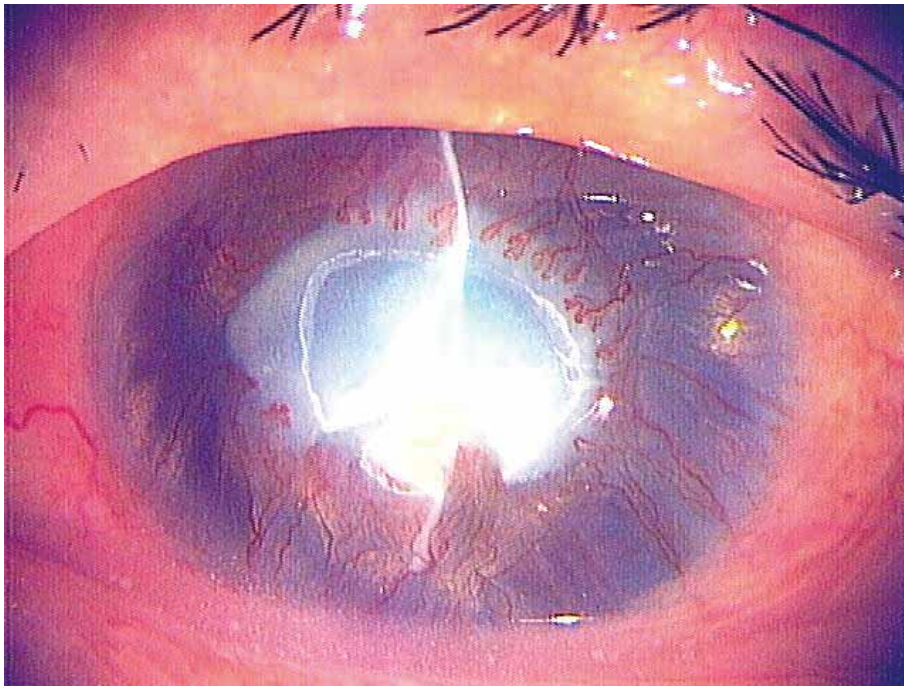

(問題 42)

図 43



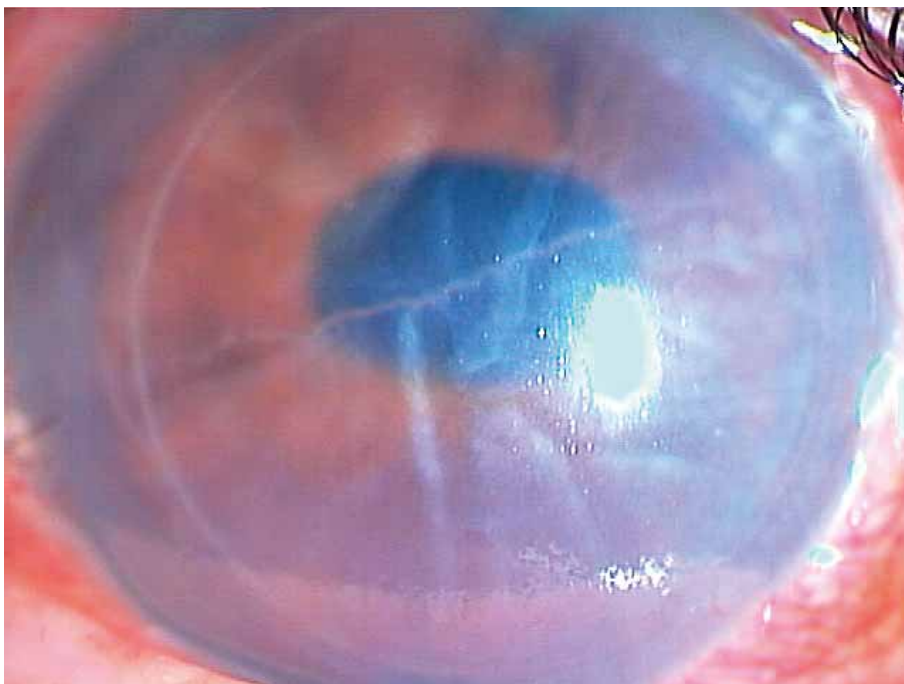

(問題 43)

図 44 (問題 44)

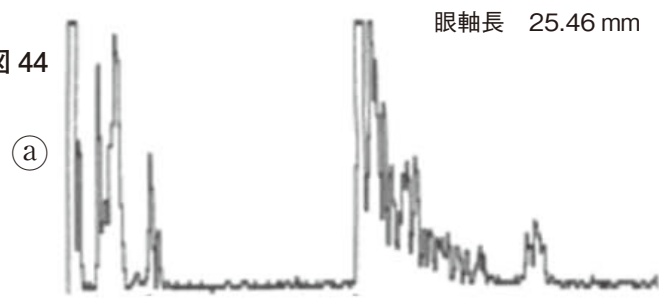

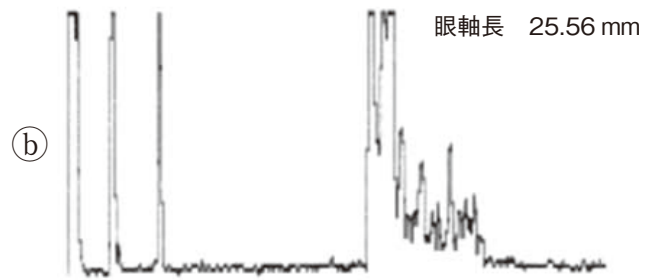

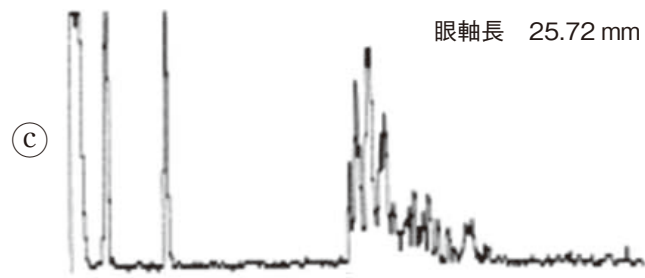

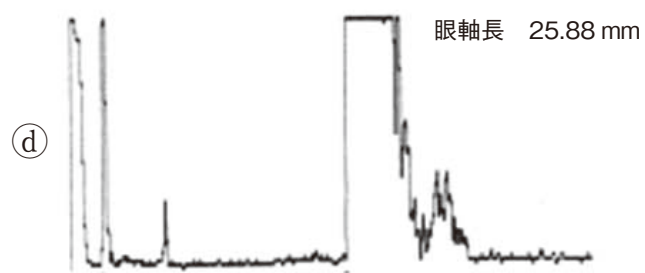

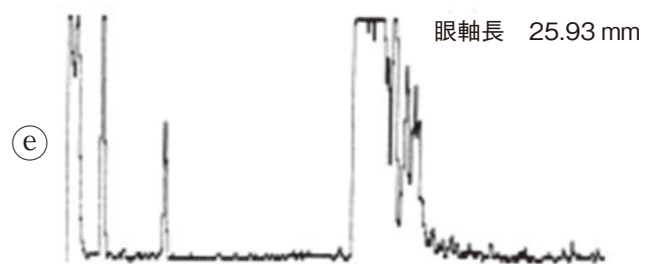

図 45A

(問題 45)

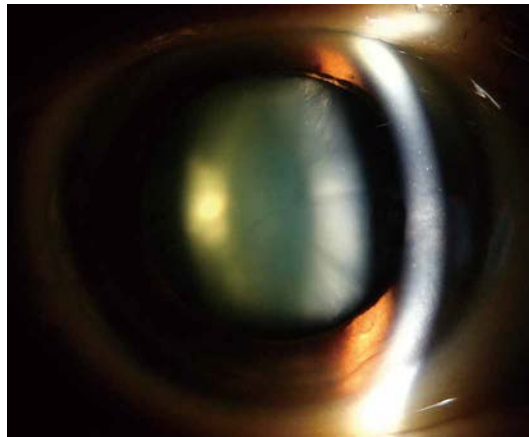

図 45B

(問題 45)



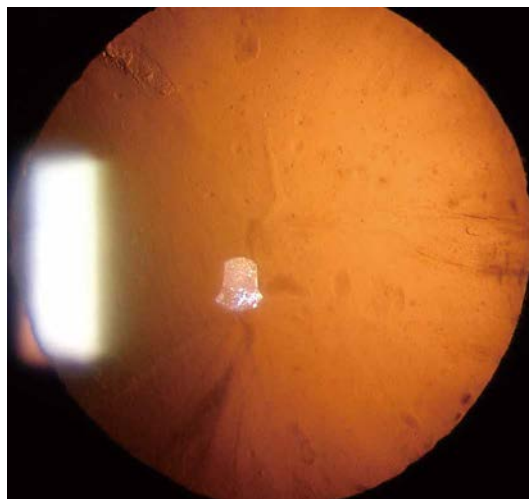

徹照法

図 45C

(問題 45)



鏡面反射法

図 46



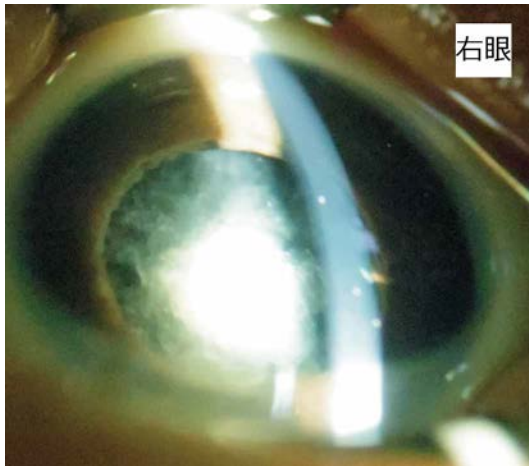

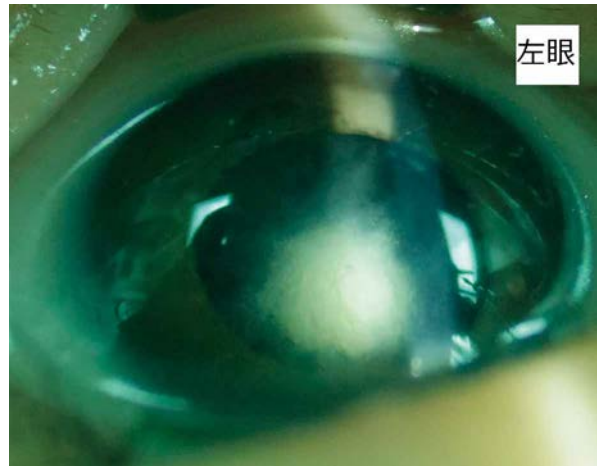

(問題 46)

図 47

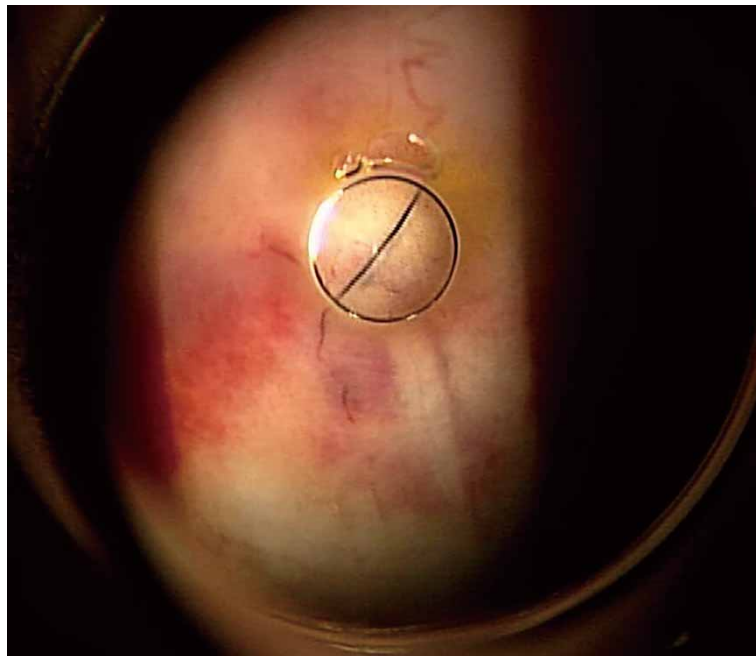

図 48



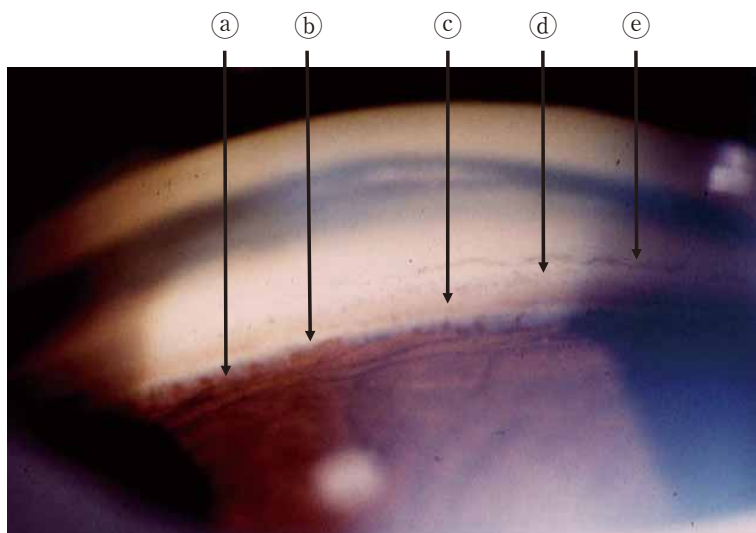

(問題 48)

図 49



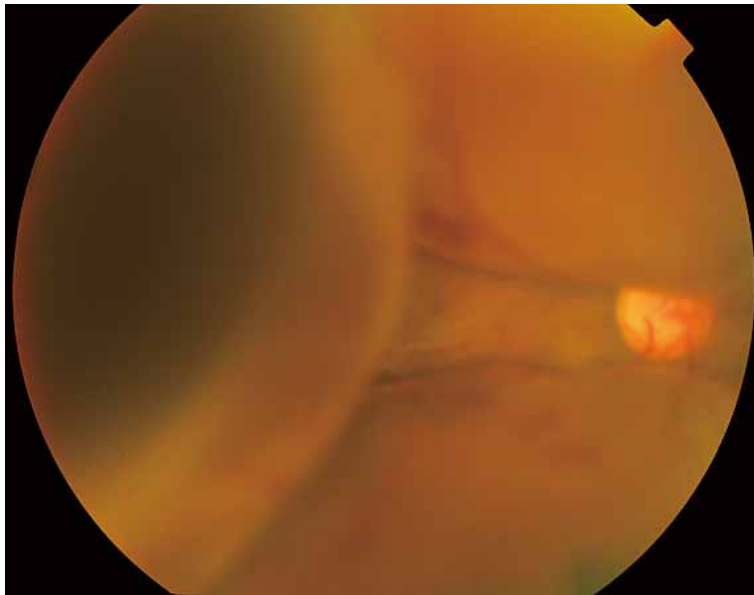

(問題 49)

図 50A



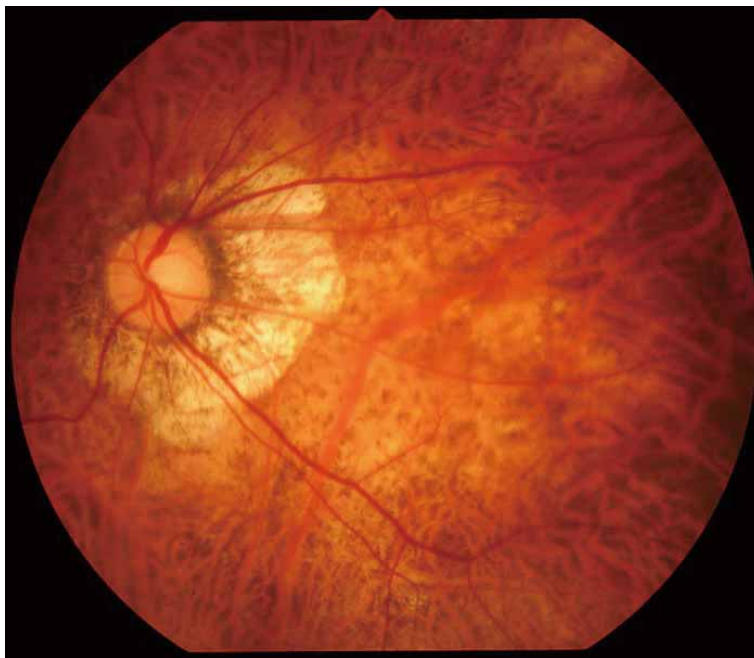

(問題 50)

図 50B



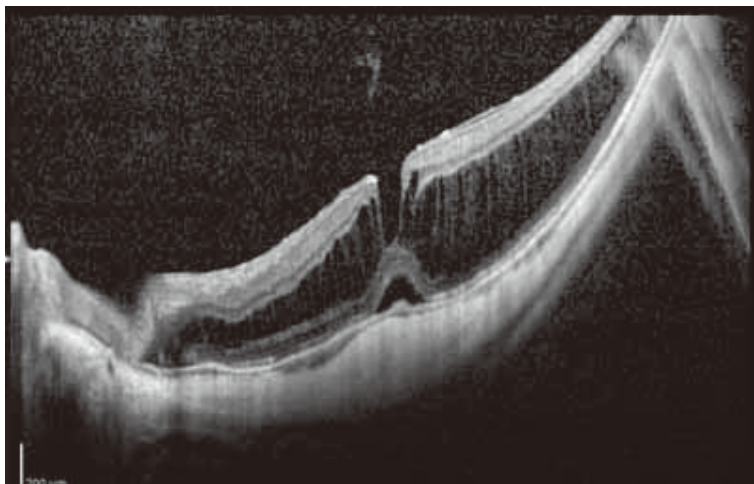

(問題 50)