図 1A



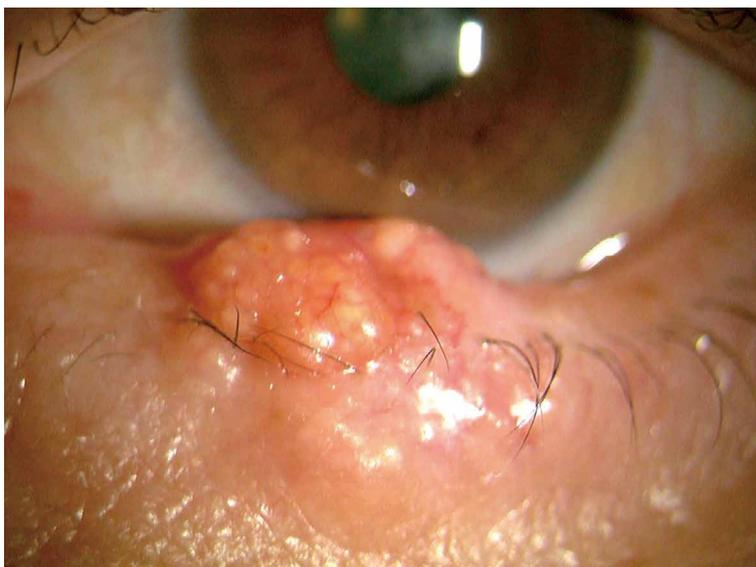

(問題 1)

図 1B
(H-E 染色)



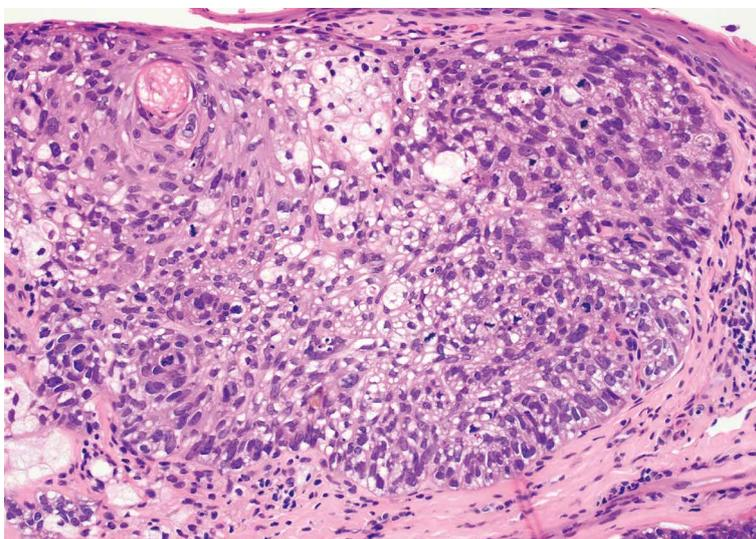

(問題 1)

図 2A

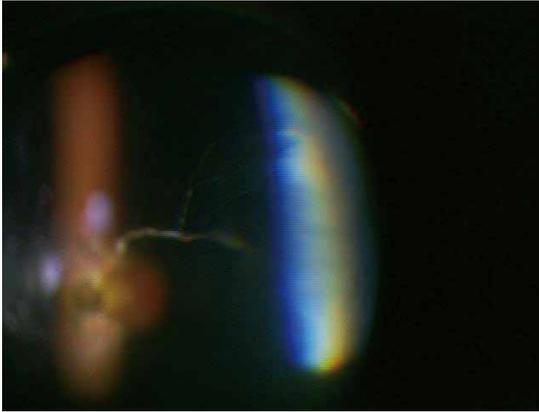

図 2B



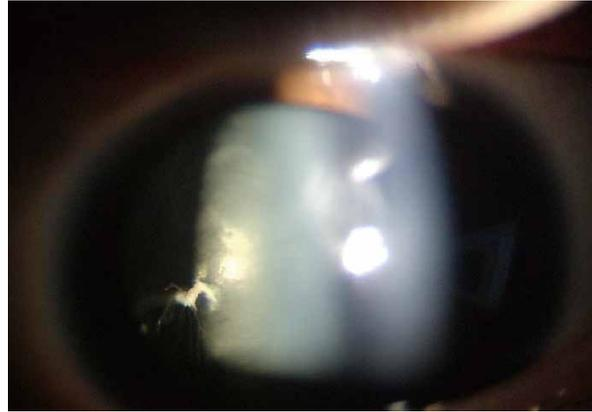

(問題 2)

図 2C



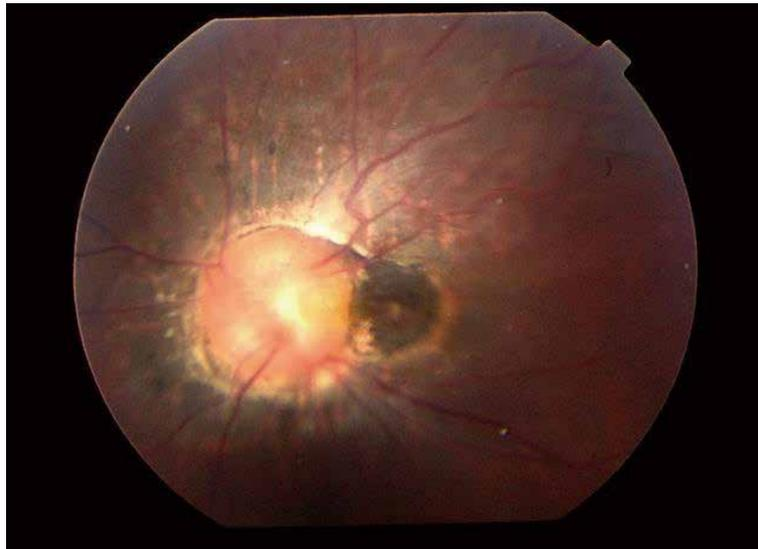

(問題 2)

図 3



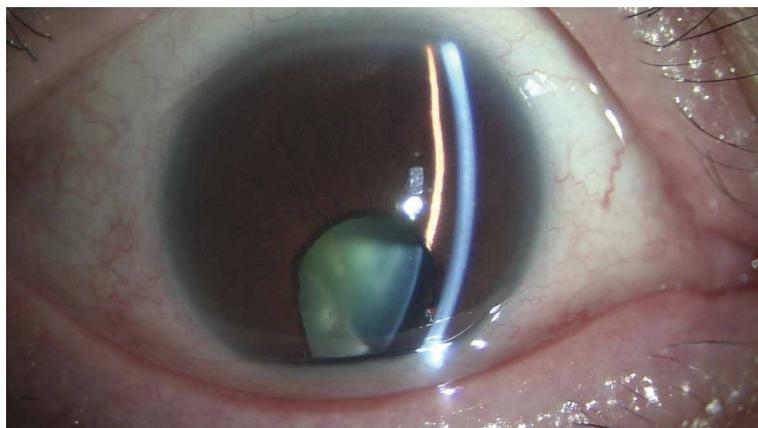

(問題 3)

図 4A

(問題 4)



図 4B
(H-E 染色)

(問題 4)



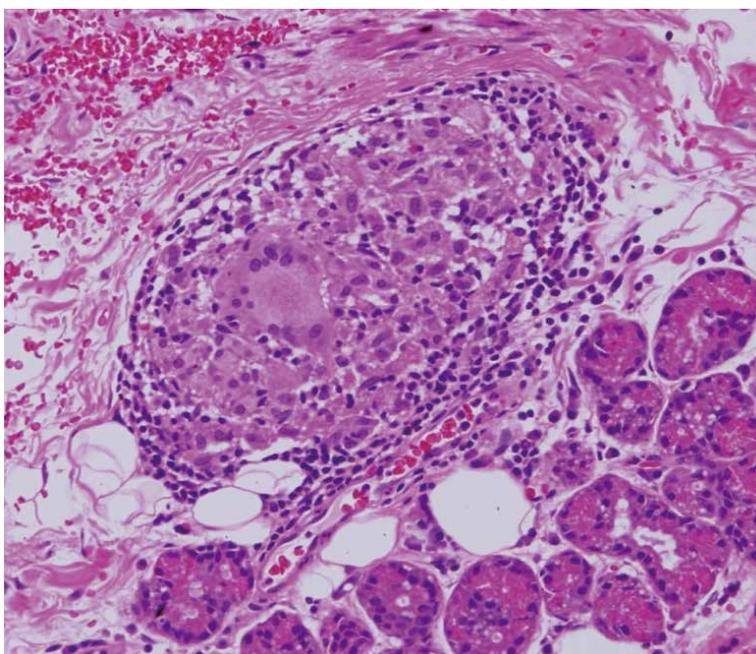

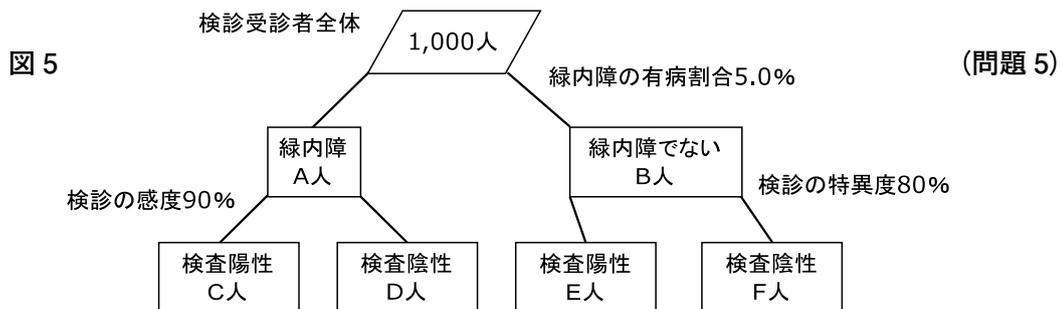

図 6A

(問題 6)

CT



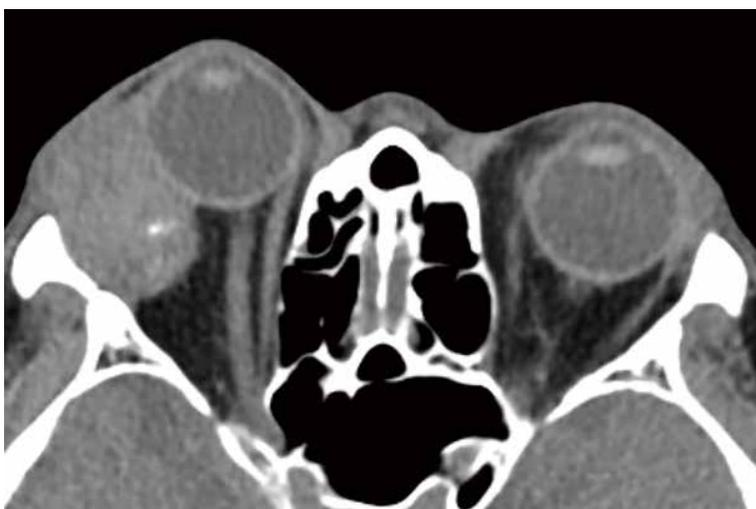

図 6B

(問題 6)

MRI



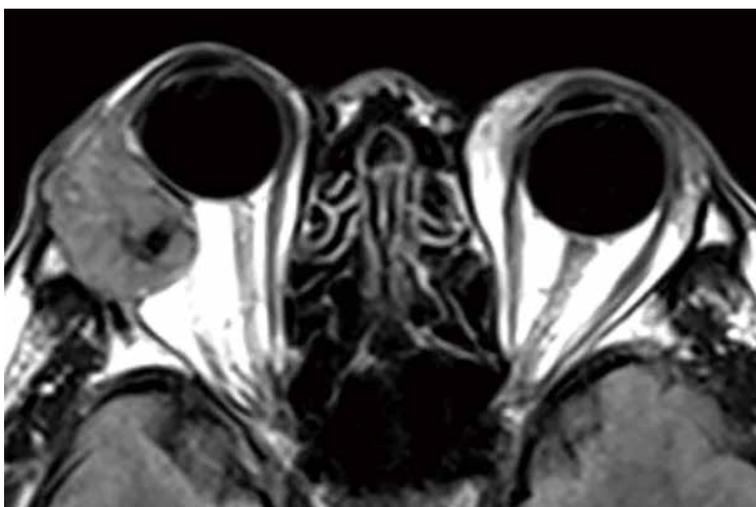

図7

(問題7)

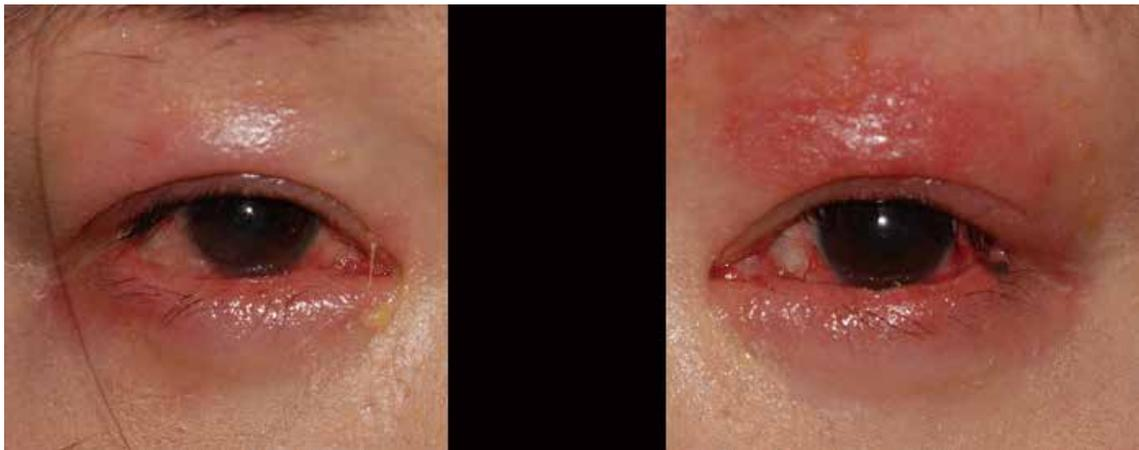

図8A

(問題8)



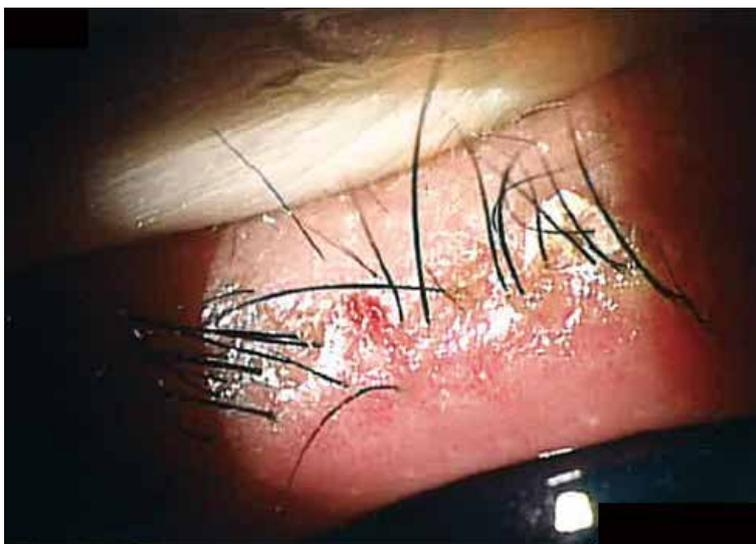

図8B

(問題8)

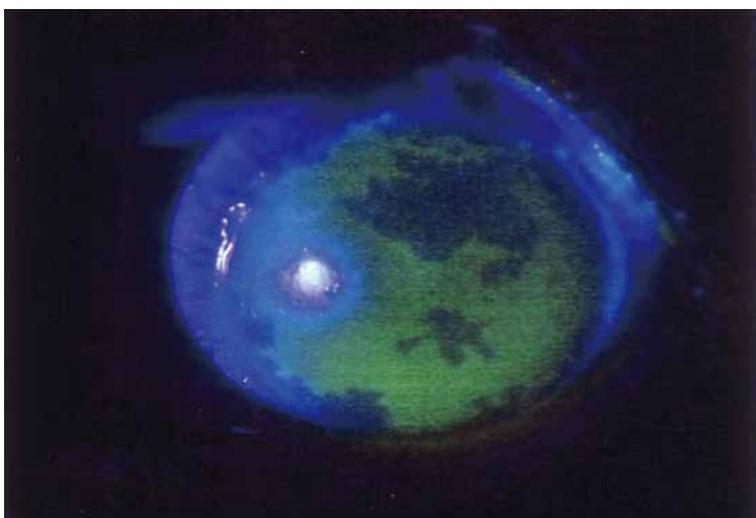

図 9



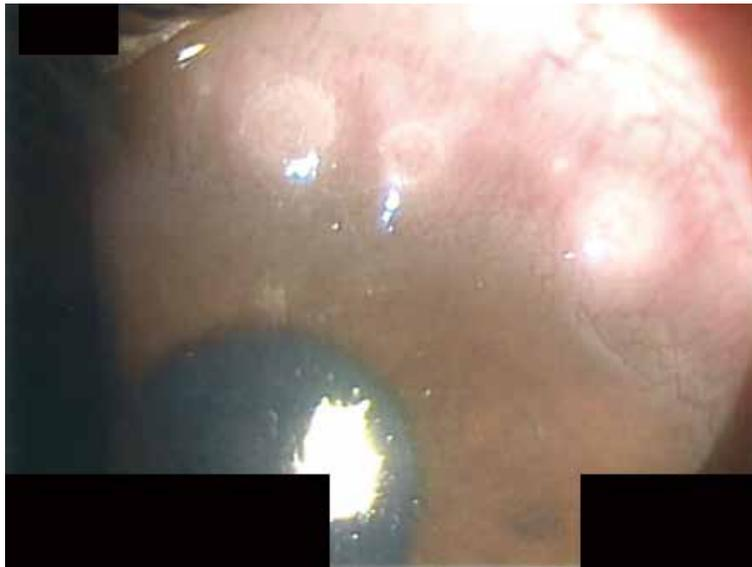

(問題 9)

図 10A



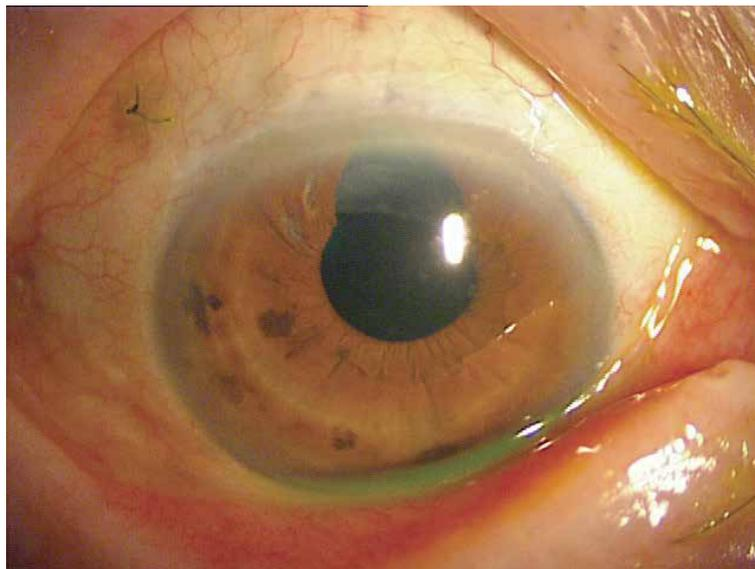

(問題 10)

図 10B



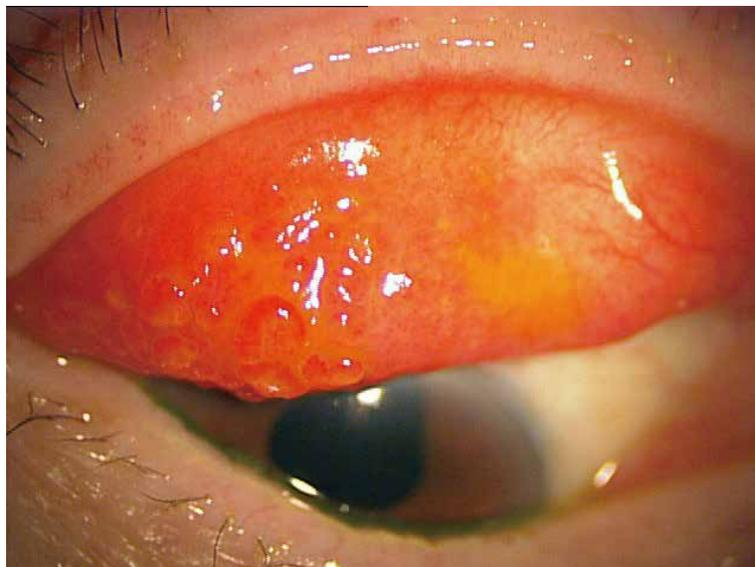

(問題 10)

図 11



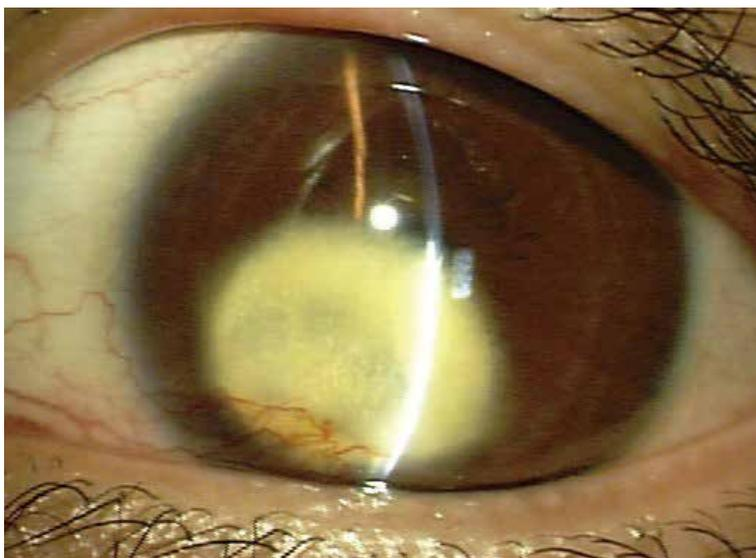

(問題 11)

図 12A



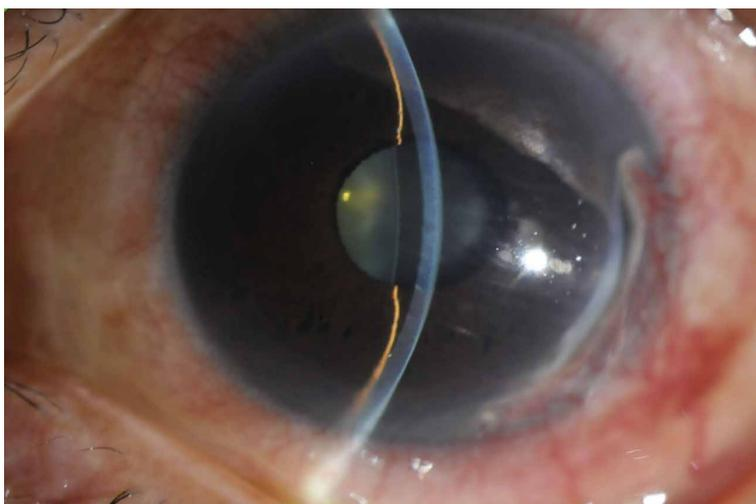

(問題 12)

図 12B



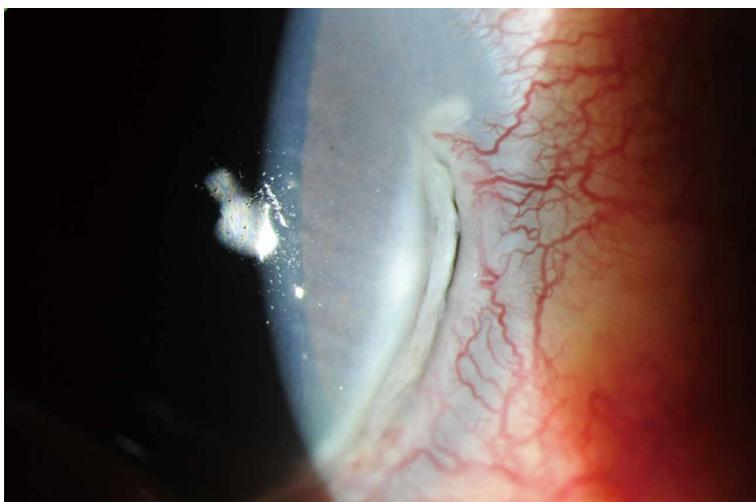

(問題 12)

図 13A



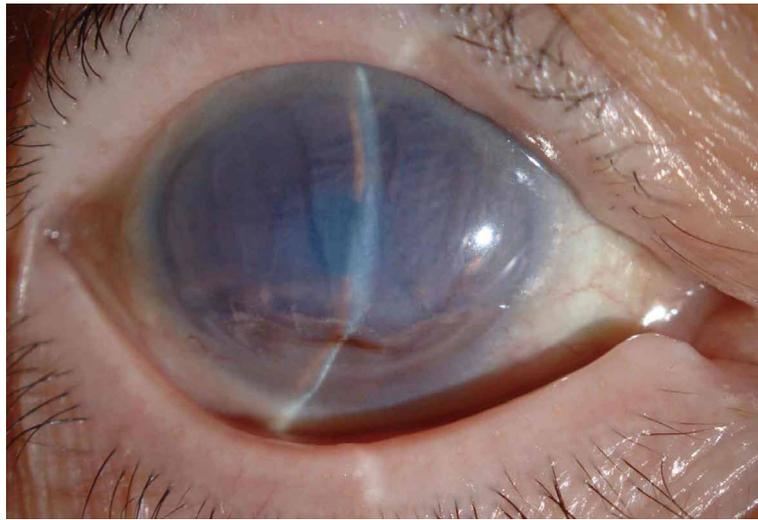

(問題 13)

図 13B



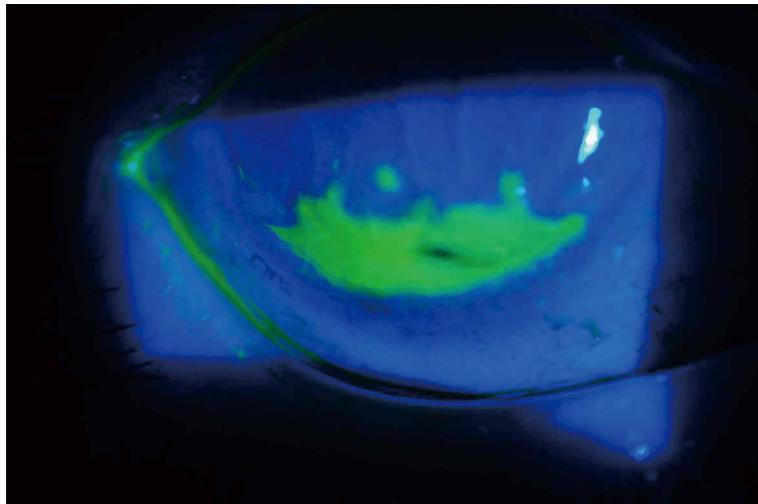

(問題 13)

図 14



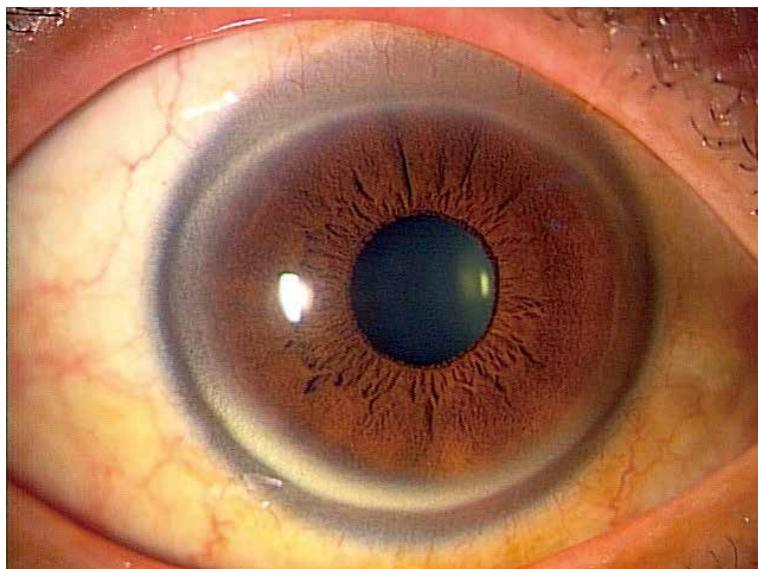

(問題 14)

図 15A



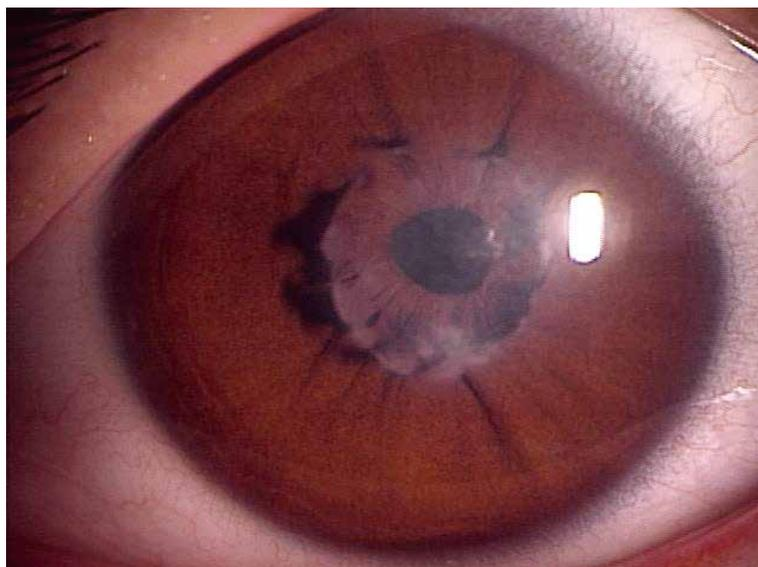

(問題 15)

図 15B



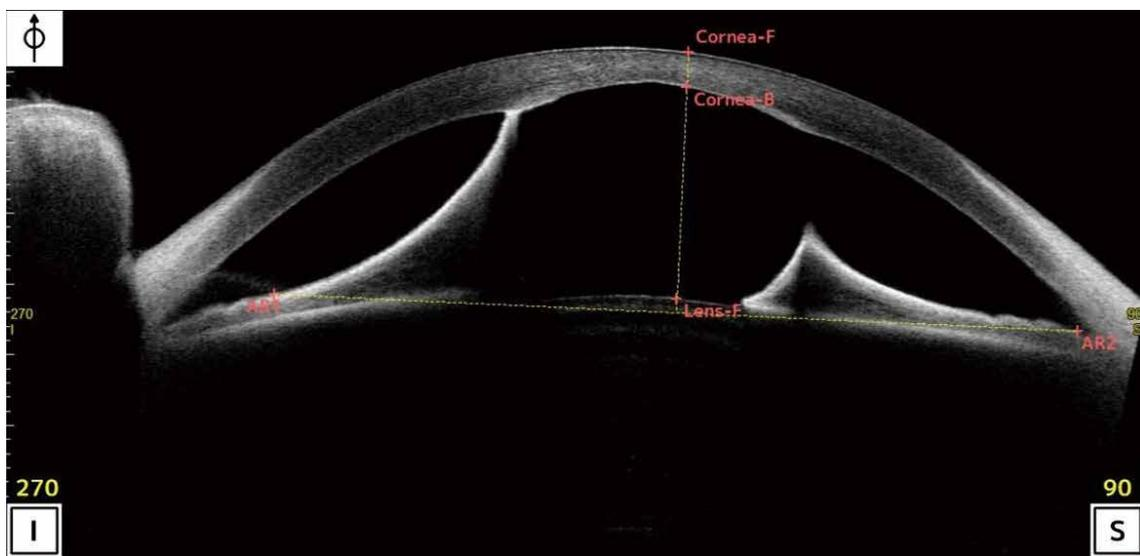

(問題 15)

図 16A



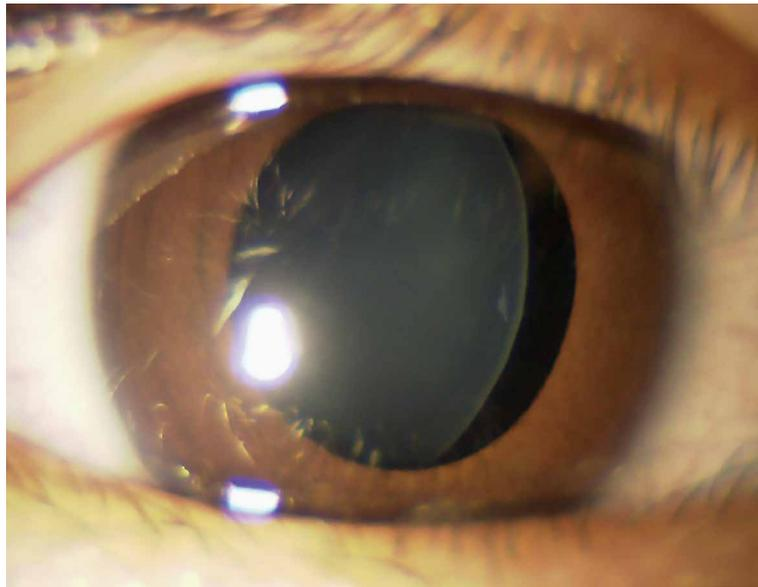

(問題 16)

図 16B



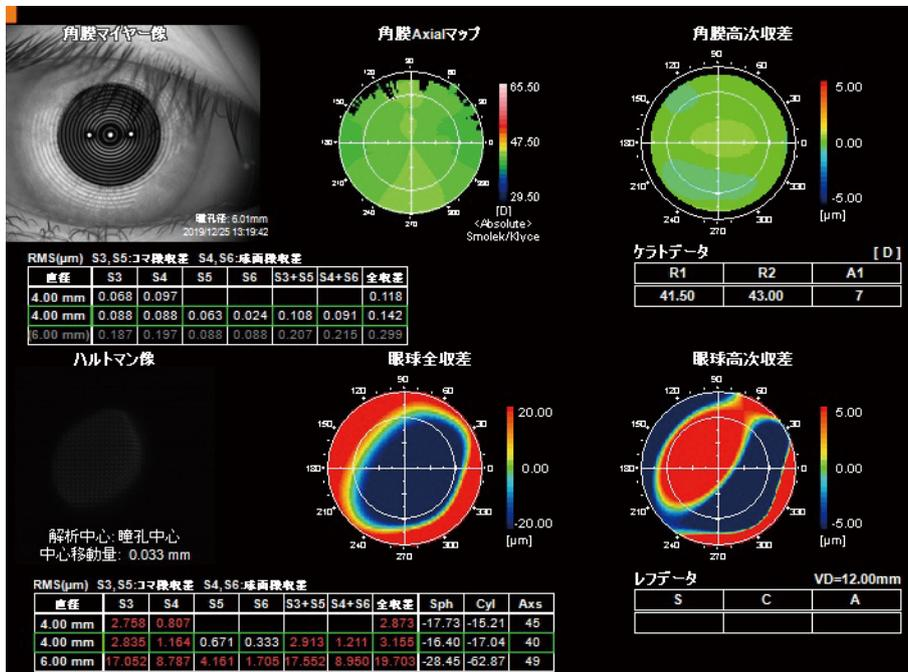

(問題 16)

図 17

右眼

左眼

(問題 17)

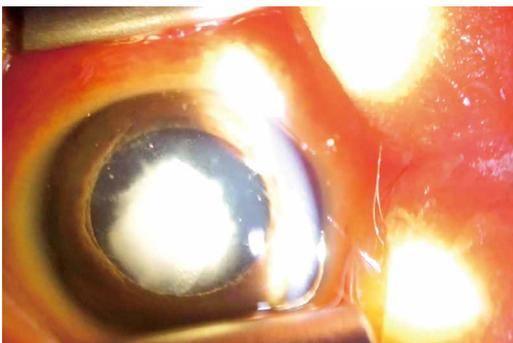

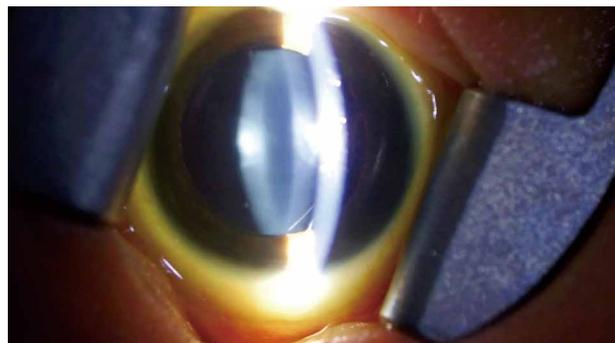

図 18A



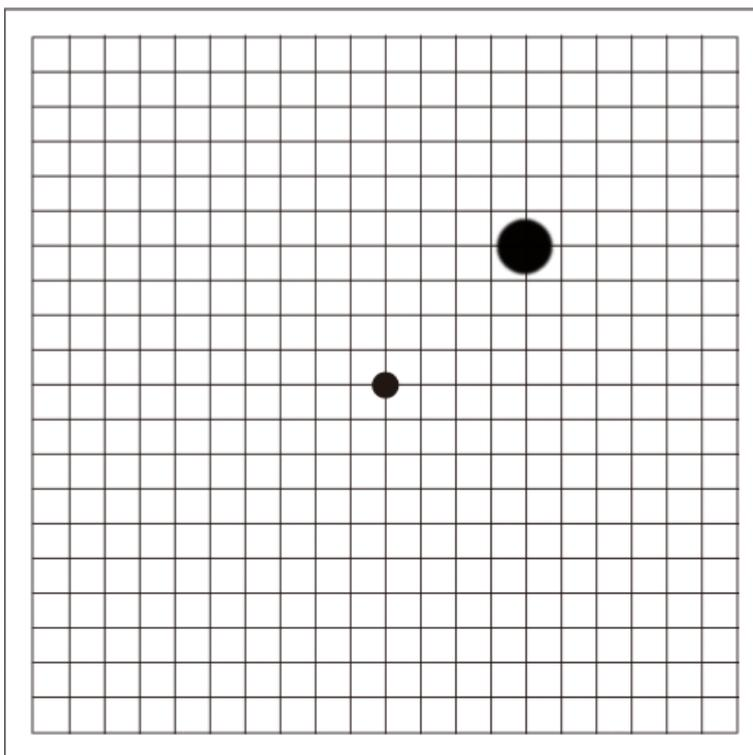

(問題 18)

図 18B



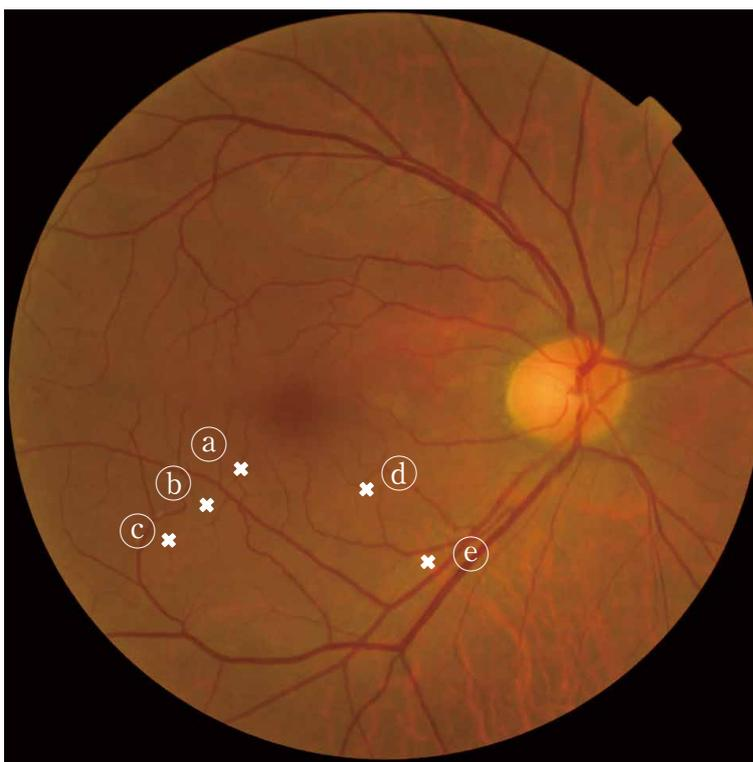

(問題 18)

図 19A



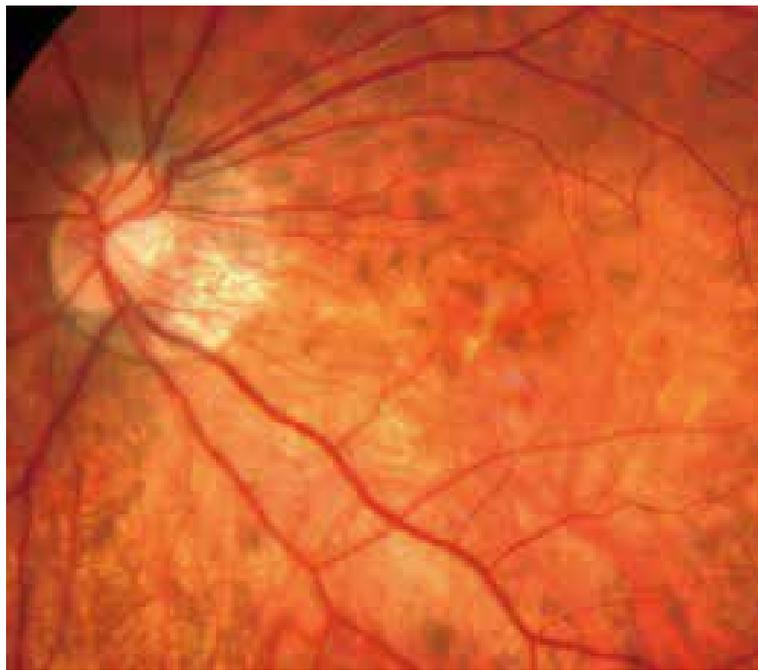

(問題 19)

図 19B



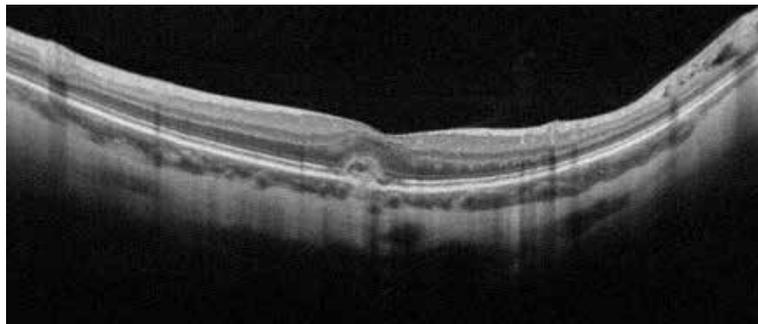

(問題 19)

図 19C

早期

後期

(問題 19)

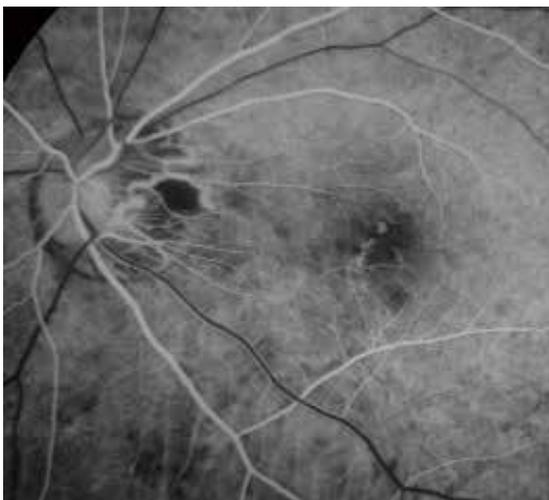

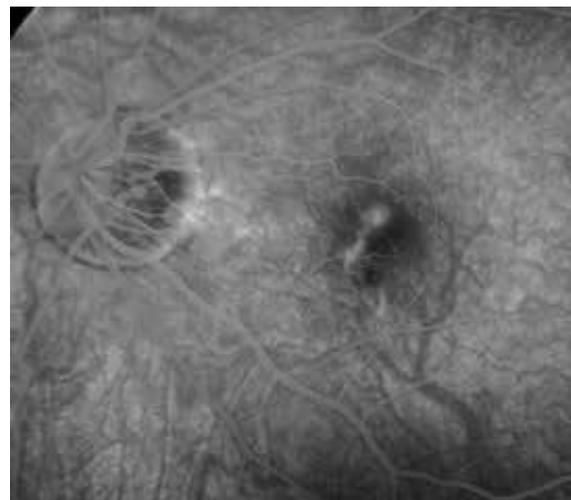

図 20A



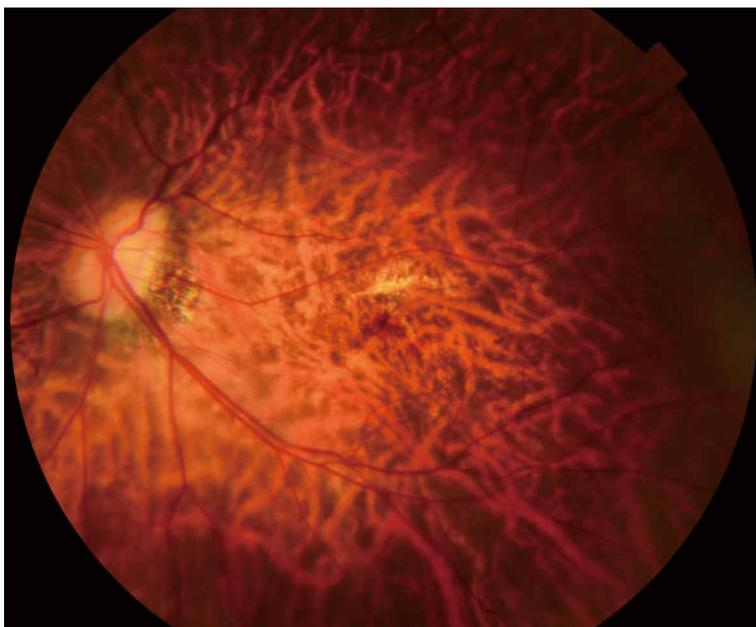

(問題 20)

図 20B



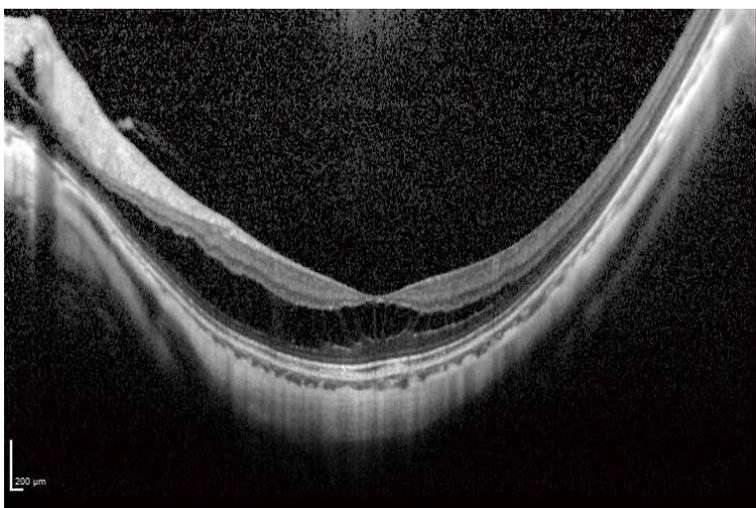

(問題 20)

図 21A 右眼



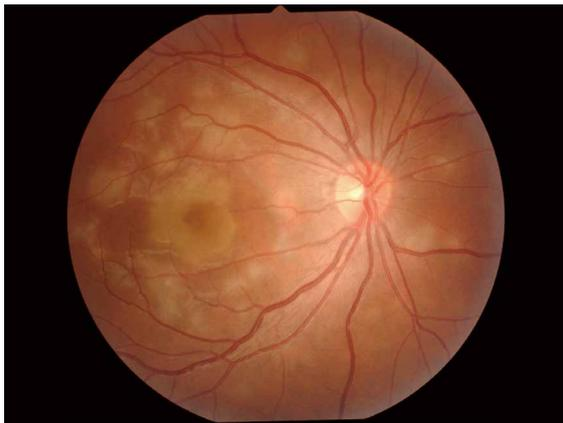

左眼 (問題 21)



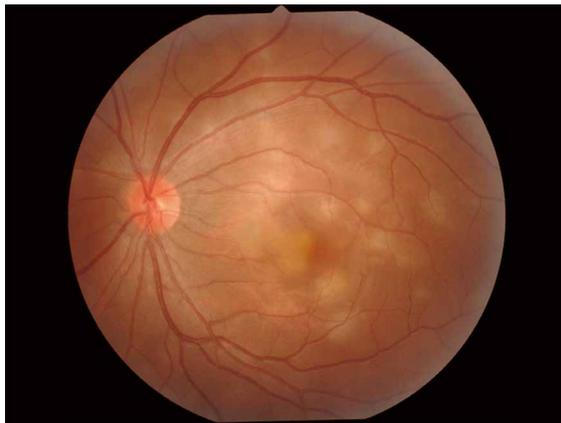

図 21B



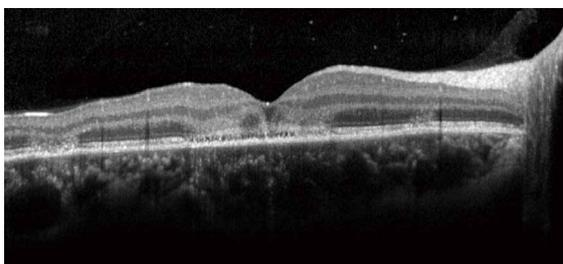

(問題 21)

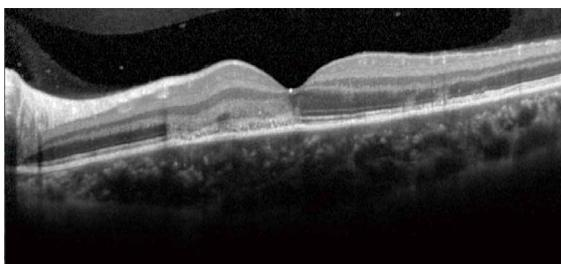

図 21C



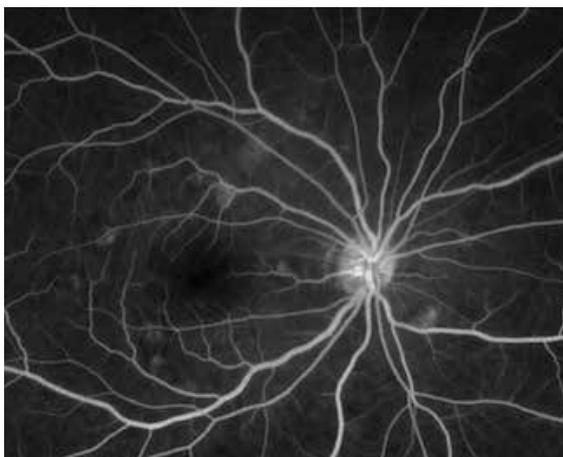

(問題 21)



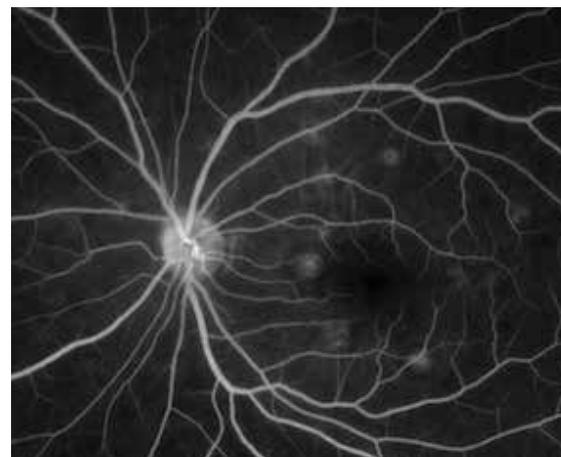

早期



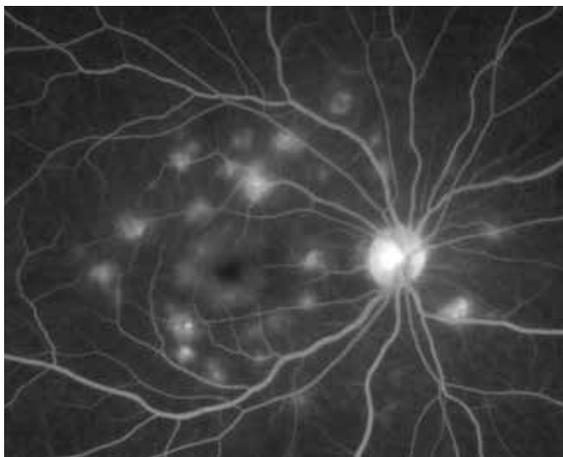

後期

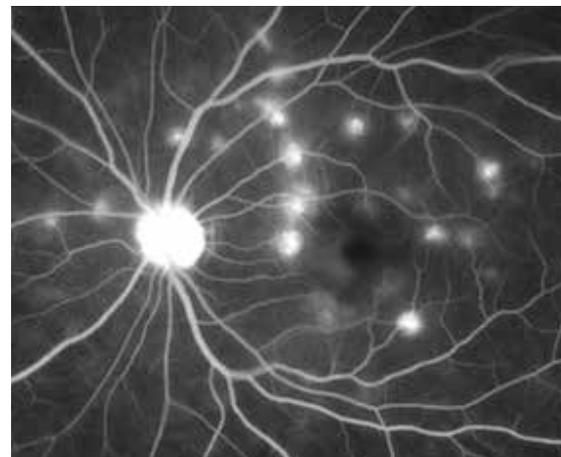

図 22A



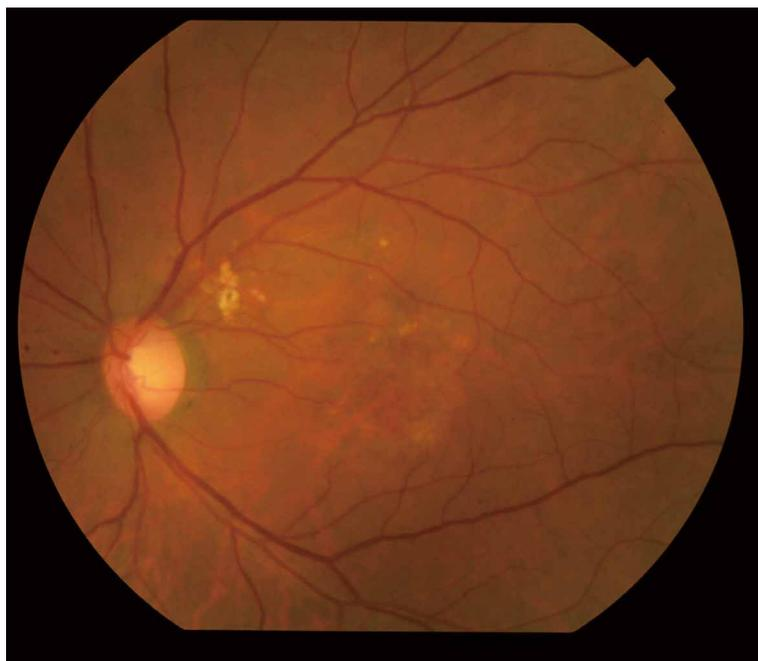

(問題 22)

図 22B



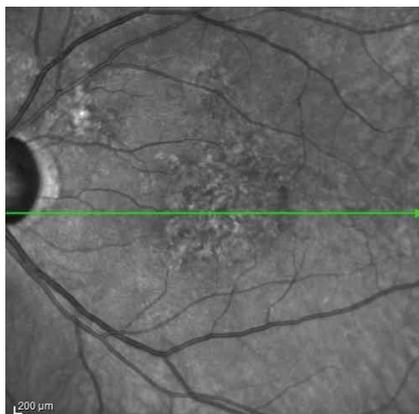

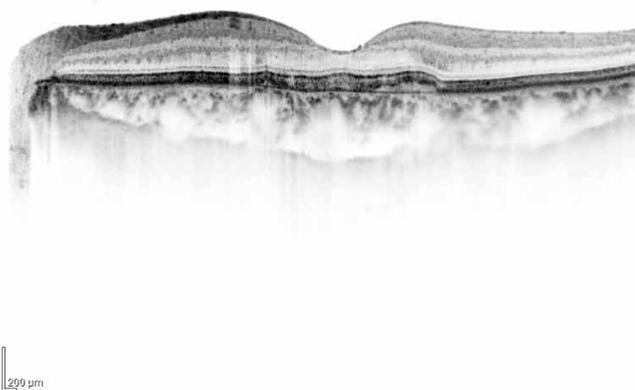

(問題 22)

図 22C



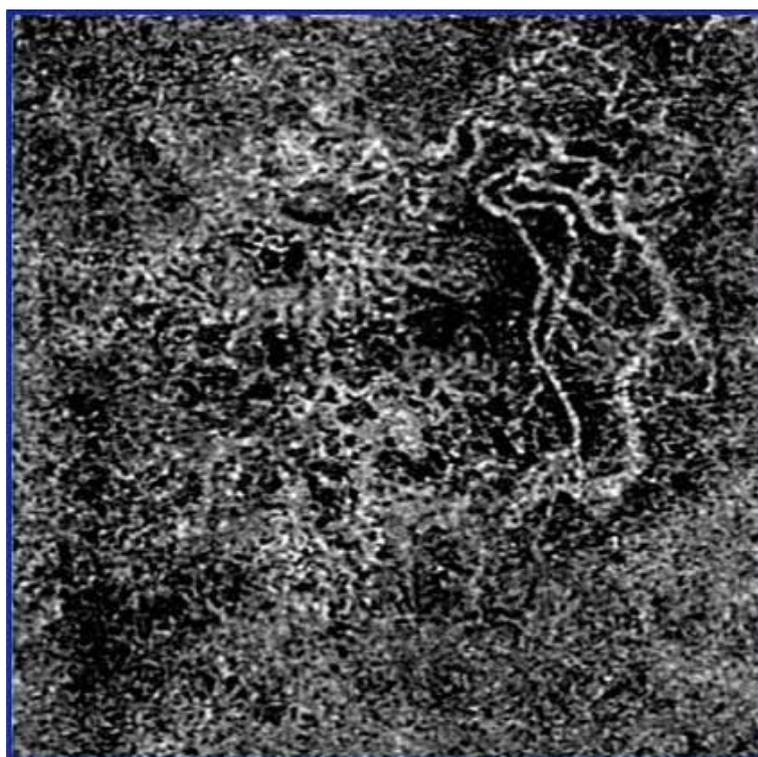

(問題 22)

図 23A



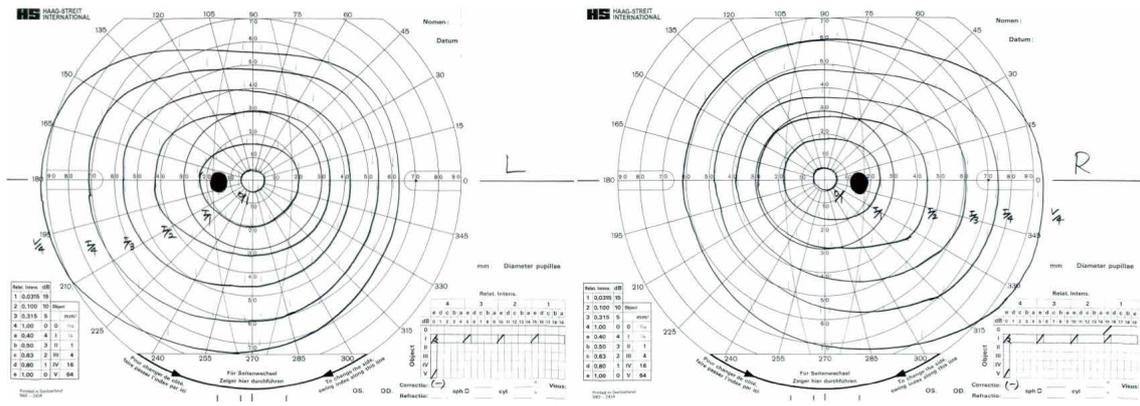

(問題 23)

図 23B

フラッシュERG
 日付: _____
 患者: _____
 年齢: _____ 性別: 男/女
 暗順応時間: _____ 分
 100 μ V/Div
 10mS/Div



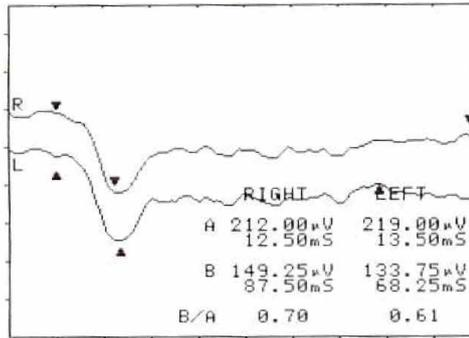

(問題 23)

図 24



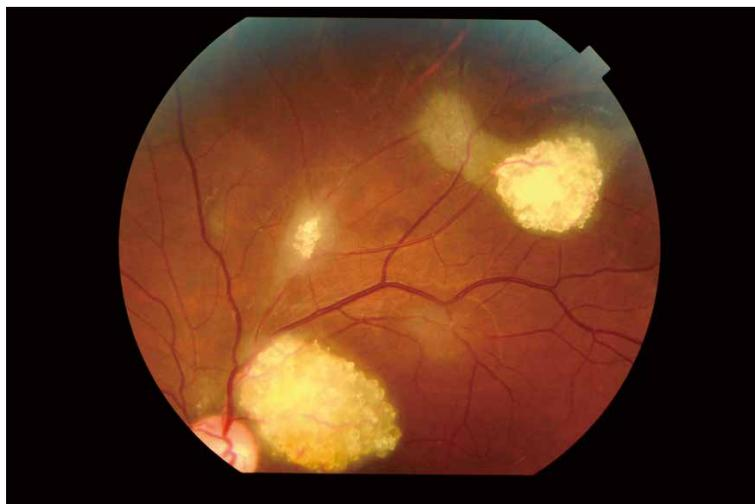

(問題 24)

図 25A

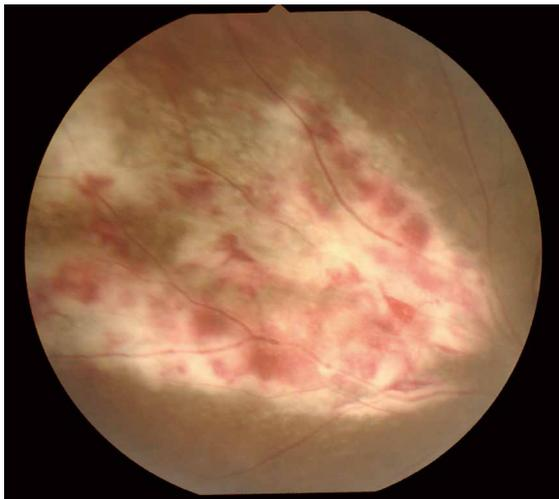

図 25B



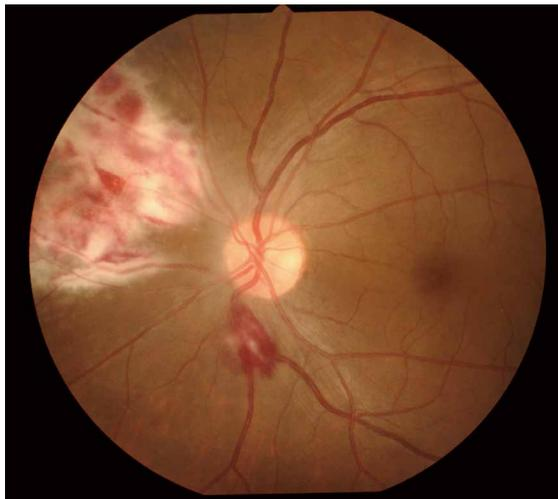

(問題 25)

図 26A



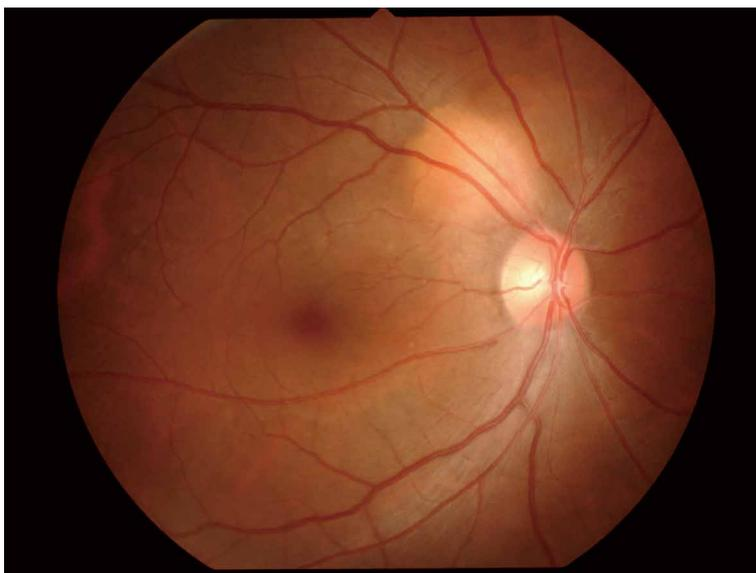

(問題 26)

図 26B

(問題 26)

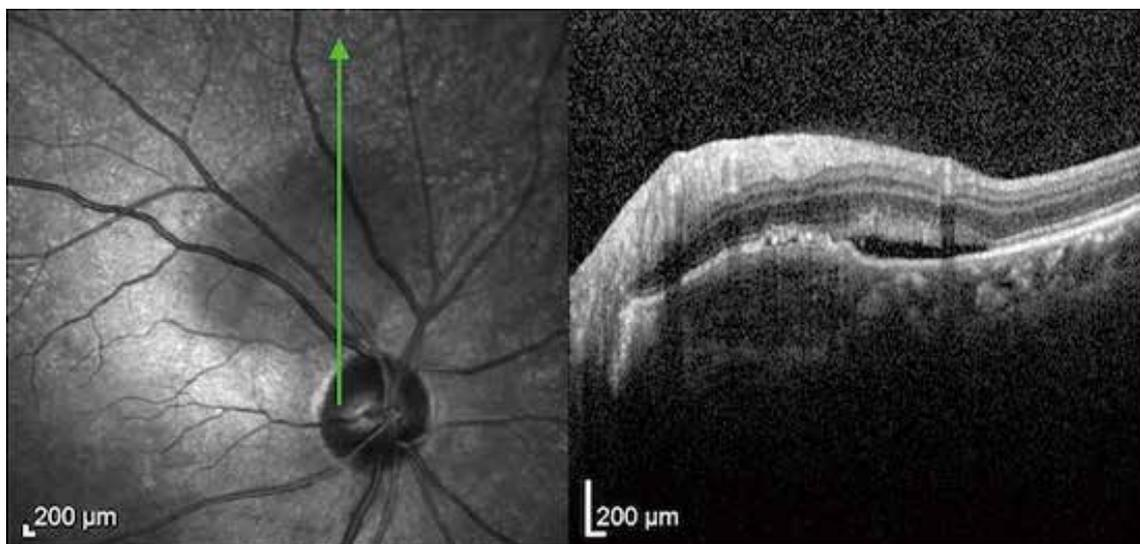

図 26C

図 26D



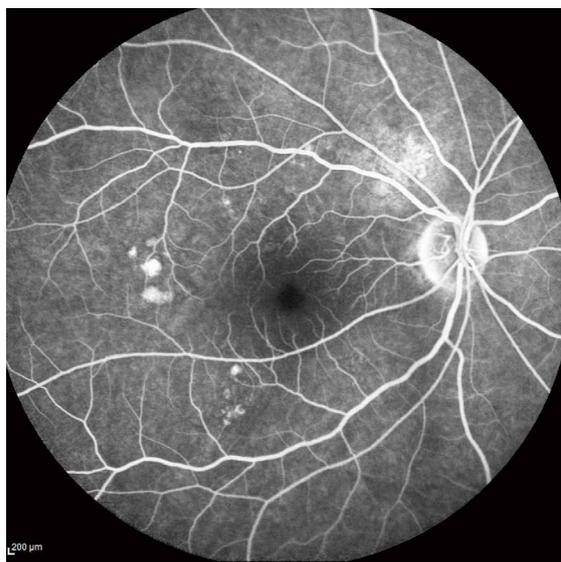

フルオレセイン蛍光眼底造影写真



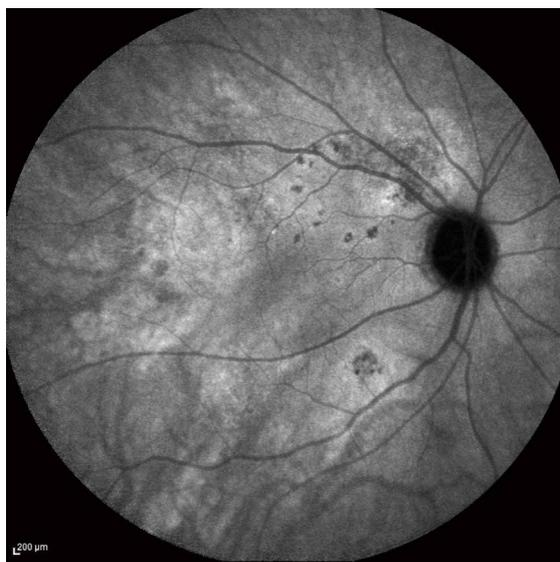

インドシアニングリーン蛍光眼底造影写真

(問題 26)

図 27A



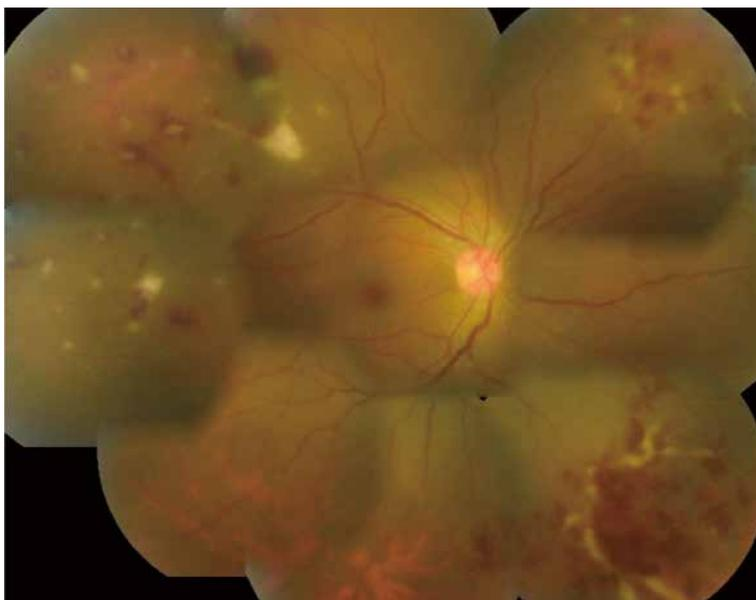

(問題 27)

図 27B



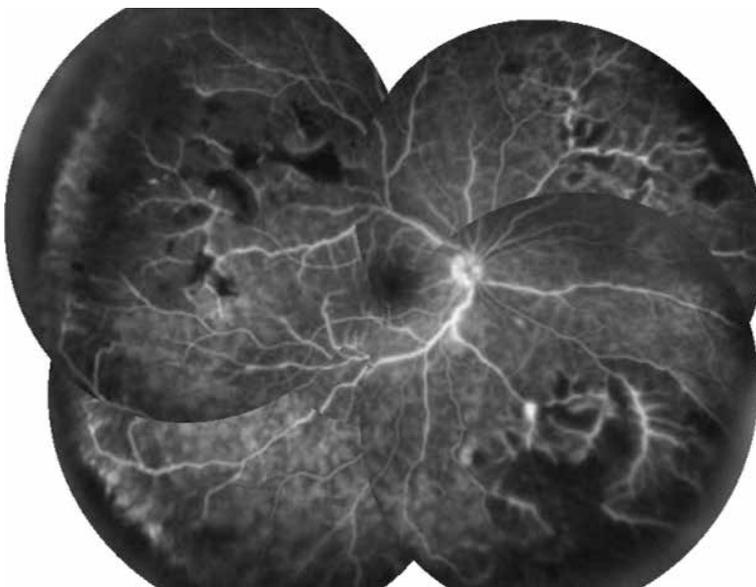

(問題 27)

図 28



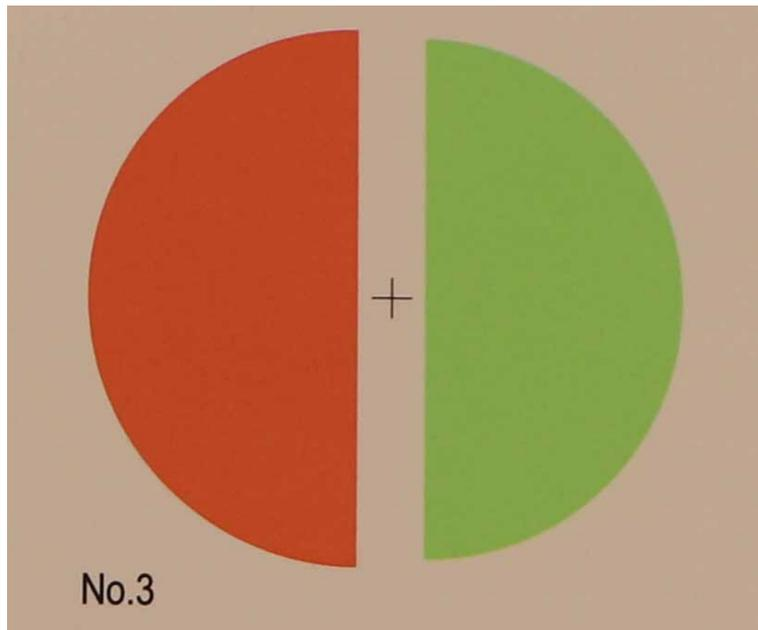

(問題 28)

図 29



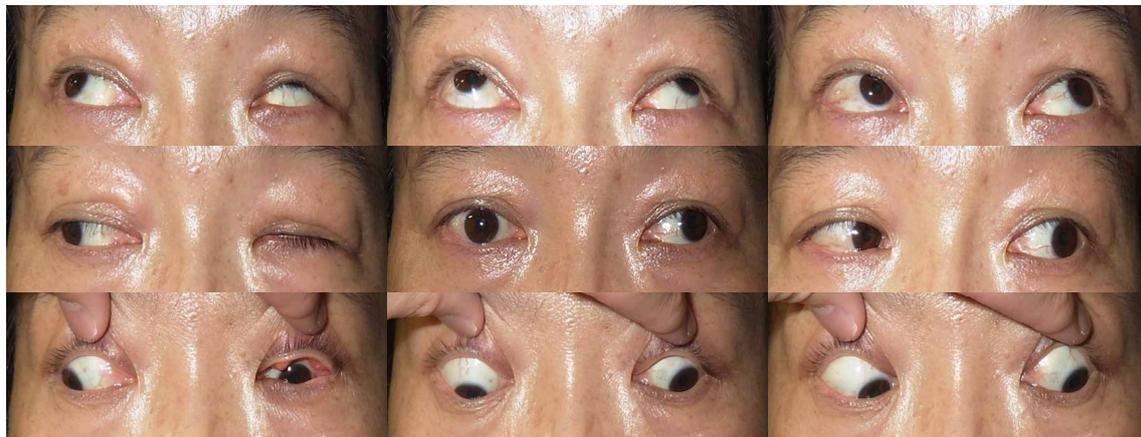

図 30A

(問題 30)



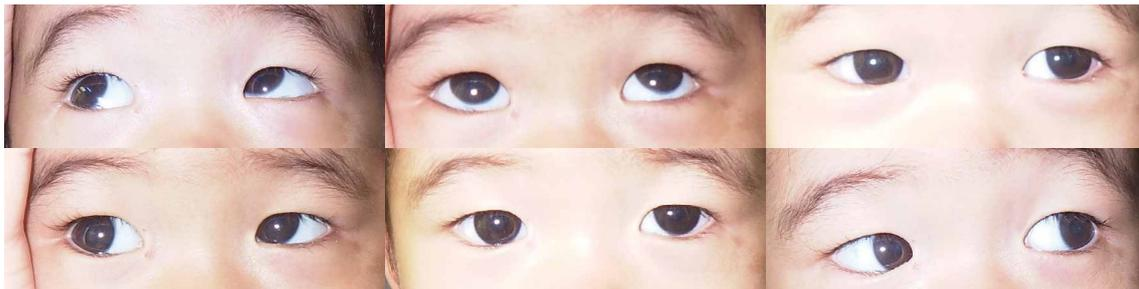

図 30B

(問題 30)



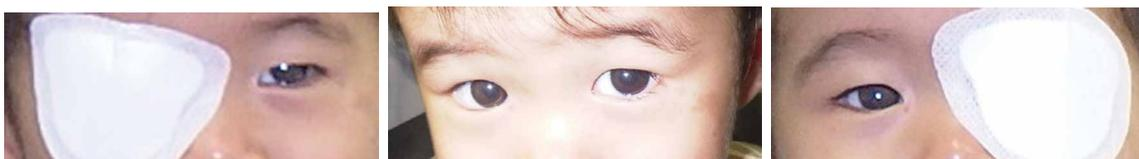

図 31

(問題 31)

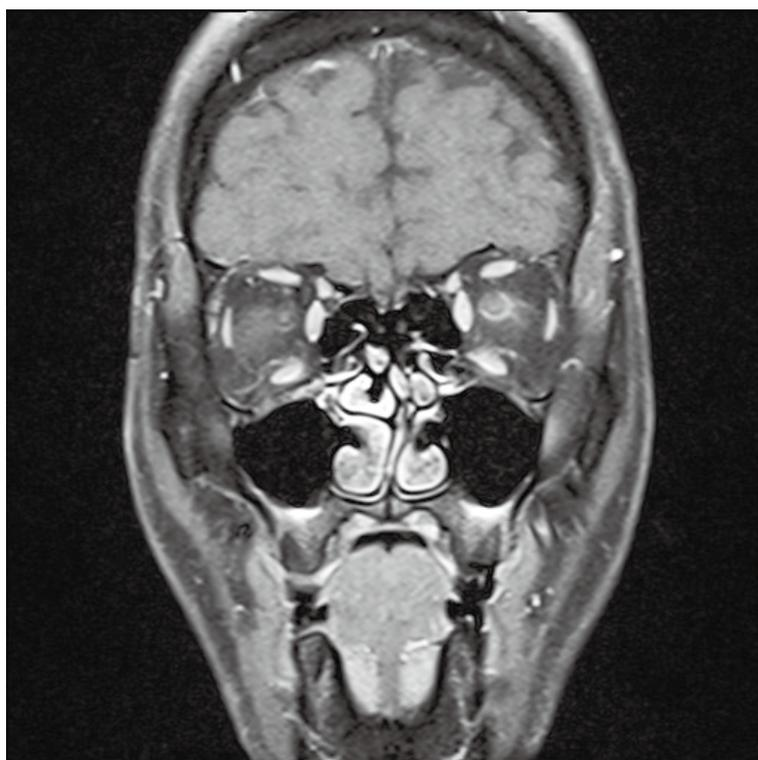

図 32A



(問題 32)

図 32B

(問題 32)

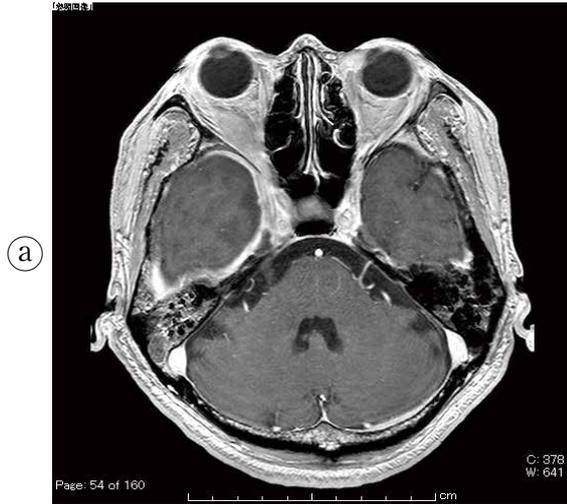

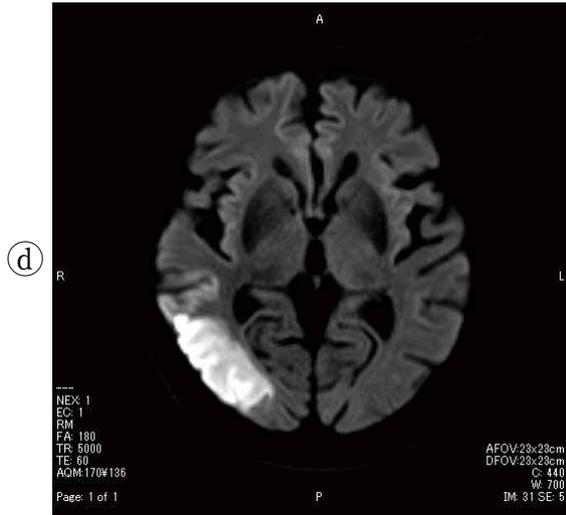

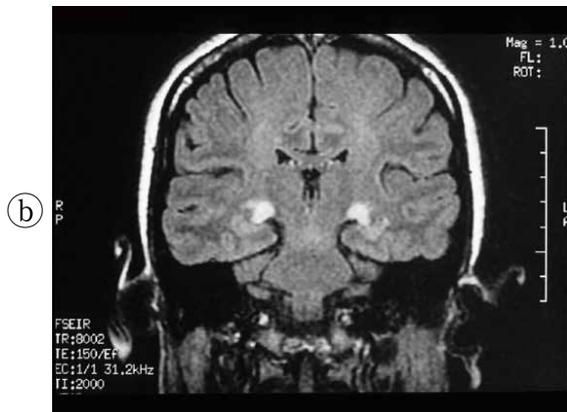

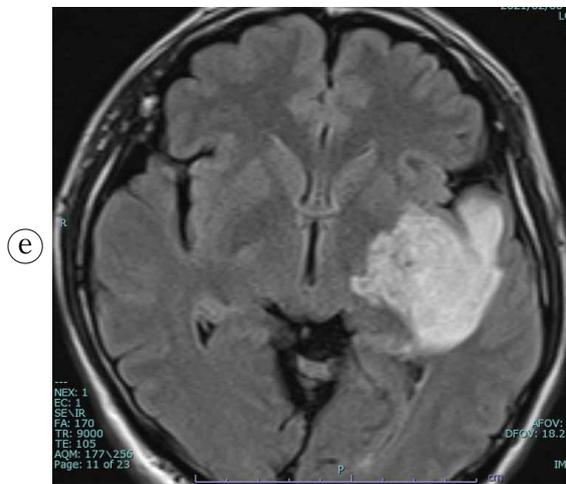

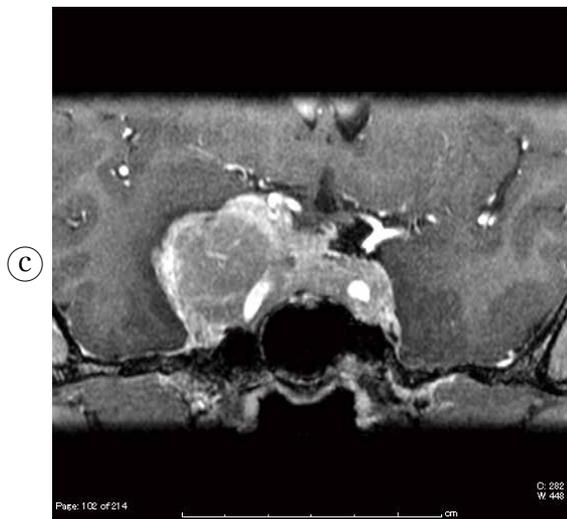

図 33A



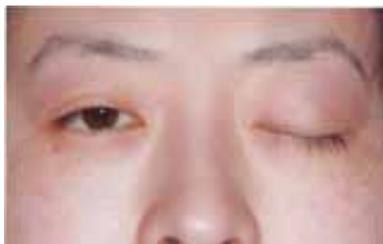

(問題 33)

図 33B

(問題 33)



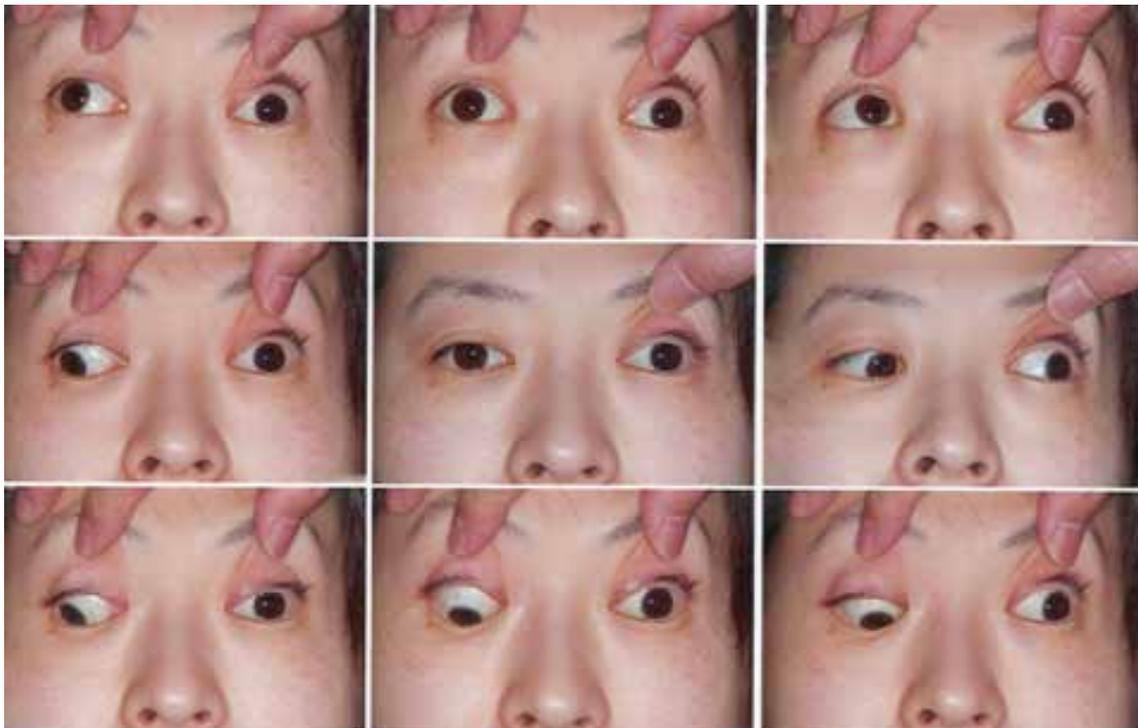

図 33C

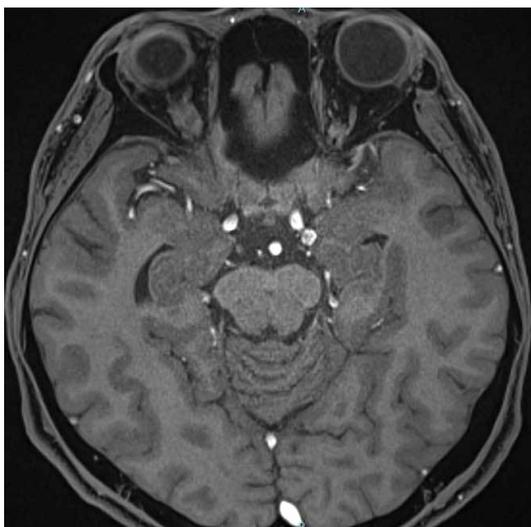

図 33D



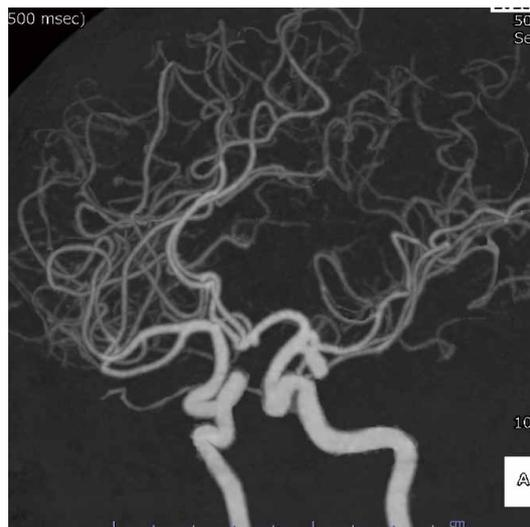

(問題 33)

図 34A



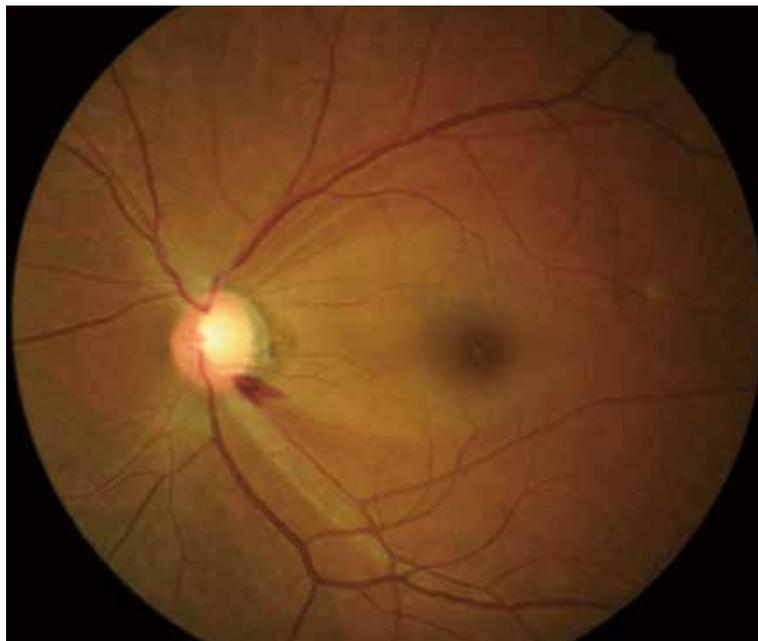

(問題 34)

図 34B



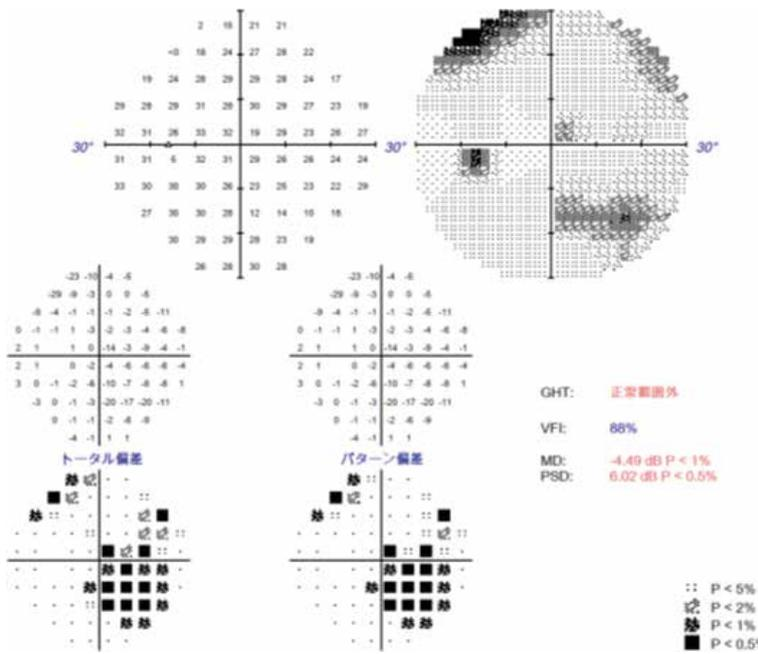

(問題 34)

図 35

右眼

左眼

(問題 35)

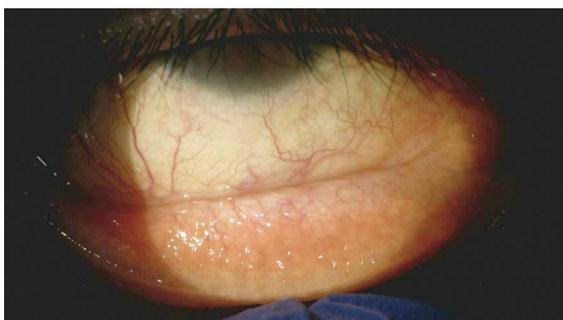

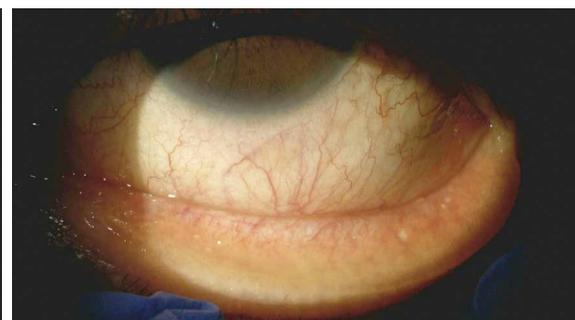

図 36A

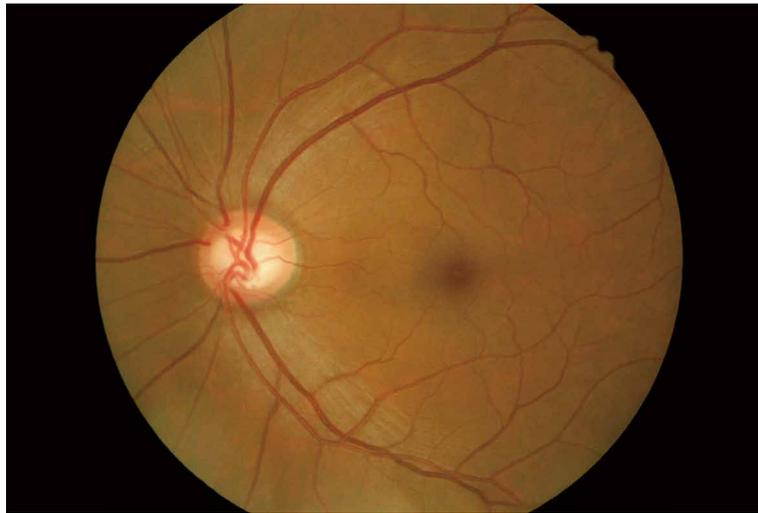

(問題 36)

図 36B ETDRS 9 セクター

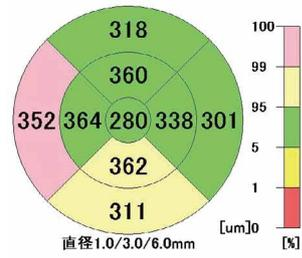

厚みマップ(ILM - RPE/BM)

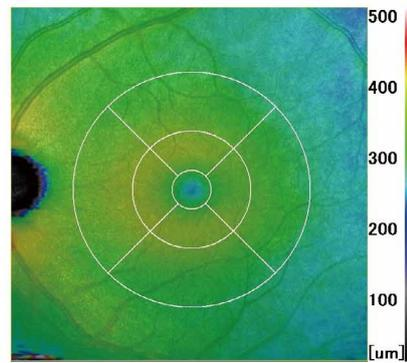

(問題 36)

GChart



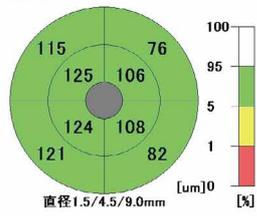

厚みマップ(ILM - IPL/INL)



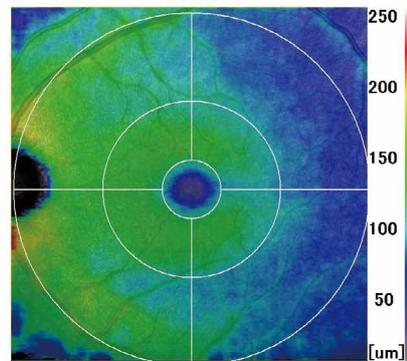

S/I

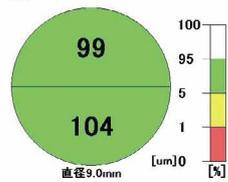

図 36C



(問題 36)

図 37A



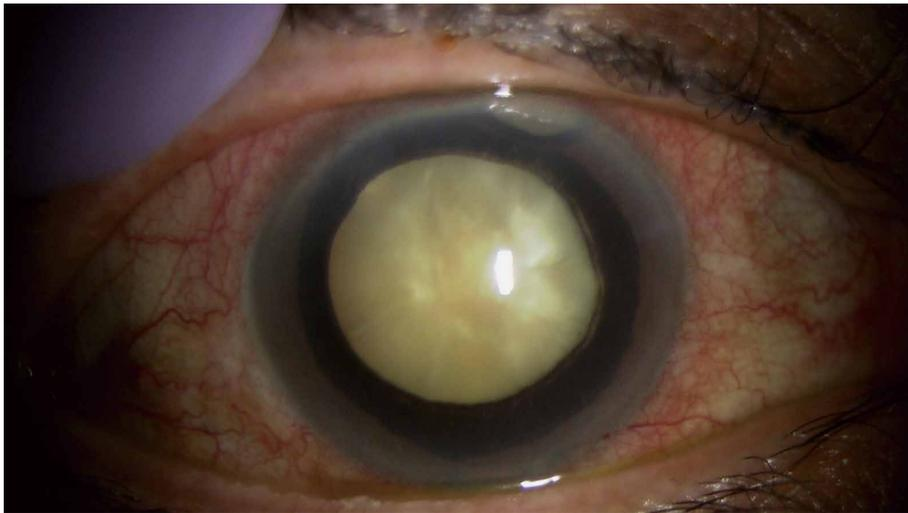

(問題 37)

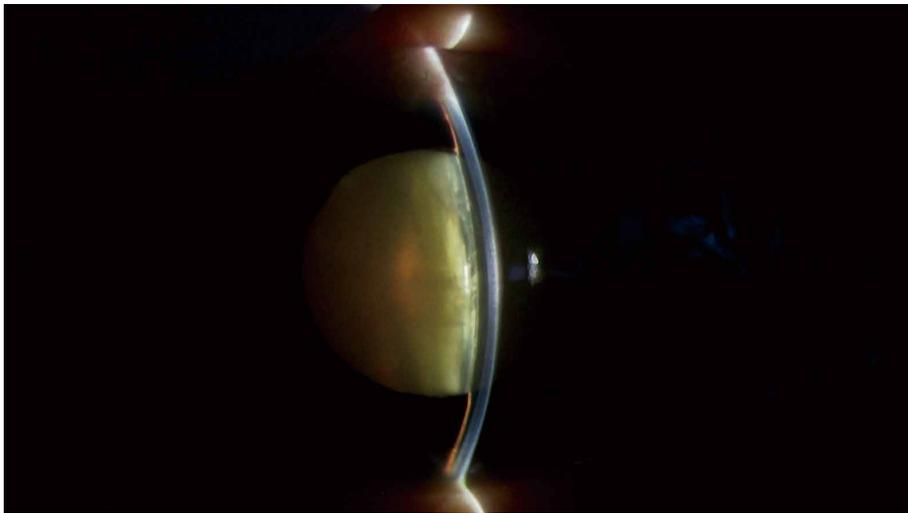

図 37B



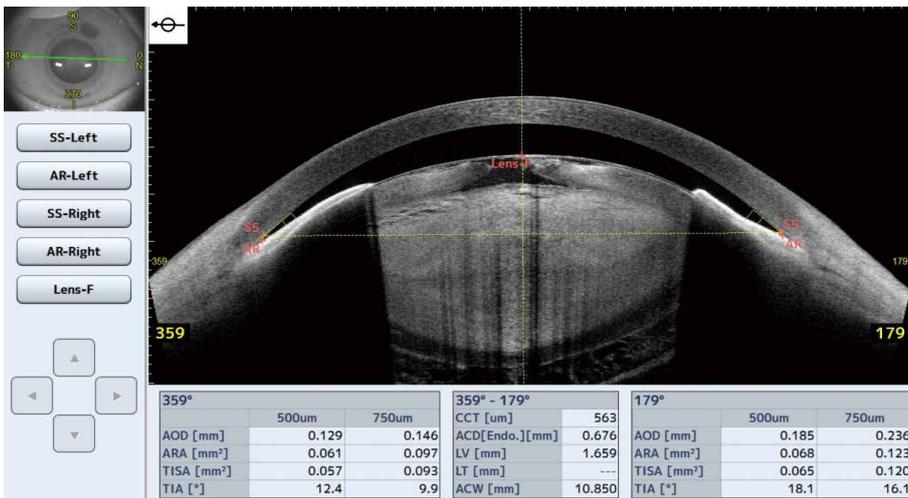

(問題 37)

図 38



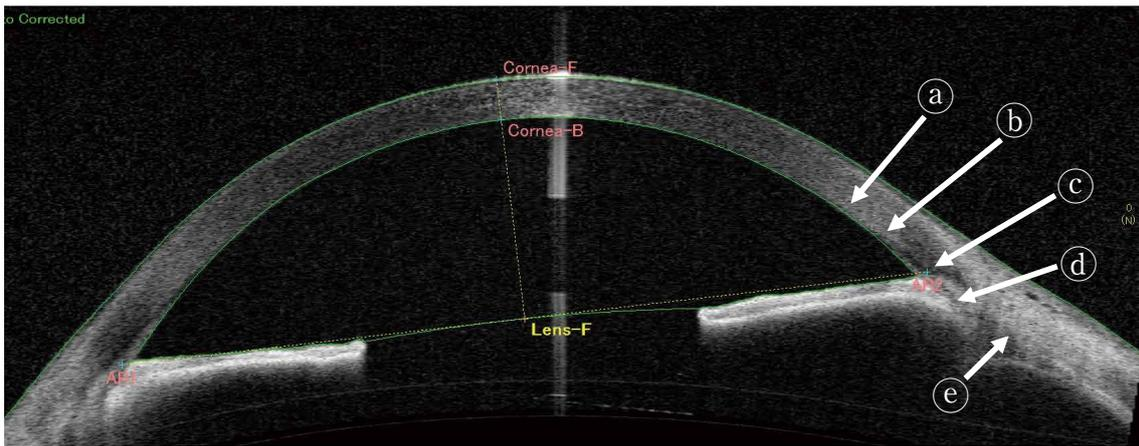

(問題 38)

図 39

a



d



(問題 39)

b



e



c



図 40A



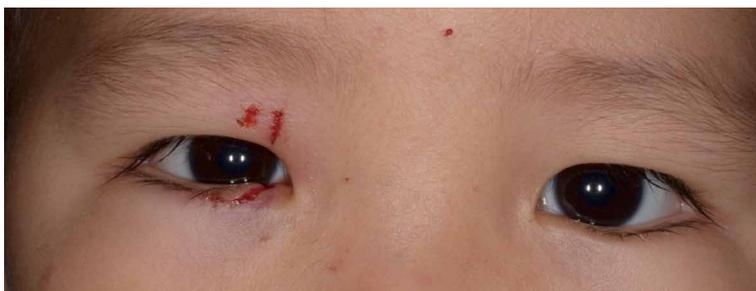

(問題 40)

上

図 40B



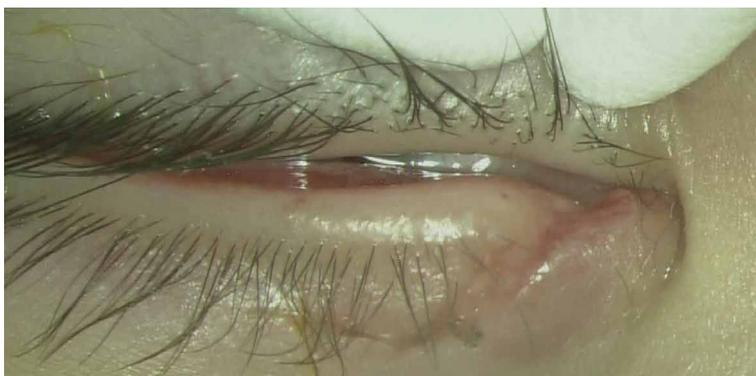

(問題 40)

下

図 41

右眼

左眼

(問題 41)

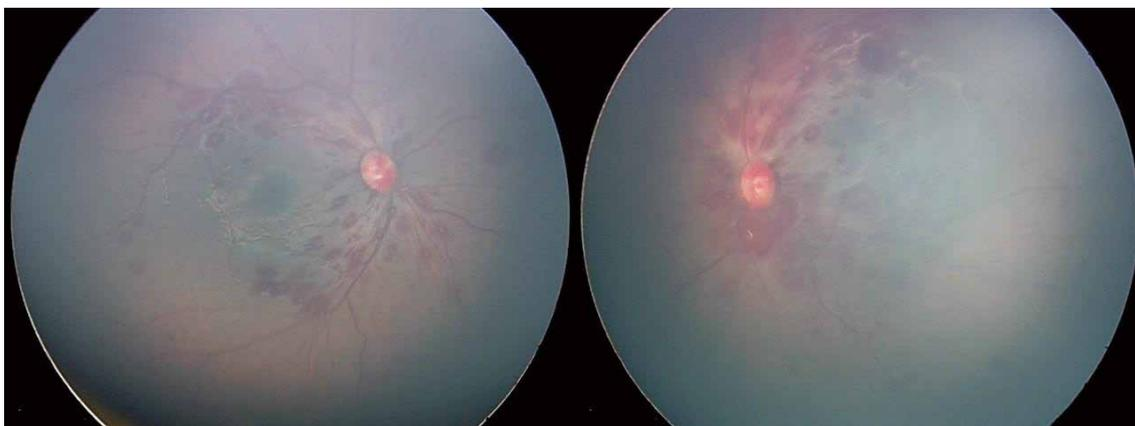

図 42



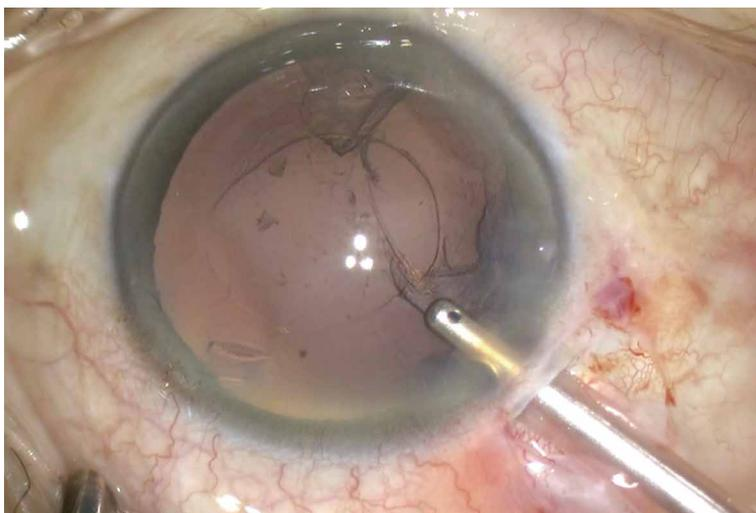

(問題 42)

図 43



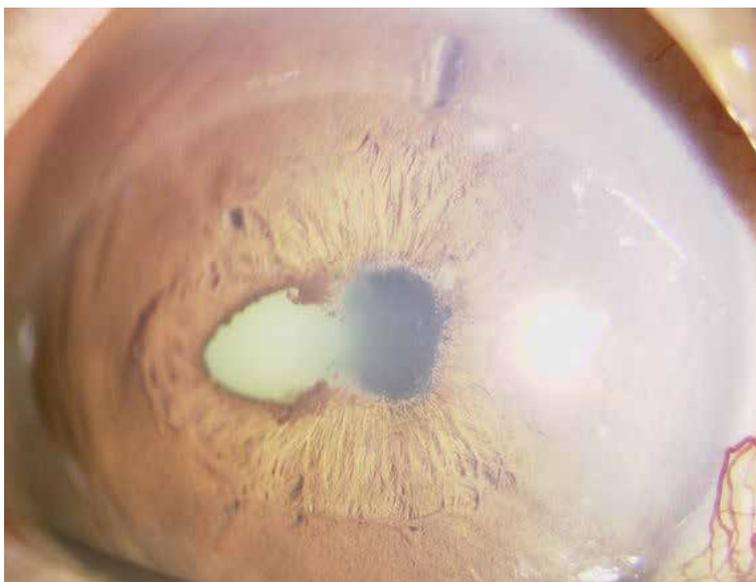

(問題 43)

図 44A



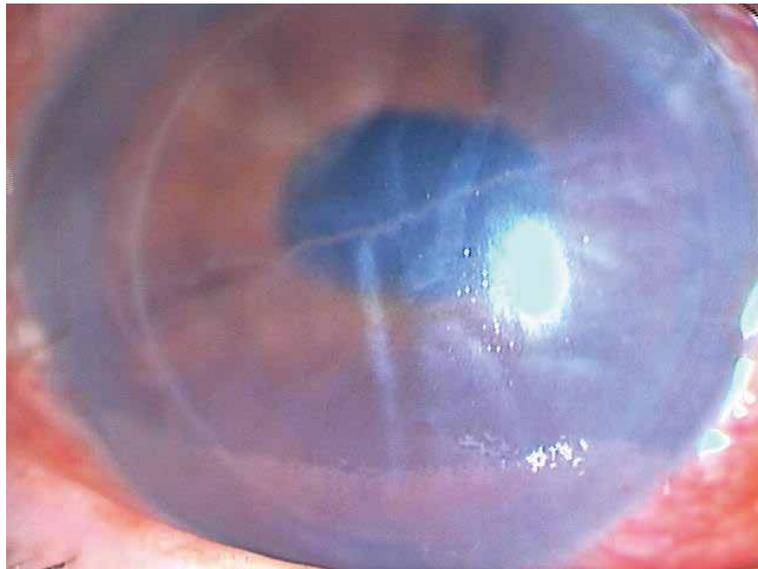

(問題 44)

図 44B



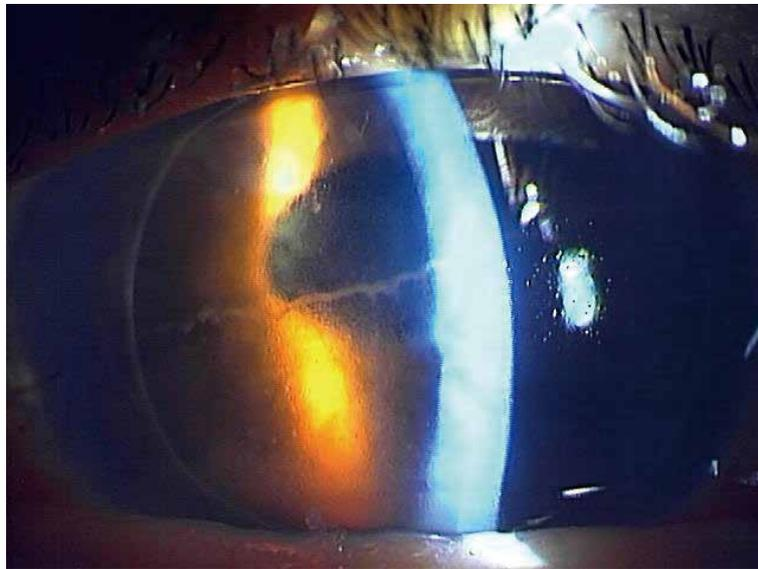

(問題 44)

図 45



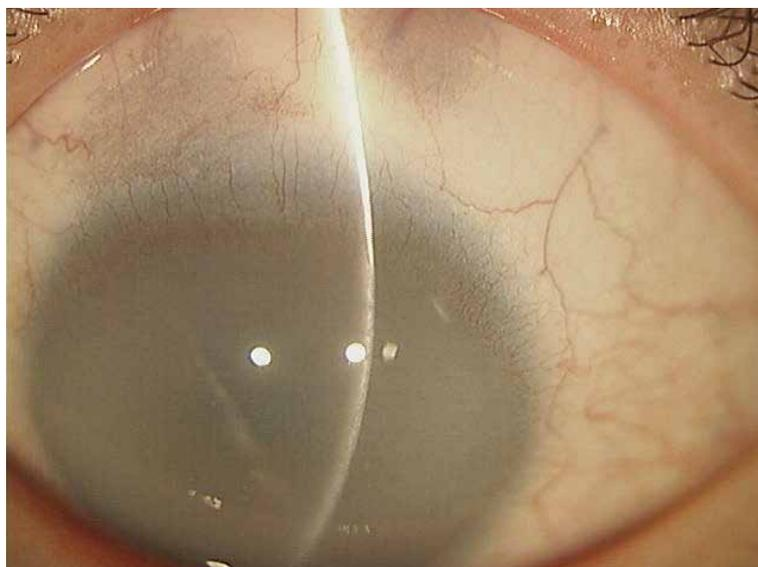

(問題 45)

図 46

外眼角



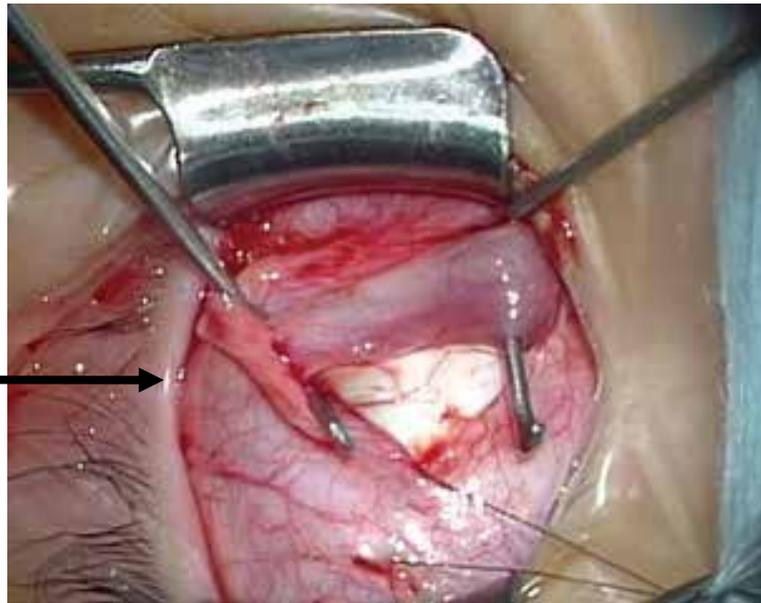

足 (問題 46)

頭

右眼

左眼

図 47



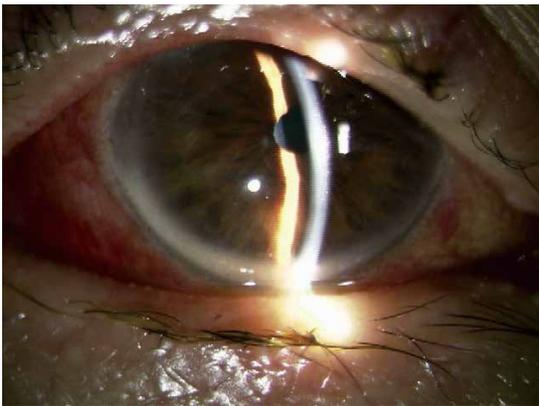

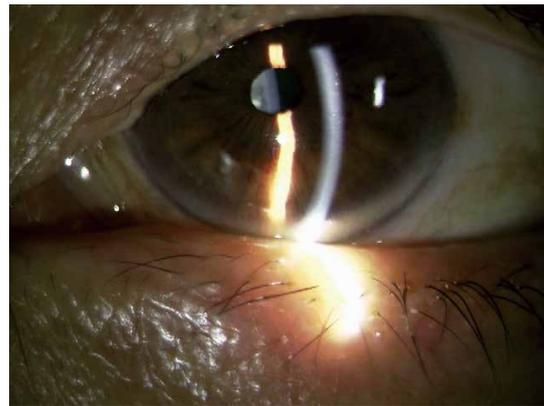

(問題 47)

図 48A



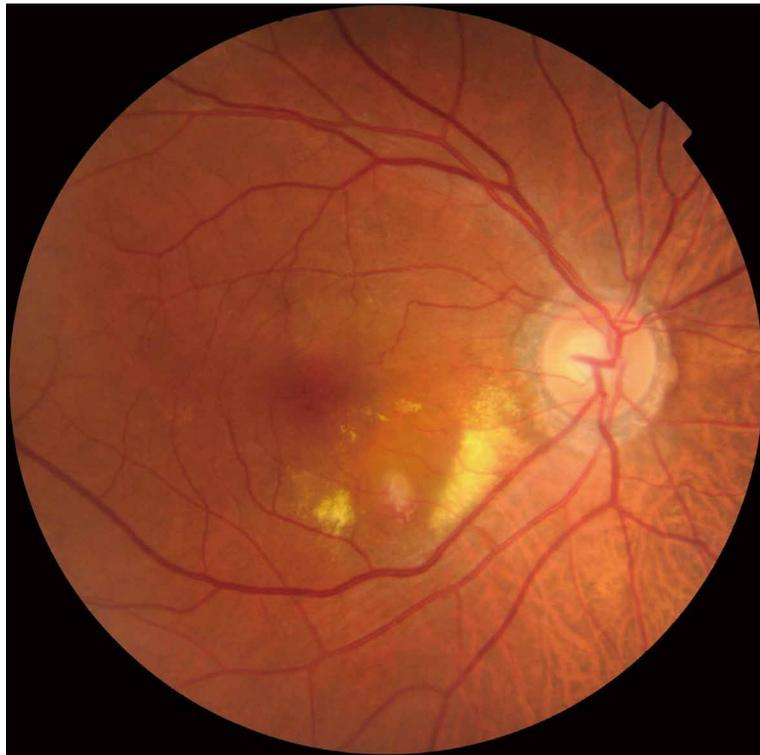

(問題 48)

図 48B



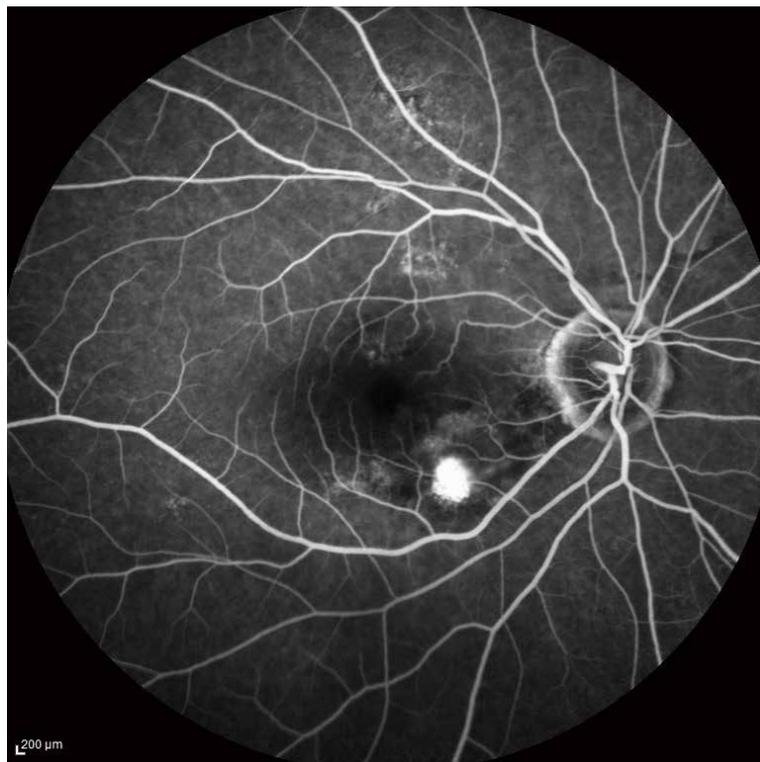

(問題 48)

図 48C



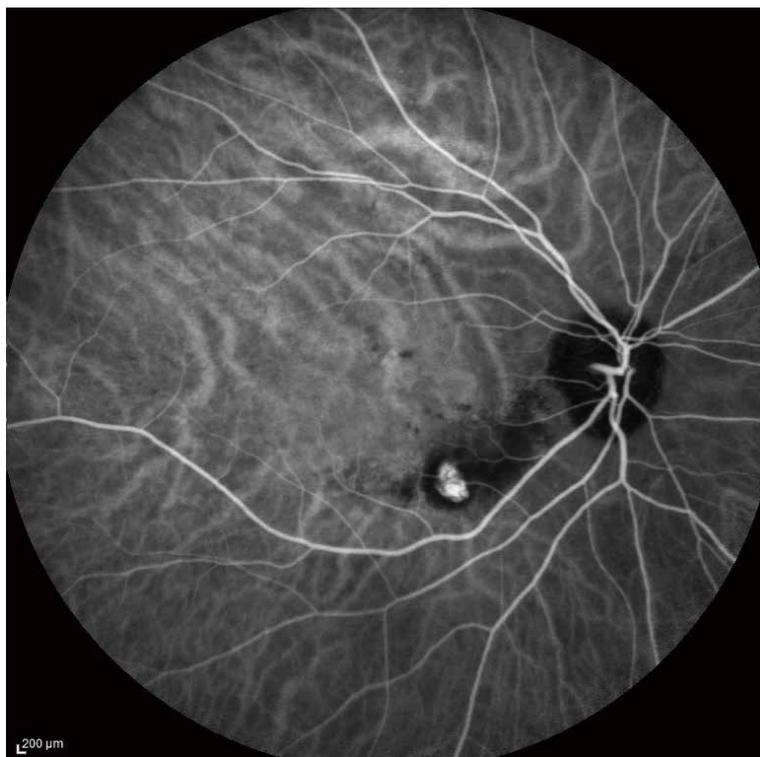

(問題 48)

図 48D



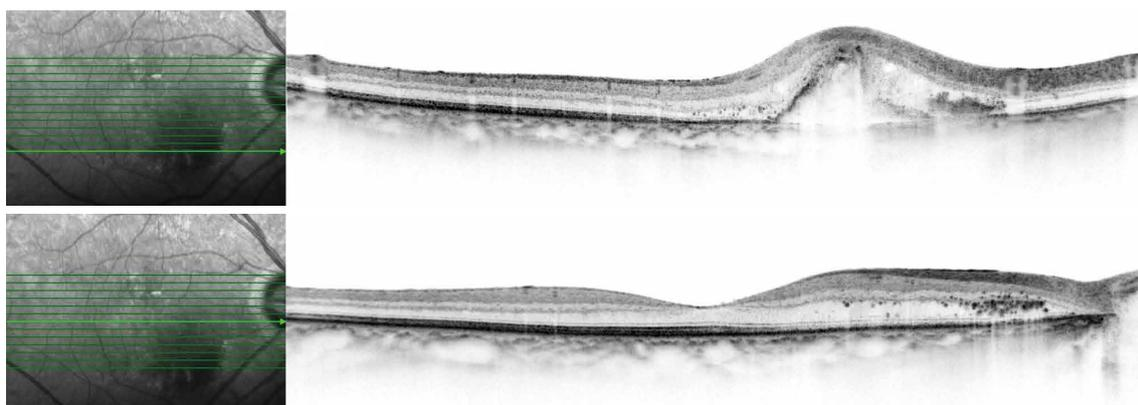

(問題 48)

図 49



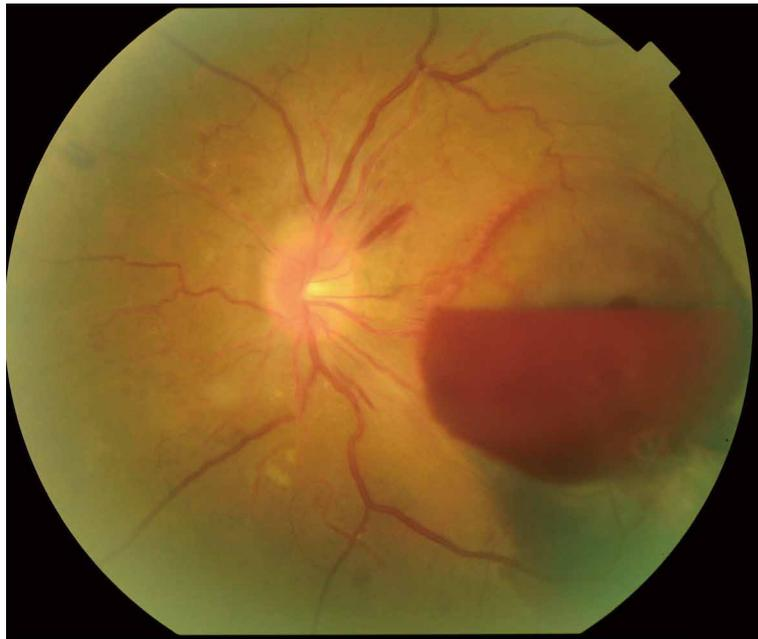

(問題 49)

図 50A

初診時



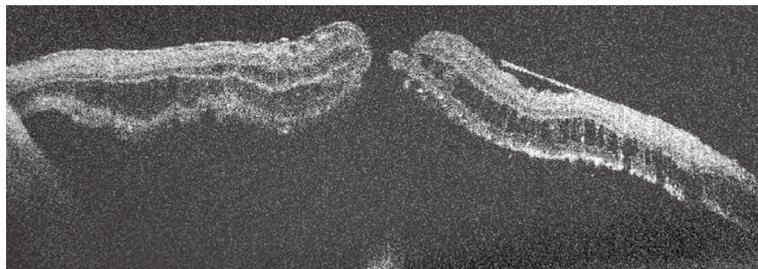

(問題 50)

図 50B

術後 2 週



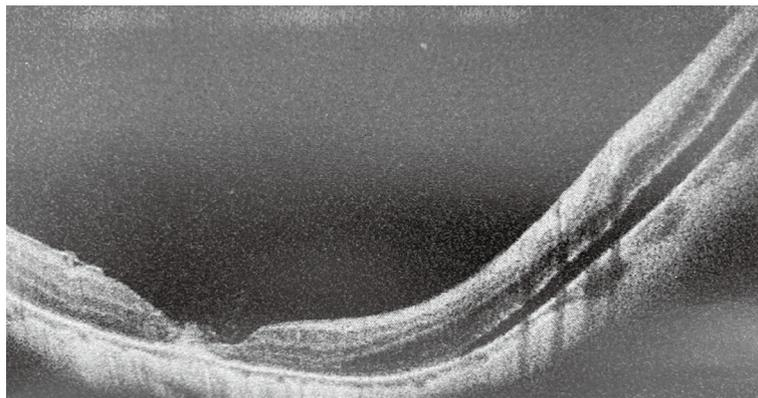

(問題 50)